Endoscopic closure of tracheoesophageal fistula with a novel dumbbell-shaped occluder



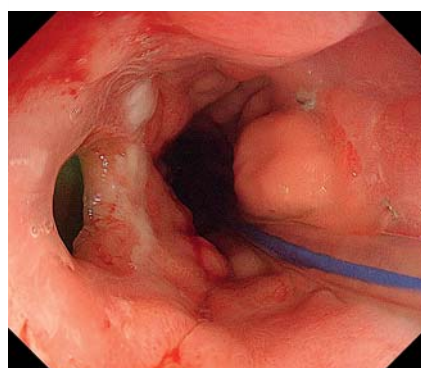

► **Fig. 1** View during gastroscopy showing a fistula between the esophagus and the tracheal wall, with a nasogastric tube seen inside the esophageal lumen.

Tracheoesophageal fistula (TEF) is a challenging condition that is difficult to treat. Several reports have described successful TEF treatment with an Amplatzer occluder (AGA Medical Corporation, Plymouth, Minnesota, USA) [1, 2]. However, Daniel et al. reported the case of a benign gastrobronchial fistula patient who underwent treatment with the Amplatzer device and died of fatal hemoptysis [3]. Inspired by this case, we developed a new dumbbell-shaped occluder device [4]. Compared with the Amplatzer occluder, this device has no protrusions, which reduces the risk of bleeding; even if the patient coughs, it will not increase airway damage.

A 69-year-old man with a chronic TEF was the first patient to be successfully treated with our novel occluder (► **Video 1**). He had been diagnosed 7 years previously with esophageal cancer and underwent surgery. He presented 1 year prior to treatment with cough, aspiration, and weight loss. An endoscopic examination revealed a tracheoesophageal fistula 27 cm from the incisors (► **Fig. 1**), with a diameter of 0.8 cm. After several esophageal stent placements and replacements and anastomotic sutures, there was still evidence of difficulty in healing of the



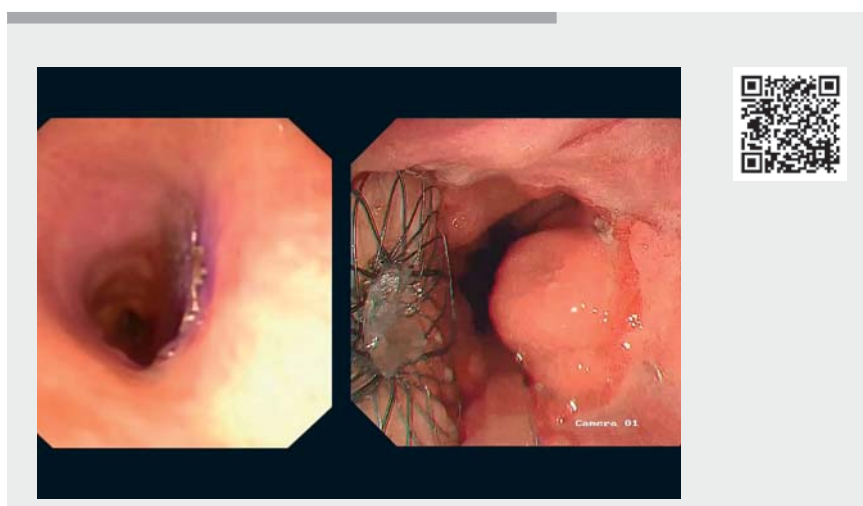

► **Video 1** Treatment of a tracheoesophageal fistula (TEF) by gastroscopy and bronchoscopy, using a newly developed dumbbell-shaped occluder.

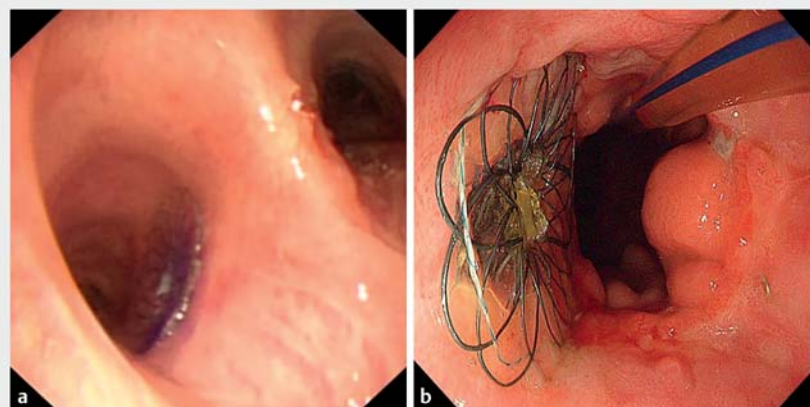

► **Fig. 2** Endoscopic images showing the orifices of the fistula occluded by the occluder device on: **a** bronchoscopic view; **b** gastroscopic view.

fistula. We therefore decided that application of this new instrument was an appropriate treatment strategy. We inserted a 9-Fr catheter through the endoscope, so that the device could be introduced into the airway. After releasing the distal dilation disc under direct vision with a bronchoscope, we gently pulled the device until it was fixed against

the airway wall (► **Fig. 2a**). As the flexible catheter was removed, we observed that the side of the gastroscope slowly pulled the device to release the proximal expansion disc (► **Fig. 2b**).

The patient tolerated a normal diet after 2 days. By the 4-month follow-up, all of his clinical symptoms had been relieved, and his body mass index had increased



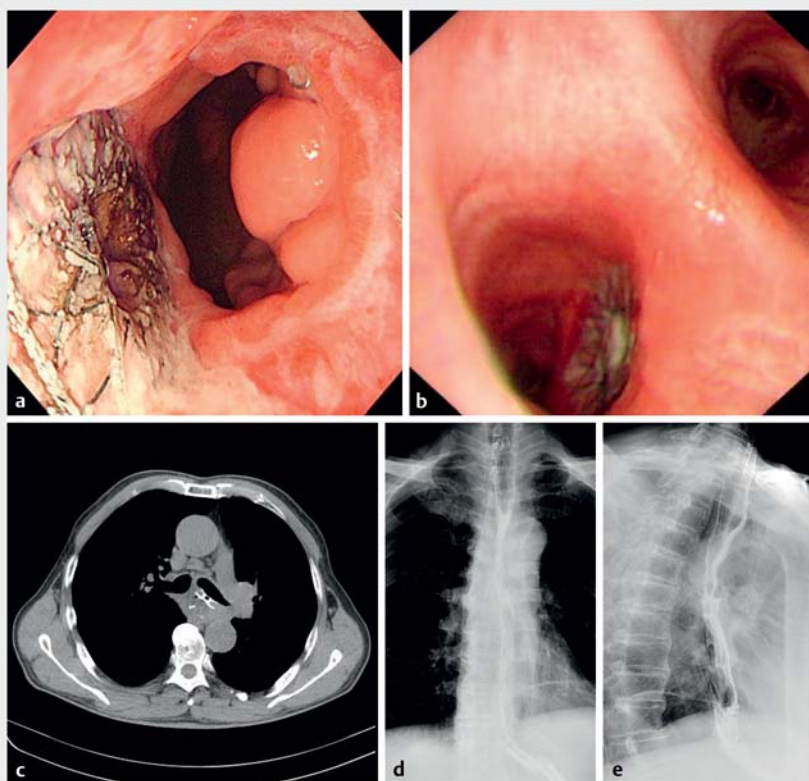

► **Fig. 3** Follow-up at 4 months showing: **a** the appearance of the occluder device on gastroscopy; **b** the bronchoscopic appearance; **c** the occluder placed between the esophageal and tracheal walls on axial computed tomography (CT) scanning; **d, e** no contrast extravasation after blocking contrast examination of the tracheoesophageal fistula.

from 18.5 kg/m² to 23.6 kg/m². Gastroscopy and tracheoscopy evaluations showed that the fistula was completely blocked, and no leakage was found on gastrointestinal radiography and computed tomography (► **Fig. 3**).

The findings of the present case demonstrate that our newly developed dumb-bell-shaped occluder can effectively block a TEF, thereby providing a new method for mechanical TEF closure.

Endoscopy_UCTN_Code_TTT_1AO_2AI

Funding

National Natural Science Foundation of China,
<http://dx.doi.org/10.13039/501100001809>
 81570578

Competing interests

The authors declare that they have no conflict of interest.

The authors

Chang Zhu, Lurong Li, Yun Wang, Weifeng Zhang, Wenjie Li, Xuan Li, Guoxin Zhang
 Department of Gastroenterology, First Affiliated Hospital of Nanjing Medical University, Nanjing, China

Corresponding author

Guoxin Zhang, MD
 Department of Gastroenterology, First Affiliated Hospital of Nanjing Medical University, 300 Guangzhou Road, District of Gulou, Nanjing 210029, P. R. China
guoxinz@njmu.edu.cn

References

- [1] Repici A, Presbitero P, Carlino A et al. First human case of esophagus-tracheal fistula closure by using a cardiac septal occluder (with video). *Gastrointest Endosc* 2010; 71: 867–879
- [2] Guturu P, Bilal M, Rangasetty U et al. Endoscopic closure of esophagopleural fistula with Amplatzer atrial septal defect closure device. *Am J Gastroenterol* 2019; 114: 198
- [3] Buitrago DH, Pinto D, Berkowitz SJ et al. Fatal hemoptysis after closure of gastro-bronchial fistula using an Amplatzer vascular device. *Ann Thorac Surg* 2018; 105: e71–e73
- [4] Sang H, Peng L, Zhang G. Tracheoesophageal fistula closed by a new gastrointestinal occluder device. *Endoscopy* 2020. doi:10.1055/a-1234-6702

Bibliography

Endoscopy 2022; 54: E334–E335
DOI 10.1055/a-1524-0761
ISSN 0013-726X
published online 19.7.2021
 © 2021. Thieme. All rights reserved.
 Georg Thieme Verlag KG, Rüdigerstraße 14,
 70469 Stuttgart, Germany

ENDOSCOPY E-VIDEOS

<https://eref.thieme.de/e-videos>



Endoscopy E-Videos is an open access online section, reporting on interesting cases and new techniques in gastroenterological endoscopy. All papers include a high quality video and all contributions are freely accessible online. Processing charges apply (currently EUR 375), discounts and waivers acc. to HINARI are available.

This section has its own submission website at
<https://mc.manuscriptcentral.com/e-videos>