Histological R0 classification after colorectal endoscopic submucosal dissection: a gold standard with feet of clay

OPEN
ACCESS



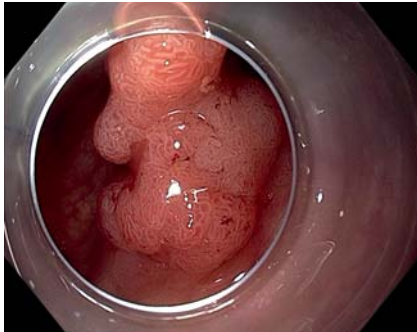

► **Fig. 1** White light view of the granular laterally spreading tumor in the left colon.



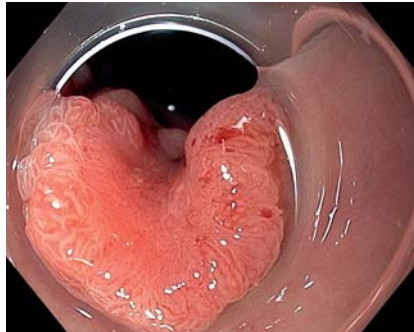

► **Fig. 2** White light view of the 10-mm demarcated area highly suspicious for deep invasive degeneration.



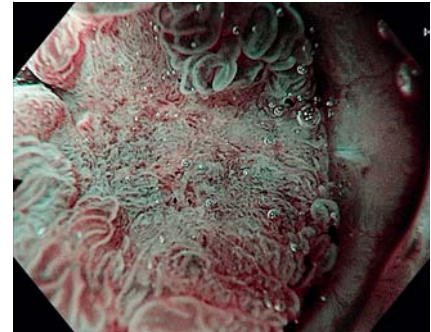

► **Fig. 3** Corresponding narrow-band imaging view of the demarcated area.



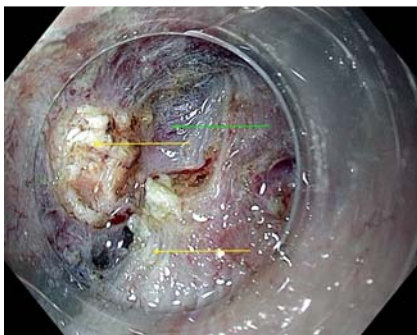

► **Fig. 4** White light view during endoscopic submucosal dissection showing contact with the lesion invading the entire submucosa (green arrow) and part of the muscle (yellow arrows).



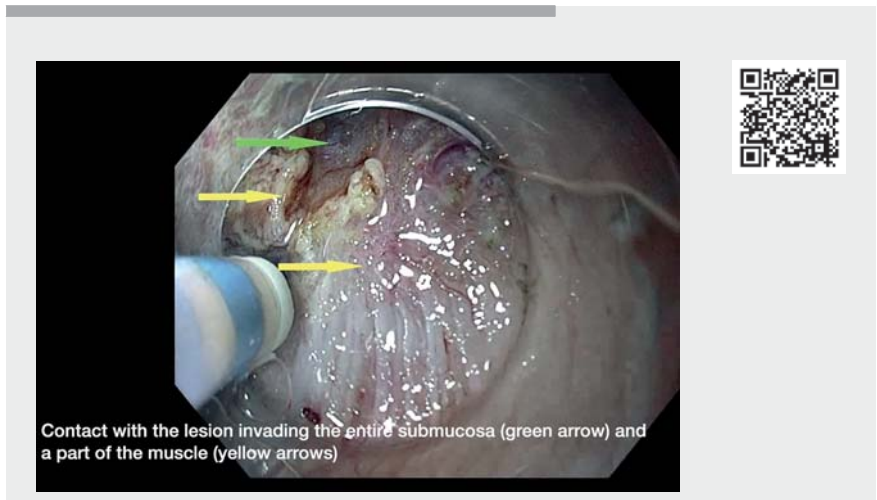

► **Video 1** Characterization and endoscopic submucosal dissection of a granular laterally spreading tumor.

The residual tumor (R) classification is the gold standard for the evaluation of residual tumors after treatment [1]. As an important predictor of prognosis, it is of considerable clinical significance. It takes into account the clinical and pathological examination of the tumor. In the field of colorectal lesion resection, a resection is considered R0 when the tumor is removed in a single piece (en bloc) with tumor-free lateral and vertical margins. For resection of a superficial lesion to be considered curative, an R0 en bloc resection with histology no more advanced than a well-differentiated adenocarcinoma and submucosal invasion of less than

1 mm without lymphovascular invasion is currently required [2].

We herein report the case of a patient with a 4-cm granular laterally spreading tumor in the left colon (► **Fig. 1**). This lesion includes a 10-mm Kudo Vn Sano 3b demarcated area highly suspicious for deep invasive degeneration (► **Fig. 2**, ► **Fig. 3**). During endoscopic submucosal dissection (ESD), contact was made with the lesion, which invaded the entire submucosa and probably even the initial fibers of the muscle (► **Fig. 4**, ► **Video 1**).

Although the resection was highly suspicious of R1 on clinical examination, pathological examination initially suggested a complete R0 resection. After reanalysis and new cut of slices, the resection was reclassified R1, and final histology of the resection specimen was in favor of a deep tumor deposit.

This case of anatomical-clinical discordance shows that good collaboration between clinicians and pathologists remains essential. Pathological examination is also subject to sampling error: by


making 8-micrometer sections every 2000 micrometers, only 0.4% of the tumor volume is examined. Clinical examination of a lesion should take precedence over pathological examination. In practice, R0 en bloc resection could be a goal for all colorectal lesions. In the future, artificial intelligence may help overcome these limitations of pathological examination and determine more precisely the deepest point of invasion.

Endoscopy_UCTN_Code_CPL_1AJ_2AD

Competing interests

The authors declare that they have no conflict of interest.

The authors

Pierre Lafeuille , **Clara Yzet**, **Nicolas Benech**, **Florian Rostain**, **Thierry Ponchon**, **Jérôme Rivory**, **Mathieu Pioche**

Department of Endoscopy and Hepatogastroenterology, Edouard Herriot Hospital, Lyon, France

Corresponding author

Pierre Lafeuille, MD

Endoscopy Unit – Digestive Disease Department, Pavillon L – Edouard Herriot Hospital, 69437 Lyon Cedex, France
pierre.lafeuille@chu-lyon.fr

References

- [1] Hermanek P, Wittekind C. The pathologist and the residual tumor (R) classification. *Pathol Res Pract* 1994; 190: 115–123. doi:10.1016/S0344-0338(11)80700-4
- [2] Pimentel-Nunes P, Dinis-Ribeiro M, Ponchon T et al. Endoscopic submucosal dissection: European Society of Gastrointestinal Endoscopy (ESGE) Guideline. *Endoscopy* 2015; 47: 829–854. doi:10.1055/s-0034-1392882

Bibliography

Endoscopy 2022; 54: E798–E799

DOI 10.1055/a-1816-7853

ISSN 0013-726X

published online 27.4.2022

© 2022. The Author(s).

This is an open access article published by Thieme under the terms of the Creative Commons Attribution-NonDerivative-NonCommercial License, permitting copying and reproduction so long as the original work is given appropriate credit. Contents may not be used for commercial purposes, or adapted, remixed, transformed or built upon. (<https://creativecommons.org/licenses/by-nc-nd/4.0/>)

Georg Thieme Verlag KG, Rüdigerstraße 14, 70469 Stuttgart, Germany



ENDOSCOPY E-VIDEOS

<https://eref.thieme.de/e-videos>



Endoscopy E-Videos is an open access online section, reporting on interesting cases and new techniques in gastroenterological endoscopy. All papers include a high quality video and all contributions are freely accessible online. Processing charges apply (currently EUR 375), discounts and waivers acc. to HINARI are available.

This section has its own submission website at

<https://mc.manuscriptcentral.com/e-videos>