Successful detection of choledochojejunal and pancreaticojejunal anastomotic strictures using a novel form of texture and color enhancement imaging

OPEN
ACCESS



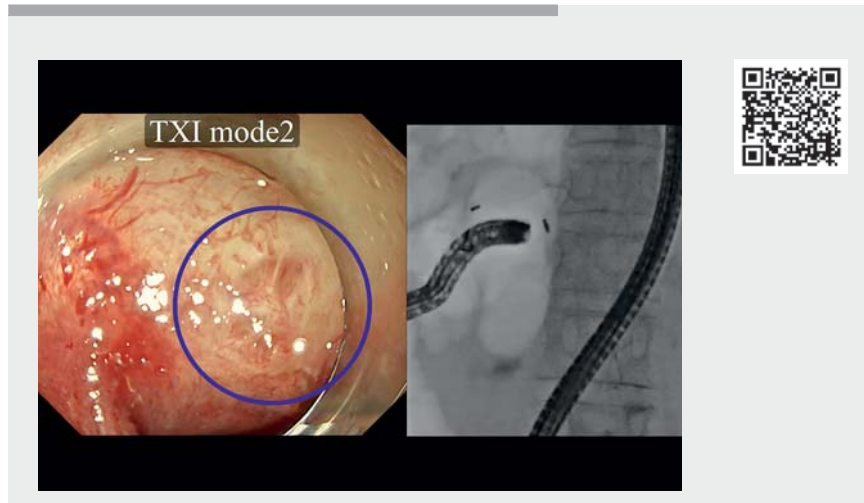

▶ **Video 1** Texture and color enhancement imaging (TXI) is used to assist in detecting the sites of choledochojejunal and pancreaticojejunal anastomotic strictures, with the algorithm improving visualization of the endoscopic features by amplifying the visibility of subtle structural changes.



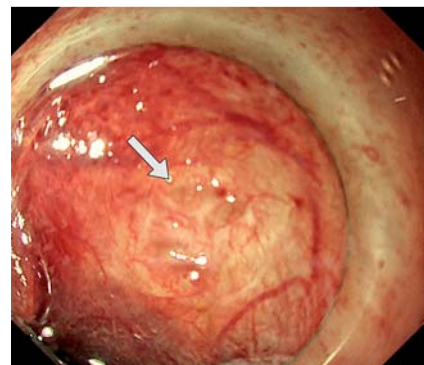

▶ **Fig. 2** Balloon enteroscopy image with texture and color enhancement imaging (TXI) of the choledochojejunal anastomotic stricture (arrow).



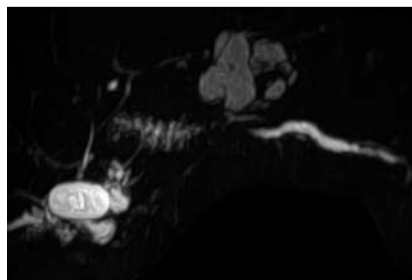

▶ **Fig. 3** Magnetic resonance cholangiopancreatography image of pancreaticojejunal anastomotic stricture in a patient who had undergone pancreaticoduodenectomy.

Although the effectiveness of image-enhanced endoscopy (IEE) has been widely reported in the management of gastrointestinal tract lesions [1], its effectiveness in the pancreaticobiliary region is not yet established. Recently, a novel IEE tool called texture and color enhancement imaging (TXI; Olympus, Tokyo,

Japan) has been launched; TXI has two modes: mode 1, which enhances brightness, texture, and color contrast; and mode 2, which enhances brightness and texture [2]. Herein, we report two cases in which we successfully detected the sites of choledochojejunal and pancreaticojejunal anastomotic strictures using TXI (▶ **Video 1**).



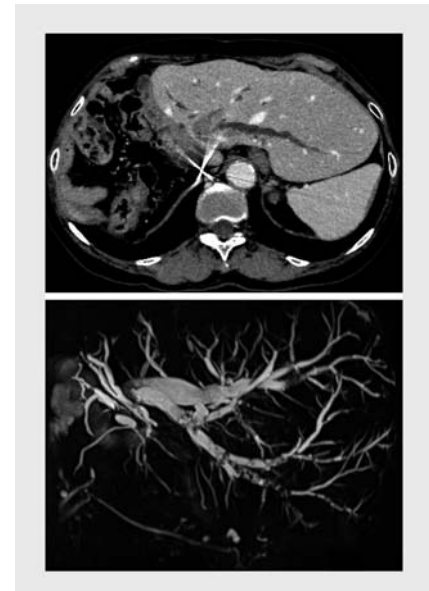

▶ **Fig. 1** Computed tomography and magnetic resonance cholangiopancreatography images of a choledochojejunal anastomotic stricture in a patient who had undergone liver transplantation.

A 76-year-old woman underwent endoscopic retrograde cholangiopancreatography using balloon-assisted enteroscopy (BE-ERCP) for cholangitis with intrahepatic stones due to a choledochojejunal anastomotic stricture after living-donor liver transplantation with Roux-en-Y reconstruction (▶ **Fig. 1**). We successfully reached the end of the Roux limb; however, we could not detect the anastomosis under white-light imaging (WLI) because of the obstruction at the anastomotic site. While observing the afferent limb under TXI, we noticed a subtle whitish scar, suggestive of the choledochojejunal anastomotic stricture (▶ **Fig. 2**). Biliary intervention was attempted at this site, and the intrahepatic bile duct stones were completely removed after balloon dilation of the choledochojejunal anastomotic stricture.



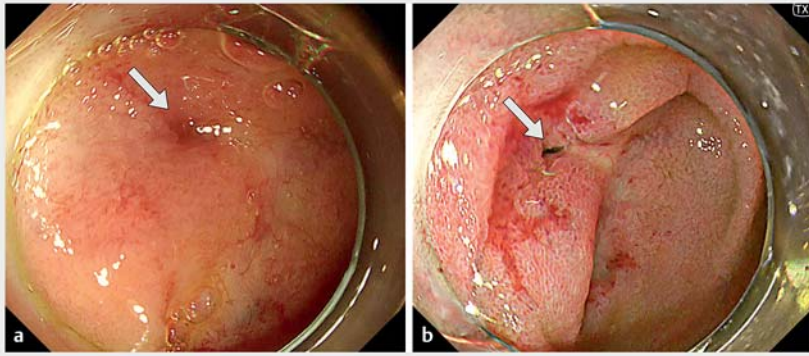

► **Fig. 4** Balloon enteroscopy image of the pancreaticojejunal anastomotic stricture on: **a** white-light imaging; **b** texture and color enhancement imaging (TXI).

A 61-year-old man underwent BE-ERCP for pancreatitis due to a pancreaticojejunal anastomotic stricture after pancreaticoduodenectomy (► **Fig. 3**). We reached the end of the Roux-en-Y limb and detected a reddish scar under WLI (► **Fig. 4**); however, a distinct hole was observed in the scarred tissue under TXI that we reliably identified as the pancreaticojejunal anastomotic stricture. After performing balloon dilation of the pancreaticojejunal anastomotic stricture, we were finally able to successfully place a 7-Fr plastic stent into the pancreatic duct. Choledochojejunal and pancreaticojejunal anastomotic strictures are delayed complications following hepaticopancreatobiliary surgery. Although BE-ERCP has been widely performed to treat such strictures [3], detecting the anastomotic site is sometimes challenging [4, 5]. TXI is a useful IEE method to detect choledochojejunal and pancreaticojejunal anastomotic strictures.

Endoscopy_UCTN_Code_CCL_1AZ_2AZ

Competing interests

A. Katanuma has received lecture fees from Olympus Co., Tokyo, Japan. T. Ishii, K. Iwano, T. Kin, R. Nakamura, K. Takahashi, and H. Toyonaga declare that they have no conflicts of interest.

The authors

Haruka Toyonaga , **Toshifumi Kin**, **Risa Nakamura**, **Tatsuya Ishii** , **Kosuke Iwano**, **Kuniyuki Takahashi**, **Akio Katanuma**

Center for Gastroenterology, Teine Keijinkai Hospital, Hokkaido, Japan

Corresponding author

Haruka Toyonaga, MD

Center for Gastroenterology, Teine-keijinkai Hospital, 1-40-1-12 Maeda, Teine-ku, Sapporo 006-8555, Japan
toyonaga.pc@gmail.com

References

- [1] Abe S, Makiguchi ME, Nonaka S et al. Emerging texture and color enhancement imaging in early gastric cancer. *Dig Endosc* 2022; 34: 714–720
- [2] Sato T. TXI: Texture and color enhancement imaging for endoscopic image enhancement. *J Healthc Eng* 2021; 2021: 5518948
- [3] Sano I, Katanuma A, Kuwatani M et al. Long-term outcomes after therapeutic endoscopic retrograde cholangiopancreatography using balloon-assisted enteroscopy for anastomotic stenosis of choledochojejunostomy/pancreaticojejunostomy. *J Gastroenterol Hepatol* 2019; 34: 612–619

- [4] Shah RJ, Smolkin M, Yen R et al. A multicenter, U.S. experience of single-balloon, double-balloon, and rotational overtube-assisted enteroscopy ERCP in patients with surgically altered pancreaticobiliary anatomy (with video). *Gastrointest Endosc* 2013; 77: 593–600
- [5] Kin T, Takahashi K, Katanuma A. Successful balloon enteroscopy-guided pancreatic ductal stenting of stricture at pancreaticojejunal anastomosis using chromoendoscopy with indigo carmine. *Dig Endosc* 2020; 32: e1–e2

Bibliography

Endoscopy 2022; 54: E1062–E1063

DOI 10.1055/a-1899-8569

ISSN 0013-726X

published online 25.8.2022

© 2022. The Author(s).

This is an open access article published by Thieme under the terms of the Creative Commons Attribution-NonDerivative-NonCommercial License, permitting copying and reproduction so long as the original work is given appropriate credit. Contents may not be used for commercial purposes, or adapted, remixed, transformed or built upon. (<https://creativecommons.org/licenses/by-nc-nd/4.0/>)

Georg Thieme Verlag KG, Rüdigerstraße 14, 70469 Stuttgart, Germany



ENDOSCOPY E-VIDEOS

<https://eref.thieme.de/e-videos>



Endoscopy E-Videos is an open access online section, reporting on interesting cases and new techniques in gastroenterological endoscopy. All papers include a high quality video and all contributions are freely accessible online. Processing charges apply (currently EUR 375), discounts and waivers acc. to HINARI are available.

This section has its own submission website at <https://mc.manuscriptcentral.com/e-videos>