Convergence of endobariatrics and endohepatology for evaluation and treatment of obesity and nonalcoholic fatty liver disease

OPEN
ACCESS



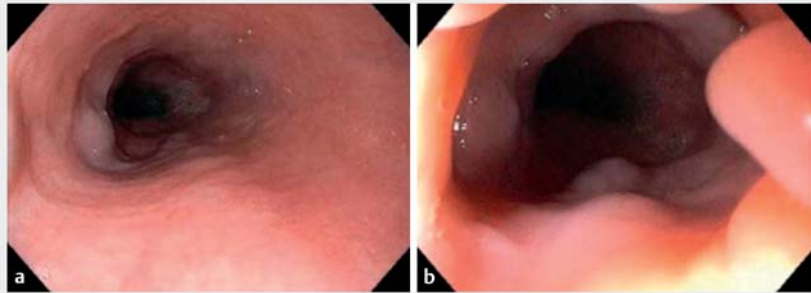

► **Fig. 1** Upper endoscopy. **a, b** Lesions resembling several small-sized varices were seen in the distal esophagus.

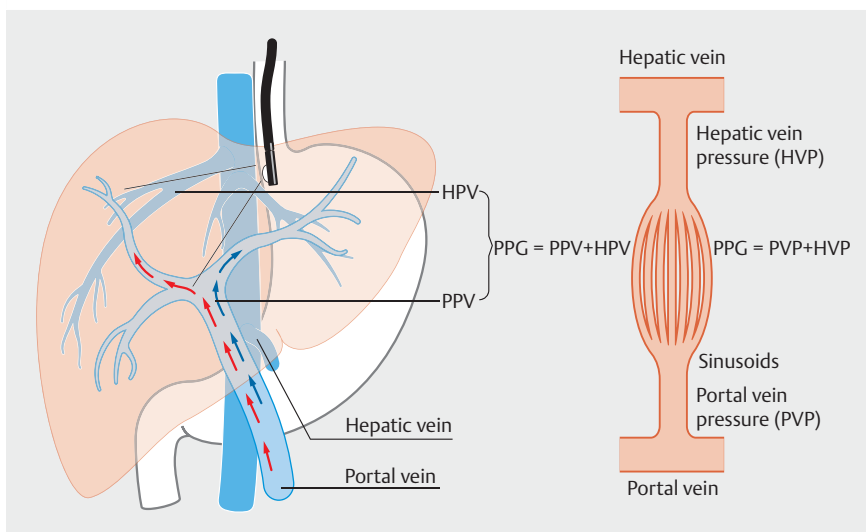

► **Fig. 2** Endoscopic ultrasound-guided portal pressure gradient (PPG) measurement. The PPG represents the difference between direct portal vein pressure and hepatic vein pressure. HVP, hepatic vein pressure; PVP, portal vein pressure.

Endohepatology is an emerging field that utilizes diagnostic and therapeutic endoscopic ultrasound (EUS) to manage liver disease. In recent years, endoscopic sleeve gastroplasty (ESG) has emerged as a safe and effective approach to treating obesity and nonalcoholic fatty liver disease (NAFLD) [1]. We present a combined approach of endobariatrics and endohepatology with the concept of a “one-stop shop” to evaluate portal hypertension,

obesity, and associated NAFLD treatment.

A 53-year-old woman with a body mass index of 47.4 kg/m² and NAFLD was referred for evaluation for ESG. The patient was previously denied bariatric surgery after screening endoscopy revealed features of esophageal varicosities (► **Fig. 1**). A decision was made to perform an assessment of portal hypertension and obtain a liver biopsy prior to ESG.



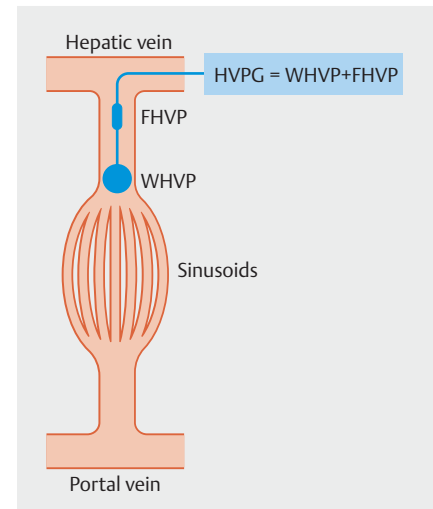

► **Fig. 3** Transjugular hepatic venous pressure gradient (HVPG) measurement. The HVPG is the difference between the wedged and the free hepatic venous pressures. HVPG represents the gradient between pressures in the portal vein and the intra-abdominal portion of the inferior vena cava. FHVP, free hepatic venous pressure; WHVP, wedged hepatic venous pressure.

EUS-guided portal pressure measurement directly measures the portal pressure gradient (► **Fig. 2**, ► **Fig. 3**, ► **Video 1**) [2]. A transgastric, transhepatic puncture with a 25-gauge fine-needle aspiration needle equipped with a compound manometer (Cook Medical, Bloomington, Indiana, USA) was performed into the middle hepatic vein, and a portal vein was identified in order to measure the portal vein pressure. ► **Table 1** presents the portal pressure measurements. A liver sample from the left lobe was obtained via a transgastric puncture using a 19-gauge fine-needle biopsy needle, and pathology demonstrated moderate macro- and microsteatosis without significant fibrosis (► **Video 1**).



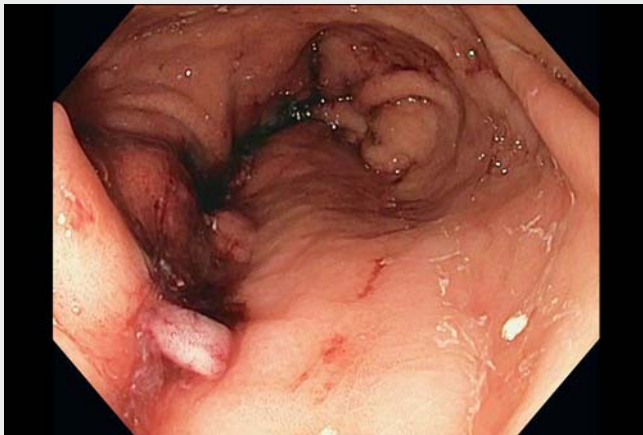

▶ **Video 1** Endoscopic ultrasound-guided portal pressure measurement and liver biopsy to evaluate nonalcoholic fatty liver disease, and endoscopic sleeve gastropasty to treat class III obesity.

Our case demonstrates the successful convergence of endohepatology and endobariatric techniques for evaluating portal hypertension with the measurement of portal pressure, diagnosis of NAFLD with EUS-guided liver biopsy, and treatment of obesity with ESG. These procedures work in parallel, allowing for a comprehensive, one-stop approach to diagnosing and managing NAFLD and obesity.

Endoscopy_UCTN_Code_TTT_1AU_2AF




Competing interests

S. Singh S is a consultant for Apollo Endosurgery. A. Krishnan, M. Shah-Khan, Y. Hadi, and S. Thakkar declare that they have no conflict of interest.

▶ **Table 1** Endoscopic ultrasound-guided portal pressure gradient measurements.

	Venous pressure measurements, mmHg			
	1	2	3	Mean
Hepatic vein	10	12	10	10.6
Portal vein	14	14	14	14
Portal pressure gradient				3.4

The authors

Arunkumar Krishnan  **Sardar Momin Shah-Khan**  **Yousaf Hadi**, **Shyam Thakkar**, **Shailendra Singh** 

Section of Gastroenterology and Hepatology, West Virginia University School of Medicine, Morgantown, West Virginia, United States

Corresponding author

Shailendra Singh, MD

Department of Medicine, Section of Gastroenterology and Hepatology, PO Box 9161, 5th Floor HSC, Room 5500, Morgantown, WV 26506, United States
Shail121@gmail.com



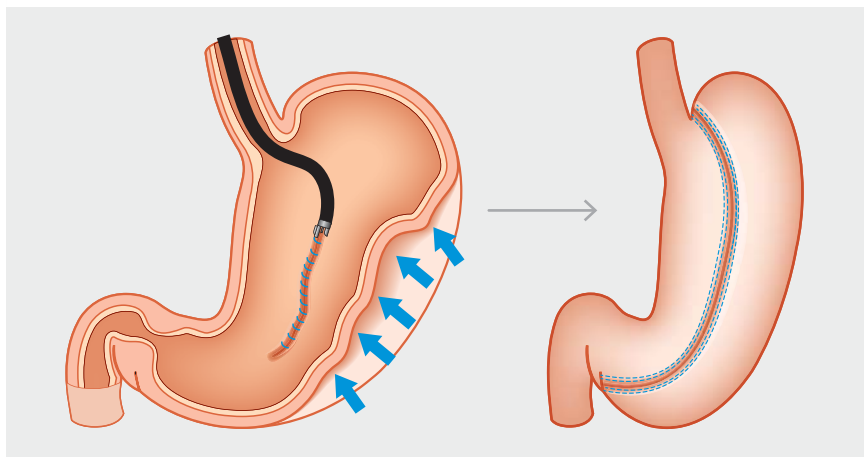

▶ **Fig. 4** An illustration of the creation of the endoscopic sleeve gastropasty.

Argon plasma coagulation was used to mark and induce de-epithelialization to promote tissue apposition [3]. A 'U' pattern was adopted using an endoscopic suturing device (OverStitch; Apollo Endosurgery, Inc., Austin, Texas, USA), starting at the incisura-anterior surface, fol-

lowed by the greater curvature and then the posterior wall (▶ **Fig. 4**, ▶ **Video 1**). At 1-year follow-up, the total weight loss percentage was 27%, and FibroScan (Echosens, Paris, France) showed no steatosis or fibrosis.

References

- [1] Hajifathalian K, Mehta A, Ang B et al. Improvement in insulin resistance and estimated hepatic steatosis and fibrosis after endoscopic sleeve gastropasty. *Gastrointest Endosc* 2021; 93: 1110–1118
- [2] Samarasena J, Chang KJ. Endo-hepatology: a new paradigm. *Endosc Ultrasound* 2018; 7: 219–222
- [3] Krishnan A, Shah-Khan SM, Hadi Y et al. Use of a novel endoscopic tack and suture system for the management of pancreaticocolonic fistula. *VideoGIE* 2022; 7: 455–457

Bibliography

Endoscopy 2023; 55: E841–E843

DOI 10.1055/a-2094-9794

ISSN 0013-726X

© 2023. The Author(s).

This is an open access article published by Thieme under the terms of the Creative Commons Attribution License, permitting unrestricted use, distribution, and reproduction so long as the original work is properly cited.

(<https://creativecommons.org/licenses/by/4.0/>)

Georg Thieme Verlag KG, Rüdigerstraße 14,
70469 Stuttgart, Germany



ENDOSCOPY E-VIDEOS

<https://eref.thieme.de/e-videos>



E-Videos is an open access online section of the journal *Endoscopy*, reporting on interesting cases and new techniques in gastroenterological endoscopy. All papers include a high-quality video and are published with a Creative Commons CC-BY license. *Endoscopy E-Videos* qualify for HINARI discounts and waivers and eligibility is automatically checked during the submission process. We grant 100% waivers to articles whose corresponding authors are based in Group A countries and 50% waivers to those who are based in Group B countries as classified by Research4Life (see: <https://www.research4life.org/access/eligibility/>).

This section has its own submission website at <https://mc.manuscriptcentral.com/e-videos>