Accepted Manuscript

Submission Date: 2024-08-08
Accepted Date: 2024-08-20
Accepted Manuscript online: 2024-09-11

American Journal of Perinatology Reports

Early Challenges: A Case Report of a Premature Baby with Down Syndrome and Uterine Rupture

Bilel Jerbi, Hajer Chourou, Rim Ben Aziza, Wafa B Ammar, Samia Kacem, Radhouane Achour.

Affiliations below.

DOI: 10.1055/a-2413-2722

Please cite this article as: Jerbi B, Chourou H, Ben Aziza R et al. Early Challenges: A Case Report of a Premature Baby with Down Syndrome and Uterine Rupture. American Journal of Perinatology Reports 2024. doi: 10.1055/a-2413-2722

Conflict of Interest: The authors declare that they have no conflict of interest.

Abstract:

Uterine rupture represents one of the most severe obstetric affections. It is defined as a complete or a partial tearing of the uterine wall. Women with a prior cesarian section are reported to have a higher risk of having this situation. Moreover, maternal death and most of all middle and long terms adverse consequences remain a great preoccupation. On another scale, neonatal death and ulterior deterioration remain very high, especially in low-income countries.

A 24-year-old woman with a history of previous cesarean section presented at 35 weeks of gestation with pelvic pain without bleeding. Emergency cesarean section revealed a complete uterine rupture at the scar site from the previous cesarean section. Remarkably, the fetus managed to seal the rupture using the right temporal region, forearm, and right leg, avoiding significant complications. The mother had an uncomplicated postoperative course and was discharged after 48 hours of surveillance. We presented by this case an extraordinary case of a uterine rupture where both mother and child had a good outcome. This rare evolution was reported only one time in literature. For this reason, a history of caesarean delivery might present a huge challenge for obstetricians and neonates.

Corresponding Author:

Dr Hajer Chourou, University of Tunis El Manar, Neonatal Intensive Care Unit, La Rabta Jebbari 1007 Tunis. Tunisia, 1068 Tunis, Tunisia, hajerchourou@gmail.com

Affiliations:

Bilel Jerbi, University of Tunis El Manar, Faculty of Medicine of Tunis, Tunis, Tunisia Hajer Chourou, University of Tunis El Manar, Neonatal Intensive Care Unit, Tunis, Tunisia Hajer Chourou, University of Tunis El Manar, neonatal Intensive Care Unit, Tunis, Tunisia [...]

Radhouane Achour, University of Tunis El Manar, Department of Emergency, Tunis, Tunisia

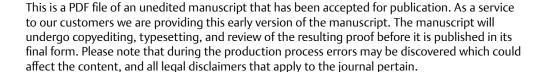



Early Challenges: A Case Report of a Premature Baby with Down Syndrome and Uterine Rupture

Authors: Jerbi Bilel¹,Chourou Hajer², Ben Aziza Rim², Bel Haj Ammar Wafa², Kacem Samia², Radhouane Achour³

- 1: Faculty of Medicine of Tunis, University Tunis El Manar, Tunisia.
- 2: Neonatal Intensive Care Unit, Center of Maternity and Neonatology of Tunis, University Tunis El Manar, Tunisia.
- 3: Department of Emergency, Center of Maternity and Neonatology of Tunis, University Tunis El Manar, Tunisia.

Corresponding author:

Chourou Hajer

Assistant

Neonatal Intensive Care Unit

Center of Maternity and Neonatology of Tunis, University Tunis El Manar, Tunisia.

Address: La Rabta Jebbari 1007 Tunis. Tunisia

Email: <u>hajerchourou@gmail.com</u>

hajer.chourou@fmt.utm.tn

Uterine rupture represents one of the most severe obstetric affections. It is defined as a

complete or a partial tearing of the uterine wall. Women with a prior cesarian section are

reported to have a higher risk of having this situation. Moreover, maternal death and most of

all middle and long terms adverse consequences remain a great preoccupation. On another

scale, neonatal death and ulterior deterioration remain very high, especially in low-income

countries.

A 24-year-old woman with a history of previous cesarean section presented at 35 weeks of

gestation with pelvic pain without bleeding. Emergency cesarean section revealed a complete

uterine rupture at the scar site from the previous cesarean section. Remarkably, the fetus

managed to seal the rupture using the right temporal region, forearm, and right leg, avoiding

significant complications. The mother had an uncomplicated postoperative course and was

discharged after 48 hours of surveillance.

We presented by this case an extraordinary case of a uterine rupture where both mother and

child had a good outcome. This rare evolution was reported only one time in literature. For

this reason, a history of caesarean delivery might present a huge challenge for obstetricians

and neonates.

Key words: cesarean Section; diagnosis; perinatal morbidity; uterine rupture; scarred uterine

rupture.

Abbreviations: CS: cesarean section,

Introduction

Uterine rupture remains a rare but deadly situation, occurring in less than 0.5 % of pregnancies worldwide. ^{1,2} Higher incidence of uterine rupture cases has been reported in developing countries, especially in African countries, in comparison to developed countries. However, maternal and neonatal death remains notably elevated. ^{3,4} In a recent study, the incidence of uterine rupture in the Maternity and Neonatology Center of Bizerte in Tunisia was estimated at 1.7% in women attempting vaginal birth after a previous cesarean section. ⁵ Multiple risk factors have been identified in literature as predictive of uterine rupture such as a history of uterine surgery or cesarean section, multiparity, forceps delivery, the inadequate use of uterotonic drugs and even congenital uterine malformation such as bicornuate uterus. ⁶ Review indicated that the majority of uterine rupture occurred in parturient women who have delivered via cesarian in the past. ⁷ Signs of uterine rupture vary significantly and are not specific, presenting a diagnostic challenge for practitioners. ⁸

In this paper, we describe a case of a uterine rupture in the third trimester with a favorable fetal and maternal outcomes.

Case report

We present a case involving a premature male baby delivered via cesarean section (CS) at 35 weeks of gestation. The mother, aged 24, had a medical history of schizophrenia and was under neuroleptic medication. Her previous pregnancy, a year ago, necessitated a CS due to fetal macrosomia and breech position. Prenatal care was limited. Screening for aneuploidies was not performed. Regarding prenatal ultrasound, only the first-trimester scan was conducted and no abnormalities were detected.

At 35 weeks, the mother visited the emergency room for pelvic pain without bleeding. An ultrasound revealed severe oligohydramnios, intrauterine growth restriction, bilateral pyelocaliceal dilation, normal-sized kidneys, and duodenal atresia. Fetal distress mandated an emergency CS, during which surgeons discovered a complete uterine rupture at the previous CS scar site.

Remarkably, the fetus managed to seal the rupture using the right temporal region (figure 1A), forearm (figure 1B), and right leg (figure 1C), averting bleeding or membrane rupture. Apgar scores at 1 and 3 minutes were 8 and 10, respectively. The newborn weighed 1300 grams, measured 42 centimeters in height, and had a head circumference of 28 centimeters. He was admitted to the neonatal intensive care unit, displaying low muscle tone and Down syndrome's dysmorphic features but no respiratory distress. For the mother, the postoperative course was uncomplicated, and she was discharged home after 48-hour surveillance.

On the 3rd day, surgery for duodenal atresia was successful (duodenoduodenostomy with appendectomy), without complications. At 12 days old, feeding intolerance surfaced, leading to a four-day bowel rest, followed by a gradual reintroduction of enteral feeding. Full feeding was achieved at 30 days old.

Subsequent karyotyping confirmed Down syndrome. Echocardiography showed no congenital heart disease. Renal ultrasound revealed minor right-sided pyelocaliceal dilation with no complications. Hypothyroidism was diagnosed on day 11 (TSH > 60 mUI/L, FT4 = 6.63 pmol/L), prompting initiation of L-thyroxine therapy.

The baby was discharged after 49 days, weighing 2050 grams, and continued L-thyroxine treatment with scheduled outpatient follow-ups.

Discussion

We reported an exceptional instance of uterine rupture where the baby adhered his forehead, left forearm and leg to the breached area, effectively preventing hemorrhage, umbilical cord prolapse, and amniotic fluid leakage, consequently averting any potential maternal or fetal complications.

Uterine rupture remains one of the most severe incidents for both the baby and the pregnant woman. Studies have shown that prevalence and outcome of uterine rupture widely varies between countries. They are significantly correlated with the national economic, educational, and medical level, and whether women have regular prenatal examination. Scarred uterus, generally a caesarean section scarstill the main risk factor for uterine rupture during pregnancy. In recent years, studies reported more and more uterine rupture secondary to gynecological surgery (uterine fibroids excision accounted for 29.6% of the total number of scarred uterine ruptures, followed by corneal pregnancy resection 22.2%) with high maternal and neonatal mortality.

In our country, authors described a rate of 1.7% of uterine rupture with vaginal birth after cesarean section[5].Guidelines have been published to avoid this deadly obstetric complication especially in women presented with a previous CS.^{11,12} The risk of uterine rupture is even greater when the previous CS occurred in less than two years.¹³

Signs of uterine rupture vary significantly and are not specific, presenting a diagnostic challenge for practitioners. Most common signs are abdominal or pelvic pain, acute vaginal bleeding, changes in the uterine shape with cessation of the contractions, signs of hemodynamic instability, and most of them all fetal heart rate abnormalities.^{6,8}

The described case occurred outside of labor. Besides experiencing abdominal pain, there were no other typical clinical signs of uterine rupture. An incomplete diagnostic picture,

notably the absence of contractions could havecontributed to a delay in making the diagnosis. Fortunately, that was not our case.

Both maternal and neonatal mortality remain high.¹⁴ Maternal outcomes are severe, spanning from hypovolemic shock to hysterectomy. On another hand, perinatal consequences remain a serious problem. Savukyne et al reported an overall perinatal mortality of 17%.¹⁵ Other studies described an even higher mortality in unscarred uteri attending 50.6%.¹² Authors have shown that parturients with delayed diagnosis of uterine rupture have poorer maternal outcomes.¹⁴

Regarding fetal prognosis, disruption of oxygen supply to the fetus can cause death or long-term disability. Complete rupture with fetal and/or placental extrusion into the mother's abdominal cavity is associated with worse perinatal outcomes. ¹⁴ Davidesko et al showed that several risk factors were identified for intrapartum fetal death, with shoulder dystocia demonstrating the highest risk followed by uterine rupture (a OR 19.0, 95% CI 7.0-51.4, p < 0.05). Unfortunately, these factors are often neither preventable nor predictable. ¹⁶

In a 10-years retrospective study including 27 complete ruptures occurred among 58 614 women, Wu C et al reported metabolic acidosis among 32% neonates.¹⁷ Within this group,21% were diagnosed with hypoxicischaemic encephalopathy and two babes (11%) developed cerebral palsy at follow-up. AL-Zirqi et al showed 23.0% neonatal intensive care unit admission,26,2% neonatal death rate and 6,1% of ischemic encephalopathy. The authors showed also that the risk of death is significantly increased when the time to delivery was over 30 minutes (OR 16.7; 95% CI 6.4-43.5).¹⁸

Reviewing literature for similar reported cases, only one case has been reported. In 2017, a French team described the case of a 36 weeks gestation age fetus who saved himself and his mother by being sucked in the uterine tear.¹⁹

Conclusion

The raising rates of cesarean deliveries, especially in developing countries, might present a huge challenge for obstetricians and neonates. Therefore, a better understanding and a better management of this major issue should lead to the establishment of protocols and most of all, the reduction of cesarean section rates.

Acknowledgments: Not applicable.

Conflict of Interest: None declared

Funding: No.

Declarations: written informed consent was obtained from both parents.

Consent for publication : written informed consent for publication was obtained from both parents.

Availability of data and materials : The datasets used during the current study are available from the corresponding author on reasonable request.

Competing interests: The authors declare that they have no competing interests.

References

- Amikam U, Hochberg A, Abramov S, Lavie A, Yogev Y, Hiersch L. Risk factors for maternal complications following uterine rupture: a 12-year single-center experience.
 Arch Gynecol Obstet 2024;309(5):1863–1871
- 2. Motomura K, Ganchimeg T, Nagata C, et al. Incidence and outcomes of uterine rupture among women with prior caesarean section: WHO Multicountry Survey on Maternal and Newborn Health. Sci Rep 2017;7:44093
- 3. Mise à jour thérapeutique et pronostique de la rupture utérine dans une maternité à Bangui, CAR PubMed [Internet]. [cited 2024 Apr 30]. Available from: https://pubmed.ncbi.nlm.nih.gov/37529553/
- 4. Alemu AA, Bitew MS, Gelaw KA, Zeleke LB, Kassa GM. Prevalence and determinants of uterine rupture in Ethiopia: a systematic review and meta-analysis. Sci Rep 2020;10(1):17603
- 5. Ayachi A, Derouich S, Morjene I, Mkaouer L, Mnaser D, Mourali M. [Predictors of birth outcomes related to women with a previous caesarean section: experience of a Motherhood Center, Bizerte]. Pan Afr Med J 2016;25:76
- 6. Figueiró-Filho EA, Gomez JM, Farine D. Risk Factors Associated with Uterine Rupture and Dehiscence: A Cross-Sectional Canadian Study. Rev Bras Ginecol Obstet 2021;43(11):820–825

- 7. Abdulmane MM, Sheikhali OM, Alhowaidi RM, Qazi A, Ghazi K. Diagnosis and Management of Uterine Rupture in the Third Trimester of Pregnancy: A Case Series and Literature Review Cureus. 2023;15(6):e39861
- 8. Hruban L, Jouzova A, Janku P, et al. Conservative management of complete fetal expulsion into the abdominal cavity after silent uterine rupture case report. BMC Pregnancy Childbirth 2023;23(1):500
- 9. Vandenberghe G, Bloemenkamp K, Berlage S, et al. The International Network of Obstetric Survey Systems study of uterine rupture: a descriptive multi-country population-based study. BJOG 2019;126(3):370–381
- 10. Zhou Q, Zhou X, Feng L, Wang SS. Complete Rupture of the Pregnant Uterus: A 10-year Retrospective Descriptive Study. Curr Med Sci 2022;42(1):177–184
- 11. Sentilhes L, Vayssière C, Beucher G, et al. Delivery for women with a previous cesarean: guidelines for clinical practice from the French College of Gynecologists and Obstetricians (CNGOF). Eur J Obstet Gynecol Reprod Biol 2013;170(1):25–32
- 12. Le Ray C, Girault A, Merrer J, Bonnet C, Blondel B. Impact of national guidelines on the cesarean delivery rate in France: A 2010-2016 comparison using the Robson classification. Eur J Obstet Gynecol Reprod Biol 2020;252:359–365
- 13. Dimitrova D, Kästner AL, Kästner AN, Paping A, Henrich W, Braun T. Risk factors and outcomes associated with type of uterine rupture. Arch Gynecol Obstet 2022;306(6):1967–1977
- McLeish SF, Murchison AB, Smith DM, Ghahremani T, Johnson IM, Magann EF.
 Predicting Uterine Rupture Risk Using Lower Uterine Segment Measurement During

- Pregnancy With Cesarean History: How Reliable Is It? A Review. Obstet Gynecol Surv 2023;78(5):302–308
- 15. Savukyne E, Bykovaite-Stankeviciene R, Machtejeviene E, Nadisauskiene R, Maciuleviciene R. Symptomatic Uterine Rupture: A Fifteen Year Review. Medicina (Kaunas) 2020;56(11):574
- 16. Davidesko S, Levitas E, Sheiner E, Wainstock T, Pariente G. Critical analysis of risk factors for intrapartum fetal death. Arch Gynecol Obstet 2023;308(4):1239–1245
- 17. Wu C, McGee T. Ten years of uterine rupture in an Australian tertiary hospital. Aust N Z J Obstet Gynaecol 2021;61(6):862–869
- 18. Al-Zirqi I, Daltveit AK, Vangen S. Infant outcome after complete uterine rupture. Am J Obstet Gynecol 2018;219(1):109.e1-109.e8
- 19. Guckert M, Bleu G, Subtil D, Garabedian C, Rakza T, Fourquet T. Saved by its back: An amazing story of uterine rupture! Eur J Obstet Gynecol Reprod Biol 2017;215:257–258



Figure Captions

Figure 1: Temporal (fig A black arrows), forearm (fig B black arrows), and leg (fig C black arrows) hematomas in relation with the closer of the breach of the uterine rupture



