

# Evaluating endoscopic ultrasound-guided tissue acquisition for diagnosis of small pancreatic neuroendocrine neoplasms

OPEN  
ACCESS

## Authors

Hiromune Katsuda<sup>1</sup>, Masanori Kobayashi<sup>1</sup> , Go Ito<sup>1</sup>, Ami Kawamoto<sup>1</sup>, Susumu Krimura<sup>2</sup>, Hiroyuki Sato<sup>3</sup>, Akihiro Hirakawa<sup>3</sup>, Keiichi Akahoshi<sup>4</sup>, Atsushi Kudo<sup>4</sup>, Kazuo Ohtsuka<sup>1</sup>, Ryuichi Okamoto<sup>1</sup>

## Institutions

- 1 Gastroenterology and Hepatology, Tokyo Medical and Dental University, Bunkyo-ku, Japan
- 2 Pathology, Tokyo Medical and Dental University, Bunkyo-ku, Japan
- 3 Clinical Biostatistics, Tokyo Medical and Dental University Graduate School of Medical and Dental Sciences, Bunkyo-ku, Japan
- 4 Hepatobiliary and Pancreatic Surgery, Tokyo Medical and Dental University, Bunkyo-ku, Japan

## Key words

Endoscopic ultrasonography, Pancreas, Tissue diagnosis, Fine-needle aspiration/biopsy

received 11.7.2024

accepted after revision 26.9.2024

accepted manuscript online 7.10.2024

## Bibliography

Endosc Int Open 2024; 12: E1379–E1385


DOI 10.1055/a-2422-9363

ISSN 2364-3722

© 2024. The Author(s).

This is an open access article published by Thieme under the terms of the Creative Commons Attribution-NonDerivative-NonCommercial License, permitting copying and reproduction so long as the original work is given appropriate credit. Contents may not be used for commercial purposes, or adapted, remixed, transformed or built upon. (<https://creativecommons.org/licenses/by-nc-nd/4.0/>)

Georg Thieme Verlag KG, Oswald-Hesse-Straße 50, 70469 Stuttgart, Germany

 Supplementary Material is available at <https://doi.org/10.1055/a-2422-9363>

## Corresponding author

Dr. Masanori Kobayashi, Tokyo Medical and Dental University, Gastroenterology and Hepatology, Bunkyo-ku, Japan  
[mkobayashi.gast@tmd.ac.jp](mailto:mkobayashi.gast@tmd.ac.jp)

## ABSTRACT

**Background and study aims** Although small hypervascular tumors are suspected to be pancreatic neuroendocrine tumors (p-NENs), their diagnosis and treatment are challenging. This study evaluated the usefulness of endoscopic ultrasound-guided tissue acquisition (EUS-TA) for diagnosis of small p-NENs.

**Methods** All p-NEN lesions that underwent EUS-TA at our hospital between April 2018 and December 2023 were retrospectively analyzed. The diagnostic sensitivity of EUS-TA and the concordance rate of grading with EUS-TA and surgical specimens were examined. The lesions were grouped by size.

**Results** The diagnostic sensitivity of EUS-TA was analyzed for 82 lesions, of which 44 were compared with postoperative specimens for grading. The definitive diagnosis was neuroendocrine tumor (NET) in 75 lesions, neuroendocrine carcinoma in five lesions, and mixed neuroendocrine non-neuroendocrine neoplasm in two lesions. Thirty tumors were  $\leq 10$  mm, 30 were 10 to 20 mm, and 22 were  $> 20$  mm, and the diagnostic sensitivities were 96.7%, 96.7%, and 90.9%, respectively. Concordance rates for grading were 94.4%, 82.4%, and 77.8% for tumors  $\leq 10$  mm, 10 to 20 mm, and  $\geq 20$  mm, respectively, with Cohen's kappa coefficients of 0.64, 0.48, and 0.40, respectively.

**Conclusions** EUS-TA showed adequate diagnostic sensitivity and grading agreement for p-NENs of all sizes, allowing for determination of appropriate treatment.

## Introduction

Pancreatic neuroendocrine neoplasm (p-NEN) is a rare pancreatic tumor that accounts for 2% to 3% of all pancreatic neoplasms [1]. According to the 2019 World Health Organization (WHO) classification system, neuroendocrine neoplasms

(NENs) are classified as neuroendocrine tumors (NETs), neuroendocrine carcinomas (NECs), and mixed neuroendocrine non-neuroendocrine neoplasms (MiNENs). NETs are further graded based on the Ki-67 index (G1: Ki-67 index  $< 3\%$ ; G2: Ki-67 index 3–20%; G3: Ki-67 index  $> 20\%$ ) [2]. Pancreatic NECs and MiNENs are associated with extremely poor prognoses and

are typically treated with chemotherapy [3,4]. In contrast, surgical resection is generally performed for p-NET due to its malignant potential. However, the European Neuroendocrine Tumor Society (ENETS) suggests that this observation may also be considered for p-NETs that are <20 mm, nonfunctional, classified as G1 or low G2, asymptomatic, and predominantly in the head of the pancreas, show no radiologic malignant findings, and have no other patient-related factors [5].

Recent advances in imaging diagnostic equipment have led to an increase in incidentally-diagnosed p-NET [6,7], resulting in a parallel rise in detection of small p-NETs [8]. p-NETs ≤10 mm demonstrate malignancy and are graded from G1 to G3 [9]. p-NET grading has been reported as an independent risk factor for metastasis [10]. Of all tumors, including those <5 mm, 33% exhibit regional lymph node metastasis and 11% exhibit distant metastasis [11]. Therefore, to establish a treatment strategy for p-NENs ≤10 mm in diameter, precise grading based on the Ki-67 index is necessary. However, no previous studies have assessed the diagnostic accuracy of endoscopic ultrasound-guided tissue acquisition (EUS-TA) specifically for p-NETs ≤10 mm. Therefore, this study analyzed the diagnostic utility of EUS-TA for p-NENs ≤10 mm and assessed the concordance rate for grading these p-NETs by comparing the EUS-TA results with the histological results.

## Patients and methods

### Patient selection

Data from patients referred to Tokyo Medical and Dental University Hospital between April 2018 and December 2023 based on a clinical suspicion of p-NEN for whom EUS-TA was performed were retrospectively analyzed. When surgery was conducted, definitive diagnosis was based on the surgical specimens. When surgery was not performed, definitive diagnosis was determined using biochemical, radiological, and somatostatin receptor imaging assessments conducted during a 6-month follow-up period. In cases with multiple lesions, all lesions for which EUS-TA was performed were included in the analysis.

Patient age, sex, endocrinological symptoms, cystic components, and surgical history and the primary tumor location, puncture site, needle gauge, needle type, number of punctures, EUS-TA diagnosis, final diagnosis, complication, and multiple endocrine neoplasia type 1 (MEN-1) data were extracted from patient charts.

### EUS-TA procedure

EUS-TA was conducted using a GF-UCT260 ultrasound gastrovideoscope (Olympus, Tokyo, Japan) and an EU-ME2 PREMIER PLUS (Olympus, Tokyo, Japan) ultrasound processor was used. Acquire (Boston Scientific, Marlborough, Massachusetts, United States) 22- or 25-G needles, SharkCore (Medtronic, Dublin, Ireland) 22- or 25-G needles, and Trident (Century Medical, Tokyo, Japan) 22-G needles were used during fine-needle biopsy (FNB). EZ shot 3 plus (Olympus, Tokyo, Japan) 25-G needles were used for fine-needle aspiration. The puncture needle was selected at surgeon discretion. Basically, when performing EUS-

TA, continuous suction was applied using a 20-mL syringe and the lesion was punctured with 20 rapid suction strokes. Rapid onsite specimen evaluation is not performed at our hospital; therefore, EUS-TA was considered complete when it was judged that an adequate amount of white tissue had been acquired from the tumor.

### Histopathology and Ki-67 assessment

Specimens acquired using EUS-TA were rinsed with physiological saline solution. The solid part of the specimen, including white tissue, was fixed in 10% neutral buffered formalin and underwent histological analysis. After 24 hours of formalin fixation, histological samples were embedded in paraffin and treated as normal tissue blocks. Thin, 3-μm sections were sliced from the paraffin-embedded cell blocks and stained with hematoxylin and eosin.

Specimens collected using EUS-TA were evaluated by two or more experienced pathologists to determine the definitive diagnosis. p-NEN was diagnosed when chromogranin A (CGA), synaptophysin (SYN), and/or neural cell adhesion molecule (CD56) results were positive. The Ki-67 index was assessed using at least 500 cells in areas with the highest density of Ki-



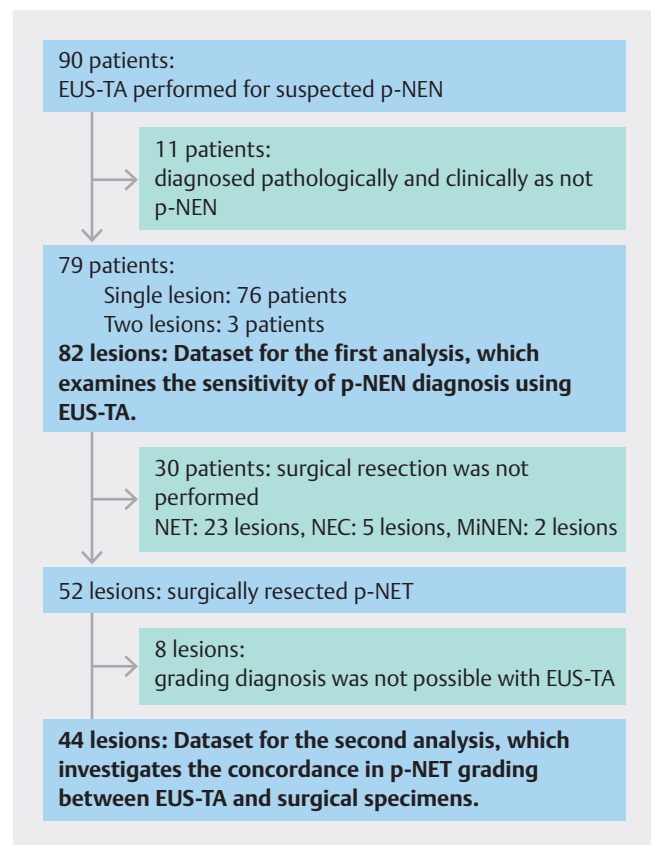

► **Fig. 1** Study flow chart. p-NEN, pancreatic neuroendocrine neoplasm; EUS-TA, endoscopic ultrasound-guided tissue acquisition; NET, neuroendocrine tumor; NEC, neuroendocrine carcinoma; MiNEN, mixed neuroendocrine non-neuroendocrine neoplasm; p-NET, pancreatic neuroendocrine tumor.

► **Table 1** Characteristics of p-NEN lesions that underwent EUS-TA.

		Total	≤10 mm	10–20 mm	>20 mm	P value
<b>Number of lesions</b>		<b>82</b>	<b>30</b>	<b>30</b>	<b>22</b>	
Age (years)	Median (IQR)	64 (54.3–73)	64 (54.8–72.3)	65 (56–74.8)	61.5 (52–70.5)	0.65
Sex	Male/female	39/43	14/16	15/15	10/12	0.94
Size (mm)	Median (IQR)	12 (9–22)	8.4 (7.8–9.8)	12.4 (12–15)	35.5 (26.3–50)	
Symptoms	N (%)	7 (8.5)	2 (6.7)	3 (10.0)	2 (9.1)	0.89
Cystic component	N (%)	4 (4.9)	0 (0.0)	1 (3.3)	3 (13.6)	0.07
Metastasis	N (%)	15 (18.3)	0 (0.0)	4 (13.3)	11 (50.0)	<b>&lt;0.01</b>
Multiple lesion	N (%)	14 (17.1)	7 (23.3)	2 (6.7)	5 (22.7)	0.16
MEN1	N (%)	5 (6.1)	3 (10.0)	0 (0.0)	2 (9.1)	0.23
Tumor location						0.31
▪ Head	N (%)	26 (31.7)	6 (20.0)	12 (40.0)	8 (36.4)	
▪ Body	N (%)	29 (35.4)	12 (40.0)	9 (30.0)	8 (36.4)	
▪ Tail	N (%)	27 (32.9)	12 (40.0)	9 (30.0)	6 (27.3)	
Surgery	N (%)	52 (63.4)	22 (73.3)	18 (60.0)	12 (54.5)	<b>0.03</b>
Final diagnosis						<b>0.02</b>
▪ NET G1	N (%)	58 (70.7)	28 (93.3)	20 (66.7)	10 (45.5)	
▪ NET G2	N (%)	15 (18.3)	2 (6.7)	7 (23.3)	6 (27.3)	
▪ NET G3	N (%)	1 (1.2)	0 (0.0)	1 (3.3)	0 (0.0)	
▪ NET (grading undiagnosed)	N (%)	1 (1.2)	0 (0.0)	0 (0.0)	1 (4.5)	
▪ NEC	N (%)	5 (6.1)	0 (0.0)	2 (6.7)	3 (13.6)	
▪ MiNEN	N (%)	2 (2.4)	0 (0.0)	0 (0.0)	2 (9.1)	

Statistically significant P values are indicated in bold.

EUS-TA, endoscopic ultrasound-guided tissue acquisition; FNA, fine-needle aspiration; FNB, fine-needle biopsy; IQR, interquartile range; MEN 1, multiple endocrine neoplasia type 1; MiNEN, mixed neuroendocrine non-neuroendocrine neoplasm; NEC, neuroendocrine carcinoma; NET, neuroendocrine tumor; p-NEN, pancreatic neuroendocrine tumor.

67+ cells (hotspots), as recommended by the WHO [12]. If 500 cells could not be evaluated, the tumor was not graded.

Surgical specimens were fixed with 10% neutral buffered formalin for 48 hours and sliced into sections <5 mm thick for lesion identification. After paraffin embedding, the specimens were processed in the same manner as EUS-TA specimens.

Immunostaining of the largest segment of the lesion was performed for diagnosis. Ki-67 hotspots were identified within the specimens and were evaluated using the same criteria as the EUS-TA specimens.

### Analytic endpoint

EUS-TA sensitivity for diagnosis of p-NEN pathologically diagnosed using EUS-TA or surgery was determined. Then, the concordance rate of grading among cases with both EUS-TA and surgical specimen grades was investigated. These endpoints were compared among groups based on tumor diameter: ≤10 mm, 10 to 20 mm, and >20 mm.

### Statistical analysis

Continuous variables are presented as median and interquartile range (IQR), and categorical variables are presented as frequency and percentage. Distributions of continuous and categorical variables among the three groups of lesion sizes were compared using the Wilcoxon rank-sum and chi-squared tests, respectively. Sensitivity and 95% confidence intervals (CI) for the diagnosis of p-NEN using EUS-TA were calculated. The concordance rate (95% CI) of p-NET grading between EUS-TA and surgical specimens was evaluated, as was the kappa coefficient ( $\kappa$ ) to quantify consistency. For each categorical variable, we calculated odds ratios and 95% confidence intervals (95% CIs) for correct diagnosis of p-NEN using EUS-TA and the concordance rate of p-NET grading between EUS-TA and surgical specimens using univariable and multivariable logistic regression analyses. Statistical significance was set at  $P < 0.05$ . All statistical analyses were performed using SAS version 9.4 (SAS Institute Inc., Cary, North Carolina, United States).



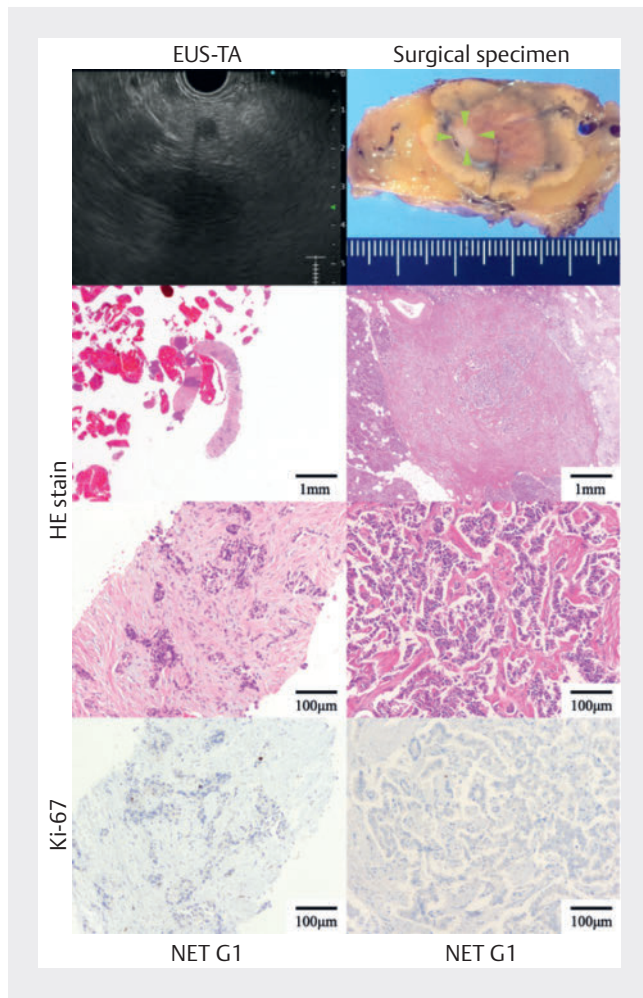

► **Fig. 2** Representative images of diagnosis of small pancreatic neuroendocrine neoplasm using endoscopic ultrasound-guided tissue acquisition (EUS-TA).

The smallest tumor diameter for which grading in this study could be assessed was 5 mm. The left row shows the EUS-TA specimen and the right row shows the surgical specimens (green arrowheads indicate the tumor site). The uppermost left row shows the EUS image and the uppermost right row shows the surgical specimen. The middle two rows are hematoxylin and eosin-stained sections and the bottom row is a section stained for Ki-67.

## Results

EUS-TA was performed in 90 patients with clinically suspected p-NEN. Eleven patients were excluded from this study because p-NEN was pathologically and clinically ruled out in these patients. Among the remaining 79 patients, three underwent EUS-TA for two lesions. Therefore, 82 lesions were included in this study (► **Fig. 1**), including 39 in male patients and 43 in female patients (► **Table 1**). Median patient age was 64 years (IQR: 54.3–73 years) and median lesion size was 12 mm (IQR: 9–22 mm). Fifty-two lesions (63.4%) were surgically resected. Among the remaining 30 lesions, two were MiNEN, five were NEC, and 23 were NET. The NET lesions were not resected due to evidence of metastasis ( $n = 6$ ), small size ( $n = 10$ ), MEN-1 ( $n =$

2), and placement on the surgical waitlist ( $n = 5$ ) (► **Fig. 1**). The final pathological diagnosis was NET G1 in 58 lesions, NET G2 in 15 lesions, NET G3 in one lesion, and NET of undiagnosed grade in one lesion.

Thirty lesions were  $\leq 10$  mm, 30 were 10 to 20 mm, and 22 were  $> 20$  mm. Larger lesions were more likely to be associated with metastasis, leading to a significant decrease in the number of surgical interventions. Similarly, larger lesions were significantly associated with higher malignancy rates (► **Table 1**).

Needle type and needle gauge, number of punctures, puncture site, and complications were not significantly different between the lesion size groups (► **Table 2**). Representative images of diagnosis of p-NENs  $< 10$  mm are shown in ► **Fig. 2**.

## Sensitivity of EUS-TA

Overall sensitivity of EUS-TA for diagnosis of p-NEN was 95.1% (95% CI: 88.0–98.7). Among lesions  $\leq 10$  mm, 10–20 mm, and  $\geq 20$  mm, diagnostic sensitivity of EUS-TA was 96.7% (95% CI: 82.8–99.9), 96.7% (95% CI: 82.8–99.9), and 90.9% (95% CI: 70.8–98.9), respectively (► **Table 3**). Due to the small number of cases associated with each factor, both univariate and multivariate analyses lacked sufficient statistical power, making it impossible to conduct analyses of factors associated with the correct diagnosis of p-NEN using EUS-TA (Supplementary Table 1).

## Concordance of p-NET grading between EUS-TA and surgical specimens

Fifty-two patients with p-NET lesions underwent surgery. However, four of these lesions could not be diagnosed as p-NET using EUS-TA and four could not be graded using EUS-TA. The remaining 44 lesions were included in the second analysis in this study (► **Fig. 1**). Preoperatively, 39 lesions were classified as G1 and five lesions were classified as G2 (► **Table 4**). Postoperatively, 35 lesions were classified as G1 and nine were classified as G2. Undergrading was observed in lesions  $> 10$  mm and overgrading was observed in lesions  $\leq 10$  mm.

The overall concordance rate for grading between EUS-TA and surgical specimens was 86.4% (95% CI: 72.6–94.8). For lesions  $\leq 10$  mm, 10–20 mm, and  $> 20$  mm, concordance rates were 94.4% (95% CI: 72.7–99.9), 82.4% (95% CI: 56.6–96.2), and 77.8% (95% CI: 40.0–97.2), respectively. Substantial agreement was observed in the  $\leq 10$  mm group ( $\kappa = 0.64$ ;  $P < 0.01$ ), moderate agreement in all lesions ( $\kappa = 0.50$ ;  $P < 0.01$ ) and the 10–20 mm group ( $\kappa = 0.48$ ;  $P = 0.02$ ), and fair agreement in the  $> 20$  mm group ( $\kappa = 0.40$ ;  $P = 0.13$ ) (► **Table 4**). Due to the small number of cases associated with each factor, both univariate and multivariate analyses lacked sufficient statistical power, making it impossible to conduct analyses of factors associated with the concordance rate of p-NET grading between EUS-TA and surgical specimens (Supplementary Table 2).

## Discussion

In this study, diagnostic sensitivity of EUS-TA for p-NEN was analyzed based on tumor size. The concordance rate of grading between EUS-TA and surgical specimens was also determined.

► **Table 2** Characteristics of EUS-TA procedures.

		Total	≤10 mm	10–20 mm	>20 mm	P value
Number of Cases		82	30	30	22	
Needle type						0.38
▪ FNA	n (%)	3 (3.7)	2 (6.7)	0 (0.0)	1 (4.5)	
▪ FNB	n (%)	79 (96.3)	28 (93.3)	30 (100)	21 (95.5)	
Needle gauge						0.48
▪ 22G	n (%)	75 (91.5)	28 (93.3)	26 (86.7)	21 (95.5)	
▪ 25G	n (%)	7 (8.5)	2 (6.7)	4 (13.3)	1 (4.5)	
Number of punctures						0.07
▪ 1 time	n (%)	14 (17.1)	8 (26.7)	1 (3.3)	5 (22.7)	
▪ 2 times	n (%)	55 (67.1)	20 (66.7)	23 (76.7)	12 (54.6)	
▪ 3 times	n (%)	13 (15.9)	2 (6.7)	6 (20.0)	5 (22.7)	
Puncture site						0.13
▪ Transgastric	n (%)	62 (75.6)	27 (90.0)	21 (70.0)	14 (63.6)	
▪ Transduodenal bulb	n (%)	1 (1.2)	0 (0.0)	1 (3.3)	0 (0.0)	
▪ Transduodenal 2nd part	n (%)	19 (23.2)	3 (10.0)	8 (26.7)	8 (36.4)	
Complications of EUS-TA						0.45
▪ Hemorrhage	n (%)	1 (1.2)	0 (0.0)	1 (3.3)	0 (0.0)	
▪ Pancreatitis	n (%)	2 (2.4)	1 (3.3)	1 (3.3)	0 (0.0)	
EUS-TA diagnosis						0.16
▪ NET G1	n (%)	57 (69.5)	23 (76.7)	23 (76.7)	11 (50.0)	
▪ NET G2	n (%)	8 (9.8)	3 (10.0)	3 (10.0)	2 (9.1)	
▪ NET G3	n (%)	1 (1.2)	0 (0.0)	1 (3.3)	0 (0.0)	
▪ NET (grading undiagnosed)	n (%)	5 (6.1)	3 (10.0)	0 (0.0)	2 (9.1)	
▪ NEC	n (%)	5 (6.1)	0 (0.0)	2 (6.7)	3 (13.6)	
▪ MiNEN	n (%)	2 (2.4)	0 (0.0)	0 (0.0)	2 (9.1)	
▪ No malignancy	n (%)	4 (4.9)	1 (3.3)	1 (3.3)	2 (9.1)	

EUS-TA, endoscopic ultrasound-guided tissue acquisition; FNA, fine-needle aspiration; IQR, interquartile range; MEN 1, multiple endocrine neoplasia type 1; MiNEN, mixed neuroendocrine/non-neuroendocrine neoplasm; NEC, neuroendocrine carcinoma; NET, neuroendocrine tumor.

Larger lesions were associated with higher malignancy and incidence of metastasis, resulting in a greater number of cases in which surgery was not conducted. Lesions >10mm included those with metastasis. Among the lesions ≤10mm, two were G2. G2 is a risk factor for metastasis even in small p-NENs [13], and conservative management was not recommended for these lesions according to ENETS guidelines. Therefore, lesions of all sizes must be diagnosed and malignancy must be assessed via EUS-TA. Among patients with lesions ≤10mm who underwent EUS-TA, pancreatitis was diagnosed in one patient and managed conservatively. Complication rates, including the hemorrhage rate, were not significantly different among lesion size groups, highlighting the safety of EUS-TA (► **Table 2**).

The overall diagnostic sensitivity of EUS-TA for p-NEN was high (► **Table 3**). Similar results were also obtained when limited to surgically resected p-NENs (Supplementary Table 3). FNB needles have been reported to have improved diagnostic performance [14]. Diagnostic sensitivity of EUS-TA using an FNB needle for p-NEN ranges from 90.3% to 100.0% [15, 16, 17, 18], which is similar to sensitivity determined in the current study. Sensitivity was high for each lesion size group in the current study. FNB needles were typically used for EUS-TA in this study, which may account for the high sensitivity in lesions ≤10mm. In addition, p-NENs are easily visualized using EUS and demonstrate high cellularity, which may facilitate tissue acquisition, even from small lesions [19]. Slightly decreased sensitivity for lesions >20mm is thought to be due to inclusion of

► **Table 3** Sensitivity of EUS-TA for p-NEN.

Tumor size	Total (n)	True positive (n)	False negative (n)	Sensitivity (%) (95% CI)
Overall	82	78	4	95.1 (88.0–98.7)
≤10 mm	30	29	1	96.7 (82.8–99.9)
10–20 mm	30	29	1	96.7 (82.8–99.9)
>20 mm	22	20	2	90.9 (70.8–98.9)

EUS-TA, endoscopic ultrasound-guided tissue acquisition; p-NEN, pancreatic neuroendocrine neoplasm; 95% CI: 95% confidence interval.

► **Table 4** Concordance rate for grading between EUS-FNA and surgical specimens.

EUS-TA diagnosis	Total (n)		Surgical diagnosis (n)		Concordance rate % (95% CI)	Kappa coefficient	
			G1	G2		κ	P
Overall	44	G1	34	5	86.4 (72.6–94.8)	0.50	<0.01
		G2	1	4			
≤10 mm	18	G1	16	0	94.4 (72.7–99.9)	0.64	<0.01
		G2	1	1			
10–20 mm	17	G1	12	3	82.4 (56.6–96.2)	0.48	0.02
		G2	0	2			
>20 mm	9	G1	6	2	77.8 (40.0–97.2)	0.40	0.13
		G2	0	1			

Statistically significant *P* values are indicated in bold.

Gray backgrounds indicate lesions where grading did not match.

95% CI, 95% confidence interval; κ, Cohen's kappa coefficient; P, *P* value for kappa coefficient.

cases with low cellularity due to tumor necrosis as the lesions increase in size.

Ki-67 grading was feasible using samples obtained via EUS-TA in most lesions in this study (66/71; 93.0%), including 93.1% of lesions ≤10 mm, 100% of lesions 10 to 20 mm, and 86.7% of lesions >20 mm. Grading of p-NET using an FNB needle has been reported as feasible in 84.7% to 90.3% of lesions in previous studies [19,20], which is consistent with the current results. The concordance rate of p-NET grading between EUS-TA and surgical specimens in the ≤10 mm group indicated substantial agreement (► **Table 4**). In a previous systematic review, the concordance rate of the Ki-67 index for p-NET was 77.5% and the κ was 0.65. Among lesions ≤20 mm, the concordance rate was 84.5% and the κ was 0.59 [20]. In the current study, the κ was highest among lesions ≤10 mm. EUS-TA achieved the wrong grade in six lesions in this study: one lesion in the ≤10-mm group was overgraded and five lesions in the >10 mm group were undergraded (► **Table 4**). In the overgraded case, it was found that the EUS-TA specimen had a high concentration of blood cell components, which may have contributed to overestimation of the Ki-67 index.

Undergrading is more problematic than overgrading because it can lead to misjudgment about cases that should be treated aggressively. As tumor size increases, intratumoral heterogeneity increases [21,22], which may contribute to discre-

pancies in grading. Tissue must be collected from a wide area in large tumors by changing the puncture line or utilizing the fanning method as much as possible to collect tissue from tumor hotspots. In contrast, if the tumor is small, heterogeneity is less likely to occur. Therefore, undergrading is less likely to occur in tumors ≤10 mm when an adequate amount of tissue is collected, allowing for determination of the appropriate treatment strategy.

This study is not without limitations. First, this was a retrospective study and the sample size was limited. There were a few G2 and G3 lesions. Furthermore, the >20-mm group was smaller than the other groups. These factors may affect the concordance rates. Second, because p-NEN were not definitively diagnosed via surgery unless clinically suspected, specificity and accuracy could not be calculated in this study. However, this limitation has also been observed in previous studies.

## Conclusions

In conclusion, with advances in diagnostic imaging, there is a growing demand for diagnosis of small lesions with a clinical suspicion of p-NEN. Some studies have reported aggression in some p-NENs <10 mm and have raised concerns about relying on surveillance alone [23,24]. EUS-TA demonstrated high diagnostic sensitivity and concordance rates for grading p-NENs <10 mm. Therefore, EUS-TA is useful for appropriate diagnosis

of patients with tumors  $\geq$ G2 at risk of metastasis to determine an appropriate treatment strategy, even for small p-NENs. On the other hand, there is still no consensus regarding EUS-TA for small NETs. Therefore, it is necessary to make an informed decision on its indication by thoroughly explaining risks and benefits to the patient.

## Conflict of Interest

The authors declare that they have no conflict of interest.

## References

- [1] Fesinmeyer MD, Austin MA, Li CI et al. Differences in survival by histologic type of pancreatic cancer. *Cancer Epidemiol Biomarkers Prev* 2005; 14: 1766–1773 doi:10.1158/1055-9965.EPI-05-0120
- [2] Gill AJ, Klimstra DS, Lam AK. WHO Classification of Tumours Editorial Board. et al. Neuroendocrine neoplasms. In: WHO Classification of Tumours- Digestive System Tumours. Lyon: IARC Press; 2019: 343–370
- [3] Garcia-Carbonero R, Sorbye H, Baudin E et al. ENETS consensus guidelines for high-grade gastroenteropancreatic neuroendocrine tumors and neuroendocrine carcinomas. *Neuroendocrinology* 2016; 103: 186–194 doi:10.1159/000443172
- [4] Wang F, Lou X, Qin Y et al. Mixed neuroendocrine nonneuroendocrine neoplasms of the pancreas: a case report and literature review of pancreatic mixed neuroendocrine nonneuroendocrine neoplasm. *Gland Surg* 2021; 10: 3443–3452 doi:10.21037/gs-21-564
- [5] Falconi M, Eriksson B, Kaltsas G et al. ENETS consensus guidelines update for the management of patients with functional pancreatic neuroendocrine tumors and non-functional pancreatic neuroendocrine tumors. *Neuroendocrinology* 2016; 103: 153–171
- [6] Yao JC, Hassan M, Phan A et al. One hundred years after “carcinoid”: epidemiology of and prognostic factors for neuroendocrine tumors in 35,825 cases in the United States. *J Clin Oncol* 2008; 26: 3063–3072 doi:10.1200/JCO.2007.15.4377
- [7] Halfdanarson TR, Rubin J, Farnell MB et al. Pancreatic endocrine neoplasms: epidemiology and prognosis of pancreatic endocrine tumors. *Endocr Relat Cancer* 2008; 15: 409–427 doi:10.1677/ERC-07-0221
- [8] Hallet J, Law CHL, Cukier M et al. Exploring the rising incidence of neuroendocrine tumors: a population-based analysis of epidemiology, metastatic presentation, and outcomes. *Cancer* 2015; 121: 589–597 doi:10.1002/cncr.29099
- [9] Jutric Z, Grendar J, Hoen HM et al. Regional metastatic behavior of nonfunctional pancreatic neuroendocrine tumors: impact of lymph node positivity on survival. *Pancreas* 2017; 46: 898–903 doi:10.1097/MPA.0000000000000861
- [10] Pan M, Yang Y, Teng T et al. Development and validation of a simple-to-use nomogram to predict liver metastasis in patients with pancreatic neuroendocrine neoplasms: a large cohort study. *BMC Gastroenterol* 2021; 21: 101
- [11] Gratian L, Pura J, Dinan M et al. Impact of extent of surgery on survival in patients with small non-functional pancreatic neuroendocrine tumors in the United States. *Ann Surg Oncol* 2014; 21: 3515–3521
- [12] Lloyd RV, Osamura RY, Klöppel GN et al. WHO Classification of Tumours of Endocrine Organs. Lyon, France: WHO; 2017
- [13] Javed AA, Pulvirenti A, Zheng J et al. A novel tool to predict nodal metastasis in small pancreatic neuroendocrine tumors: A multicenter study. *Surgery* 2022; 172: 1800–1806 doi:10.1016/j.surg.2022.08.022
- [14] Levine I, Trindade AJ. Endoscopic ultrasound fine needle aspiration vs fine needle biopsy for pancreatic masses, subepithelial lesions, and lymph nodes. *World J Gastroenterol* 2021; 27: 4194–4207 doi:10.3748/wjg.v27.i26.4194
- [15] Eusebi LH, Thorburn D, Toumpanakis C et al. Endoscopic ultrasound-guided fine-needle aspiration vs fine-needle biopsy for the diagnosis of pancreatic neuroendocrine tumors. *Endosc Int Open* 2019; 7: E1393–E1399 doi:10.1055/a-0967-4684
- [16] Witt BL, Factor RE, Chadwick BE et al. Evaluation of the SharkCore needle for EUS-guided core biopsy of pancreatic neuroendocrine tumors. *Endosc Ultrasound* 2018; 7: 323–328 doi:10.4103/eus.eus\_51\_17
- [17] Di Leo M, Poliani L, Rahal D et al. Pancreatic neuroendocrine tumours: the role of endoscopic ultrasound biopsy in diagnosis and grading based on the WHO 2017 classification. *Dig Dis* 2019; 37: 325–333 doi:10.1159/000499172
- [18] Kamata K, Ashida R, Yasukawa S et al. Histological diagnosis and grading of pancreatic neuroendocrine tumor by endoscopic ultrasound-guided fine needle biopsy using a 25-gauge needle with a core trap: A multicenter prospective trial. *Pancreatol* 2020; 20: 1428–1433
- [19] Hijioka S, Hara K, Mizuno N et al. Diagnostic performance and factors influencing the accuracy of EUS-FNA of pancreatic neuroendocrine neoplasms. *J Gastroenterol* 2016; 51: 923–930 doi:10.1007/s00535-016-1164-6
- [20] Ishii T, Katanuma A, Toyonaga H et al. Role of endoscopic ultrasound in the diagnosis of pancreatic neuroendocrine neoplasms. *Diagnostics* 2021; 11: 316 doi:10.3390/diagnostics11020316
- [21] Unno J, Kanno A, Masamune A et al. The usefulness of endoscopic ultrasound-guided fine-needle aspiration for the diagnosis of pancreatic neuroendocrine tumors based on the World Health Organization classification. *Scand J Gastroenterol* 2014; 49: 1367–1374 doi:10.3109/00365521.2014.934909
- [22] Fujimori N, Osoegawa T, Lee L et al. Efficacy of endoscopic ultrasonography and endoscopic ultrasonography-guided fine-needle aspiration for the diagnosis and grading of pancreatic neuroendocrine tumors. *Scand J Gastroenterol* 2016; 51: 245–252 doi:10.3109/00365521.2015.1083050
- [23] Arra DASM, Ribeiro HSC, Henklain G et al. Surgery or active surveillance for pNETs < 2 cm: preliminary results from a single center Brazilian cohort. *J Surg Oncol* 2022; 126: 168–174 doi:10.1002/jso.26931
- [24] Perinel J, Nappo G, Zerbi A et al. Sporadic nonfunctional pancreatic neuroendocrine tumors: risk of lymph node metastases and aggressiveness according to tumor size: a multicenter international study. *Surgery* 2022; 172: 975–981 doi:10.1016/j.surg.2022.04.013