

Endoscopy International Open

Safety of intrabiliary radiofrequency ablation in cases of residual and recurrent neoplasia after endoscopic papillectomy

Yanis Dahel, Fabrice Caillol, Jean-Philippe Ratone, Cristophe Zemmour, Anais Palen, Jonathan Garnier, Solene Hoibian, Marc Giovannini.

Affiliations below.

DOI: 10.1055/a-2487-2598

Please cite this article as: Dahel Y, Caillol F, Ratone J-P et al. Safety of intrabiliary radiofrequency ablation in cases of residual and recurrent neoplasia after endoscopic papillectomy. *Endoscopy International Open* 2024. doi: 10.1055/a-2487-2598

Conflict of Interest: Marc Giovannini is consultant for Taewong compagny. The remaining authors have no conflict of interest to declare.

Abstract:

Background and Aims

Intrabiliary radiofrequency ablation (IB-RFA) is a therapeutic option for cases of positive margins or recurrence after endoscopic papillectomy (EP) for superficial neoplasia. We report our experience concerning safety and efficiency of IB-RFA.

Patients and methods

Single tertiary center retrospective study. All patients who underwent IB-RFA indicated in cases of residual or recurrent neoplasia after EP were included. We assessed morbidity (< 30 days) and late complication (> 30 days). Secondary outcomes were clinical success and late recurrence (absence of recurrence at the papillectomy site 12months after IB-RFA and beyond, respectively).

Results:

Twenty-five patients were included and underwent IB-RFA for deep positive margins (20/25, 80%) and relapse (5/25, 20%), 40 sessions were delivered.

Morbidity rate was 8% (2/24) (one pancreatitis, one bleeding). Acute pancreatitis was significantly more common in the absence of pancreatic stenting (0% vs. 22%, $p=0.046$).

One patient for whom pancreatic stenting failed died from acute severe pancreatitis in the first month (mortality rate = 4%).

Late complications occurred in 12/24 patients (50%) concerning only biliary stricture, all managed endoscopically without sequelae.

The clinical success rate was 92% (22/24), and late recurrence occurred in 2/24 patients (8%).

Conclusions:

IB-RFA is relatively safe and efficient in cases of residual or recurrent neoplasia after EP and is an alternative to surgery in well-selected cases. Biliary stricture occur frequently (50%) but are managed endoscopically without sequelae in all cases.

In case of pancreatic stenting failure and because of the risk of severe acute pancreatitis potentially lethal, IB-RFA should be postponed.

Corresponding Author:

Dr. Yanis Dahel, Paoli-Calmettes Institute, Digestive Endoscopy Unit, Marseille, France, dahely@ipc.unicancer.fr

Affiliations:

Yanis Dahel, Paoli-Calmettes Institute, Digestive Endoscopy Unit, Marseille, France

Fabrice Caillol, Paoli-Calmettes Institute, Digestive Endoscopy Unit, Marseille, France

Jean-Philippe Ratone, Paoli-Calmettes Institute, Digestives Endoscopy Unit, Marseille, France

[...]

Marc Giovannini, Paoli-Calmettes Institute, Digestive Endoscopy Unit, Marseille, France



Introduction

The first snare endoscopic papillectomy (EP) was described in 1983 [1], and this procedure is the gold standard for managing benign tumors of the papilla of Vater and is acceptable for adenocarcinomas strictly limited to the mucosa [2, 3].

This technical endoscopic procedure has a high resection rate of up to 90% considering the need for subsequent endoscopic sessions; in fact, positive margins and relapse are common, occurring in up to 30% of patients [4, 5, 6, 7]. Most of the time, positive lateral margins can be monitored and managed endoscopically with standard tools such as snare resection (SR) or argon plasma coagulation (APC), whereas deep positive margins are more challenging to manage, and their treatment depends on histology and the length of intraductal extension.

In the case of adenocarcinoma in deep positive margins and because of node risk, surgery is indicated, with morbidity and mortality rates of up to 49% and 9%, respectively [8, 9, 10].

For many years, biliary and pancreatic intraductal benign tissue involvement was considered a failure criterion for EP, and because endoscopic tools do not permit complete intraductal ablation, a length > 1 cm was considered a surgical indication [11, 12].

Recently, procedural improvements that involve radiofrequency probes have consisted of applying these probes to the lower part of the biliary and pancreatic ducts to induce coagulative necrosis of the surrounding probe. Several case reports and more recent series of intraductal ablation techniques using cystostomes [13] or radiofrequency probes [14, 15, 16, 17] have been published, and showed promising results, with a clinical success rate of approximately 70%. Adverse events (AEs) occurred in 11% to 50% of cases and mostly consisted of mild acute pancreatitis or duct stenosis [13, 14, 15, 16, 17]. However, these outcomes have mainly been observed over short-term follow-up periods.

We aim to share our long-term experience with the use of intrabiliary radiofrequency ablation (IB-RFA) indicated in cases of residual tissue or relapse after EP to assess the AE rate and clinical success.

Patients and methods

Study design and data collection

Data were retrospectively reviewed from our endoscopy database, and information was collected from consecutive patients who benefited from IB-RFA as indicated for the treatment of ampullary lesions from October 2015, the time at which we performed the procedure for the first time, until October 2022.

Patients who benefited from IB-RFA in cases of positive margins or relapse after EP with a minimum endoscopic monitoring time of 12 months were included. Patients whose follow-up was shorter than 12 months and whose ampulla specimens showed adenoma without dysplasia (adenomyoma) were excluded.

Biliary and pancreatic intraductal involvement were assessed before EP via cross-sectional imaging (computed tomography (CT) and/or magnetic resonance imaging (MRI)), endoscopic ultrasonography (EUS), endoscopic retrograde cholangiography (ERCP) and visual inspection.

Data concerning demographic characteristics, imaging prior to EP (CT, MRI and/or EUS), ERCP, repeat ablative techniques prior to IB-RFA (APC or SR), IB-RFA, procedure-related AEs, histology and the endoscopic follow-up course were collected.

EUS and MRI were not routinely performed during follow-up except in cases of suspected metastasis.

The last follow-up was defined as the last endoscopic course or the date of death.

Our institutional ethical review board and human research committee (2021-053; 27/07/2021) approved the study.

Definitions and outcomes

The primary outcome was the rate of AEs with morbidity and late complications.

The secondary outcomes were clinical success and late recurrence (> 12 months).

Morbidity was the rate of AEs occurring during the 30 days after IB-RFA and was assessed with the AGREE classification [18]. Late complications were defined as AEs occurring after 30 days.

Adverse events included pancreatitis, bleeding and biliary stricture that was asymptomatic or associated with cholangitis and/or abnormal liver blood tests. Pancreatitis was defined as a threefold increase in serum lipase in the presence of abdominal pain.

Clinical success was defined by the absence of residual tissue 12 months after IB-RFA which was identified macroscopically and/or with tissue sampling.

A positive margin was defined as the presence of neoplastic tissue on the deep margin of the ampullary specimen.

In the case of highly suspicious intrabiliary ingrowth visible by EUS and/or MRI in patients whose histological specimens showed free margin, margins were considered positive when two operators agreed.

The lateral margins included tissue on the duodenal side, and the deep margins included tissue on the biliary and pancreatic duct sides.

Recurrence was defined by the presence of neoplastic tissue, which was histologically proven, at the papillectomy site after at least one normal endoscopic course. The presence of macroscopically highly suspicious tissue ingrowth was considered recurrence when two operators agreed even without histological proof.

Clinical failure was defined as the persistence of neoplasia after 2 sessions of IB-RFA.

Late recurrence was defined as the recurrence of neoplastic tissue at the papillectomy site or metastasis, beyond the time that defined clinical success, which was determined macroscopically and/or with tissue sampling.

Technical success was defined as the successful placement of the radiofrequency probe in the lower part of the common bile duct, and the complete ablation of neoplastic tissue was identified based on the whitening of tissue at the ductal orifice.

Follow-up started on the day of papillary resection and ended on the date of death or final follow up until October 2022, which was the end of the study.

Endoscopic procedure, equipment and follow-up (Figure 1)

IB-RFA was performed under general anaesthesia using a 4.2 mm channel duodenoscope (Pentax Medical, EG38J10 Tokyo, Japan). Rectal indomethacin was administered prior to ERCP.

Depending on operator convenience, additional endoscopic resection (SR and/or APC) was performed at the same time as the IB-RFA procedure.

Prior to applying IB-RFA and depending on technical feasibility, a 5Fr 5 cm pancreatic prophylactic plastic stent was introduced into the main pancreatic duct in the same session. A dedicated 7Fr 18 mm probe (ELRA catheter, Taewong, Seoul, South Korea) 0.035-inch guidewire guided was then introduced into the lower part of the common bile duct under fluoroscopic guidance, delivering a

power of 10 W at 75°C, for 120 seconds using a VIVA Combo generator (STARmed, Seoul, South Korea).

A biliary stent was systematically introduced in the main biliary duct after IB-RFA to prevent stricture. The type of stent depended on operator convenience (fully covered self-expandable metallic stent (FCSEMS) or plastic stent).

Patients were followed-up clinically and endoscopically with standard duodenoscopy 3, 6 and 12 months after IB-RFA and then annually or sooner in cases of AEs.

The decision to perform forceps biopsy during follow-up was based on to the operator's choice.

In cases of histologically proven relapse or if the endoscopic aspect was highly suspicious (presence of macroscopically suspicious tissue ingrowth with agreement of two operators), a new session of IB-RFA was applied.

Statistical analysis

Continuous variables are presented as medians and ranges. Categorical variables are presented as numbers and percentages. The risk of acute pancreatitis was calculated with Fisher's exact test. The significance threshold used was $p < 0.05$. Statistical analysis was performed with EasyMedStat (version 3.24).

Results

Population characteristics (Table 1)

From October 2015 to October 2022, 42 patients underwent IB-RFA for ampullary neoplasia. We excluded 17 patients: 8 had a follow-up shorter than 12 months, 4 had IB-RFA without EP, 2 had ampullary samples showing adenomyoma, 2 had IB-RFA validated by an oncology committee for patients with unresectable ampullary adenocarcinoma responding to therapy, and 1 was lost to follow-up (Figure 2).

We ultimately included 25 patients (14 males, 56%) with a median age of 66 y (range 30-87), all of whom benefited from EP. The median size of the histological specimens was 18.8 mm (range 10–40). Six patients (24%) had a history of familial adenomatous polyposis.

Before EP, intrabiliary duct involvement was present in 11/25 patients (44%), which was visible via EUS in all patients (11/11) and visible via MRI in 3/11 patients.

The length of ductal extension was available for 8/11 patients with a median intrabiliary duct involvement of 7.7 mm (range 2–15). None of our patients had pancreatic intraductal involvement.

After EP, a tissue remnant was endoscopically visible in the lower part of the biliary duct in 11/25 patients (44%).

Histological results (Table 2)

Among the 25 patients included, 5 (20%) had free margins after EP and experienced histologically proven relapse with low-grade dysplasia (LGD). Relapses occurred at a median time of 60 months (3–159) after EP.

Twenty patients (80%) had positive margins after EP. We considered deep margins to be positive because of histological analysis in 16 patients and because of invasion of the bile duct on imaging independent of histological analysis in 4 patients. In these four patients, invasion of the bile duct was diagnosed via preoperative EUS, and the bile duct was dilated.

Histological analysis of deep positive margins (16/20 patients) revealed LGD (n=7), high-grade dysplasia (HGD) (n=6), in situ carcinoma (ISC) (n=1), G2 neuroendocrine tumor (n=1) and adenocarcinoma pT1aR1 in patients who refused surgery.

Four patients (4/25, 16%), whom two had positive margins, underwent complementary endoscopic resection between the time of EP and IB-RFA with SR (n=3) or SR with APC (n=1). The histological results revealed LGD in three patients and HGD in one patient.

Eight patients (8/25, 32%), whom 4 had positive margins, underwent concomitant endoscopic resection at the same time as the first IB-RFA because of neoplastic tissue surrounding the papillectomy area (SR, n=6; APC, n=1; and SR with APC, n=1). The histological results revealed LGD in six patients and HGD in one patient.

IB-RFA (Figure 3)

During the study period, our 25 patients underwent 40 IB-RFA sessions with a technical success rate of 100%. The median follow-up was 37 months (range 12–81). All the data concerning the results are available in Table 3.

Because one patient died during the first 30 days (see below), clinical success was calculated on 24 patients.

Pancreatic stenting failed in 22.5% of the sessions (9/40).

Biliary stenting was performed in 100% of the sessions, with FCSEMS in 60% of the sessions (24/40) and the plastic stent in 40% of the sessions (16/40).

Adverse events (Table 3)

Fifty-six percent of our patients (14/25) experienced at least one AE.

The morbidity rate was 8% (2/25), with one case of mild pancreatitis and one case of bleeding; these cases were managed endoscopically and the patients were discharged from the hospital after 13 and 3 days, respectively.

The mortality rate was 4% (1/25), with one case of fatal acute pancreatitis. The patient died 13 days after a second IB-RFA session.

In the two cases of acute pancreatitis, we failed to introduce a pancreatic stent. The risks of acute pancreatitis per patient and per session were 8% (2/25) and 5% (2/40), respectively.

The risk of acute pancreatitis in patient with pancreatic stenting failure was 22% (2/9).

Accounting for all 40 sessions, acute pancreatitis risk was significantly greater in patient with pancreatic stenting failure (22% vs. 0%, $p=0.046$)

Using the AGREE classification, the AEs were classified as A2 (n=1), A3a (n= 1) and A5 (n=1).

The late complication rate was 50% (12/24), and these complications consisted of only biliary stricture type, which occurred at a median time of 17 months (range 2–74).

At the first endoscopic control, 58% of FCSEMSs (13/24) and 12.5% of plastic stents (2/16) had migrated. In the case of FCSEMS migration, strictures were found during the first endoscopic course in 4 patients or occurred during the follow-up in 4 patients.

Stricture was asymptomatic in 58% of the patients (7/12) or was diagnosed because of cholangitis (n=3), abdominal pain (n=1) or an elevated liver function test (n=1).

One patient experienced both one early complication (bleeding) and one late complication (stricture), both of which were managed endoscopically.

All strictures were successfully managed endoscopically using a FCSEMS, plastic stent, balloon dilation or a new sphincterotomy in 8/12 patients (67%), 2/12 patients (17%), 1/12 (8%) patient and 1/12 patient (8%), respectively. Ongoing stenting was not needed after calibration.

Accounting for patient which stricture were managed with stent (FCSEMS n=8, plastic stent n=2), the median calibration time was 10 months (range 5–20). The median follow-up after stricture treatment was 17.6 months (range 0–56).

Clinical success, clinical failure and late recurrence (Table 4)

The clinical success rate was 92% with 22 patients free from disease 12 months after IB-RFA (histologically proven in 11/22 patients and macroscopically validated in 11/22 patients). The median number of IB-RFA sessions needed was 1.1 (range 1–2).

In cases of IB-RFA indicated for positive margins, the clinical success rate was 90% (17/19), with a median follow-up of 41 months (range 12–81). Patients with positive margins that were histologically proven or unproven had clinical success rates of 80% (12/15) and 100% (4/4) respectively.

In the case of IB-RFA indicated for relapse, clinical success was observed in all patients (5/5) (100%), with a median follow-up of 24 months (range 12–35).

Our patient with pT1aR1 adenocarcinoma who refused surgery was free from disease after 44 months of follow-up.

Two patients (2/24, 8%) experienced clinical failure. One patient who was unfit for surgery had persistent LGD on biopsy even after 12 IB-RFA sessions. One patient underwent pancreaticoduodenectomy 12 months after the first session of IB-RFA because of a lesion that continued to grow into the common bile duct. The surgical specimen was an LGD with 25 mm invasion of the common bile duct.

Two patients (2/24, 8%) experienced late recurrence at a median time of 42.5 months (range 33–52). One patient with ISC on the margin after EP experienced lymph node relapse 33 months after IB-RFA and was still treated with chemotherapy at the 55th month. One patient had a villous aspect of the biliary orifice 52 months after the IB-RFA session, with a negative biopsy. A second IB-RFA session was applied, and the patient was free from disease at the 77th month.

Discussion

We report our experience concerning the safety of IB-RFA in cases of deep positive margins or relapse after EP. This procedure led to non-negligible risk of potentially lethal acute pancreatitis, which could be avoided with pancreatic stenting. Moreover, we report a higher risk of biliary stenosis than expected. We also confirmed that this procedure is efficient, with a clinical success rate of 92%.

The use of an intrabiliary radiofrequency probe is a recently developed tool for the treatment of intraductal involvement in ampullary neoplasia, but the AEs rate is not well established.

The incidence of AEs rates reported in series using IB-RFA varies from 11% to 43% [14, 15, 16, 17]. In our study, the total AE rate, including morbidity and delayed complications, was 56% (n=14/25), and these AEs involved mainly biliary strictures (n=12).

We report two cases of acute pancreatitis, one of which was lethal. The mortality rate was 4% (n=1), and this complication is the only death reported in studies concerning IB-RFA after EP. Excluding case series, a total of 97 cases have been published, which represents a mortality rate of 1.03% and suggests that the procedure is safe [14, 15, 16, 17].

Our patient, who died, consulted clinicians 11 days after the onset of abdominal pain (12 days after IB-RFA). He was diagnosed with acute severe pancreatitis, which was likely due to a pancreatic duct stricture, and he underwent surgery because of high intra-abdominal pressure. He died the next day.

Acute pancreatitis occurred only in patients for whom pancreatic stenting failed. When pancreatic stenting was successful, the rate of acute pancreatitis was 0% in our series. Therefore, IB-RFA is not advised in cases of pancreatic stenting failure because is not an emergency procedure. In our practice, IB-RFA is postponed in this situation because of these findings.

Biliary strictures were present in 48% of our patients (12/25) and were prevented using plastic or FCSEMS stenting, selected based on operator convenience. There was no statistically difference in stricture occurrence depending type of stent, presumably due the limited number of patient. In fact, we noticed that most cases of stricture occurred due to FCSEMS migration (n=8/12). To avoid this migration, plastic stent or FCSEMSs anchored with external plastic stents should be placed [19].

The safety of IB-RFA must be compared that of surgery, which yields morbidity and mortality rates of up to 49% and 9%, respectively [8, 9, 10].

Studies evaluating IB-RFA have used different brands of probes, which differ in length and generator settings. These differences could be responsible for the heterogeneous AE rates. Nevertheless, we cannot yet reach a conclusion in favour of safer settings or materials due to the small sample size and heterogeneity of populations (role of stenting, complementary treatment prior to IB-RFA, and setting of generators).

In our series, we observed a high efficiency (92%) compared with that reported in the literature, with approximately 70% clinical success [14, 15, 16, 17]. Concomitant therapy (APC and/or SR) could increase clinical success even if it is performed in the case of lateral neoplastic tissue and is a therapeutic tool that can be used in routine practice. The absence of systematic forceps biopsy during follow-up is also a limit, but the long follow-up time decreases the risk of missed a relapse (median time of 37 months).

The margin of 4 patients that were initially classified as free on the papillectomy specimen were later reclassified as positive because EUS revealed intrabiliary involvement associated with bile duct dilation. Conversely, the 5 patients who underwent IB-RFA for relapse, all of whom were histologically proven to have LGD, had free margins on the EP specimen. Two patients experienced relapse in the first 6 months following EP and may have been misdiagnosed with positive margins. This findings highlights that histological analysis of margins in EP are difficult and that the treatment of patients with free margins but positive EUS results needs to be discussed especially because the burning effect on the edge of the papillectomy site can lead to misdiagnosis [7].

In our practice, we consider all available examinations (endoscopy, cholangiogram, EUS, CT and MRI) in association with histological results to discuss the indications for IB-RFA procedures, with consideration of their limitations.

Our patient with ISC on the margin after EP was considered to have achieved clinical success but experienced metastatic relapse because of metachronous node metastasis 33 months after a single session of IB-RFA. Such patients likely warrant increased attention, and surgical options should be considered in cases of positive margins or relapse with ISC for patients suitable for surgery.

Based on the above findings and given the difficulty of precisely assessing the length of intraductal involvement and the risk of surgery, we suggest that IB-RFA could be used in cases of benign intrabiliary involvement (positive margin or relapse), up to 20 mm, after eliminating infiltrative tissue with MRI and EUS. Furthermore, this approach requires rigorous follow-up. IB-RFA should not be

performed in cases of ISC on the ampullary specimen margin or pancreatic stenting failure prior to IB-RFA.

Surgery should be considered in cases involving a length > 2 cm, intraductal involvement that increases after the first session of IB-RFA, or a failure of a second session of IB-RFA.

Two key points of our study are the need to avoid IB-RFA in cases of pancreatic stenting failure and the high risk of biliary stricture, the prevention of which by FCSEMS was associated with a high migration rate. Moreover, our long period of follow-up revealed the efficiency of IB-RFA throughout the period: relapse were uncommon among our patients and few data were missing.

The major limitation of our study is the retrospective design, which led to a possible misdiagnosis of AEs; however, in cases of major symptoms and external consultation, our patients are usually referred quickly to us because of the specific care needed. The 4 patients treated without histological results could have falsely improved clinical success rate, but EUS and biliary duct dilation strongly suggested intraductal involvement. The measurement of intraductal ingrowth was not standardized, and histological proof of the absence of recurrence was not systematically obtained; however, because of the long monitoring time, relapse was likely not missed.

Intraductal involvement and IB-RFA must be evaluated and discussed by an experienced team because of the difficulty of assessment mentioned above. The confirmation of the efficiency of this technique in well-selected patients avoids surgery and the related morbidity and mortality for these patients.

Further large-scale studies with standardized generator settings, probes, intraductal assessments and efficient prophylactic stenting are needed to decrease the morbidity of this very promising technique.

IB-RFA in cases of benign positive margins or relapse after endoscopic papillectomy leads to non-negligible AEs rate but is efficient over time. Pancreatic stenting is mandatory before the session because of the risk of acute pancreatitis. Stricture is the main complication, but it was always successfully managed endoscopically in our population.

IB-RFA can avoid-unnecessary surgery but still needs to be discussed by medical and surgical staff in expert centres.

References

- [1] Suzuki K, Kantou U, Murakami Y et al. Two cases with ampullary cancer who underwent endoscopic excision. *Prog Dig Endosc*. 1983; 23: 236-9
- [2] Vanbiervliet G, Strijker M, Arvanitakis M et al. ESGE Guidelines. Endoscopic management of ampullary tumors: European Society of Gastrointestinal Endoscopy (ESGE) Guideline. *Endoscopy* 2021; 53: 429-448.
- [3] Chathadi KV, Khashab MA, Acosta RD et al. ASGE Standards of Practice Committee. The role of endoscopy in ampullary and duodenal adenomas. *Gastrointest Endosc* 2015; 82: 773-781
- [4] Napoleon B, Gincul R, Ponchon T et al. Endoscopic papillectomy for early ampullary tumors: long-term results from a large multicenter prospective study. *Endoscopy* 2014; 46: 127-134.
- [5] Kang SH, Kim KH, K TN et al. Therapeutic outcomes of endoscopic papillectomy for ampullary neoplasms: retrospective analysis of a multicenter study. *BMC Gastroenterology* 2017; 17: 69.
- [6] Van der Wiel SE, Poley JW, Koch AD et al. Endoscopic resection of advanced ampullary adenomas: a single-center 14-year retrospective cohort study. *Surg Endosc* 2019; 33:1180-1188.
- [7] Sakai A, Tsujimae M, Masuda A et al. Clinical outcomes of ampullary neoplasms in resected margin positive or uncertain cases after endoscopic papillectomy. *World J Gastroenterol* 2019; 25: 1387-1397.
- [8] Mattevi C, Garnier J, Marchese U et al. Has the nonresection rate decreased during the last two decades among patients undergoing surgical exploration for pancreatic adenocarcinoma? *BMC Surgery* 2020; 20: 176.
- [9] Song J, Liu H, Li Z et al. Long-term prognosis of surgical treatment for early ampullary cancers and implications for local ampullectomy. *BMC Surgery* 2015; 15: 32.
- [10] Farges O, Bendersky N, Truant S et al. The Theory and Practice of Pancreatic Surgery in France. *Ann Surg* 2017; 266: 797-804.
- [11] Bohnacker S, Seitz U, Nguyen D et al. Endoscopic resection of benign tumors of the duodenal papilla without and with intraductal growth. *Gastrointest Endosc* 2005; 62: 551–560.
- [12] Ridtiti W, Ten D, Schmidt S et al. Endoscopic papillectomy: risk factors for incomplete resection and recurrence during long-term follow-up. *Gastrointest Endosc* 2014; 79: 289–296.
- [13] Perez-Cuadrado-Robles E, Piessevaux H, Moreels TG et al. Combined excision and ablation of ampullary tumors with biliary or pancreatic

intraductal extension is effective even in malignant neoplasms. *UEG Journal* 2019; 7: 369-376.

- [14] Camus M, Napoleon B, Vienne A et al. Efficacy and safety of endobiliary radiofrequency ablation for the eradication of residual neoplasia after endoscopic papillectomy: a multicenter prospective study. *Gastrointest Endosc* 2018; 88: 511–518.
- [15] Rustagi T, Irani S, Reddy D et al. Radiofrequency ablation for intraductal extension of ampullary neoplasms. *Gastrointest Endosc* 2016; 86: 170-6.
- [16] Tringali A, Matteo M, Orlandini B et al. Radiofrequency ablation for intraductal extension of ampullary adenomatous lesions: proposal for a standardized protocol. *Endosc Int Open* 2021; 09: E749–E755
- [17] Cho SH, Oh D, Song TJ et al. Long-term outcomes of endoscopic intraductal radiofrequency ablation for ampullary adenoma with intraductal extension after endoscopic snare papillectomy. *Gut Liver* 2023; 17: 638-646.
- [18] Nass KJ, Zwager LW, Van Der Vlugt M et al. Novel classification for adverse events in GI endoscopy: the AGREE classification. *Gastrointest Endosc* 2022; 95: 1078-1085.
- [19] Chun JW, Woo SM, Han M, et al. Prolonged patency of fully covered self-expandable metal stents with an externally anchored plastic stent in distal malignant biliary obstruction. *Endoscopy*. 2023;55(6):563-568.

FIGURE 1: IB-RFA procedure



FIGURE 2: Flow chart of included patients

FIGURE 3: Intrabiliary radiofrequency ablation outcomes, adverse events and delayed relapses



TABLE 1: Population characteristics

Number of patients, n (%)	25 (100)
Male, n (%)	14 (56)
Mean age, years (range)	66 (30-87)
FAP history, n (%)	6 (24)
Ampullary specimen size, mm (range)	18.8 (10-40)
Intraductal ingrowth, n (%)	11 (44)
Length, mm (range)	7.7 (2-15)
Visualizing with EUS, n (%)	11 (44)
Visualizing with MRI, n (%)	3 (12)
Complementary endoscopic resection prior to RFA, n (%)	4 (16)

TABLE 2: Histological results

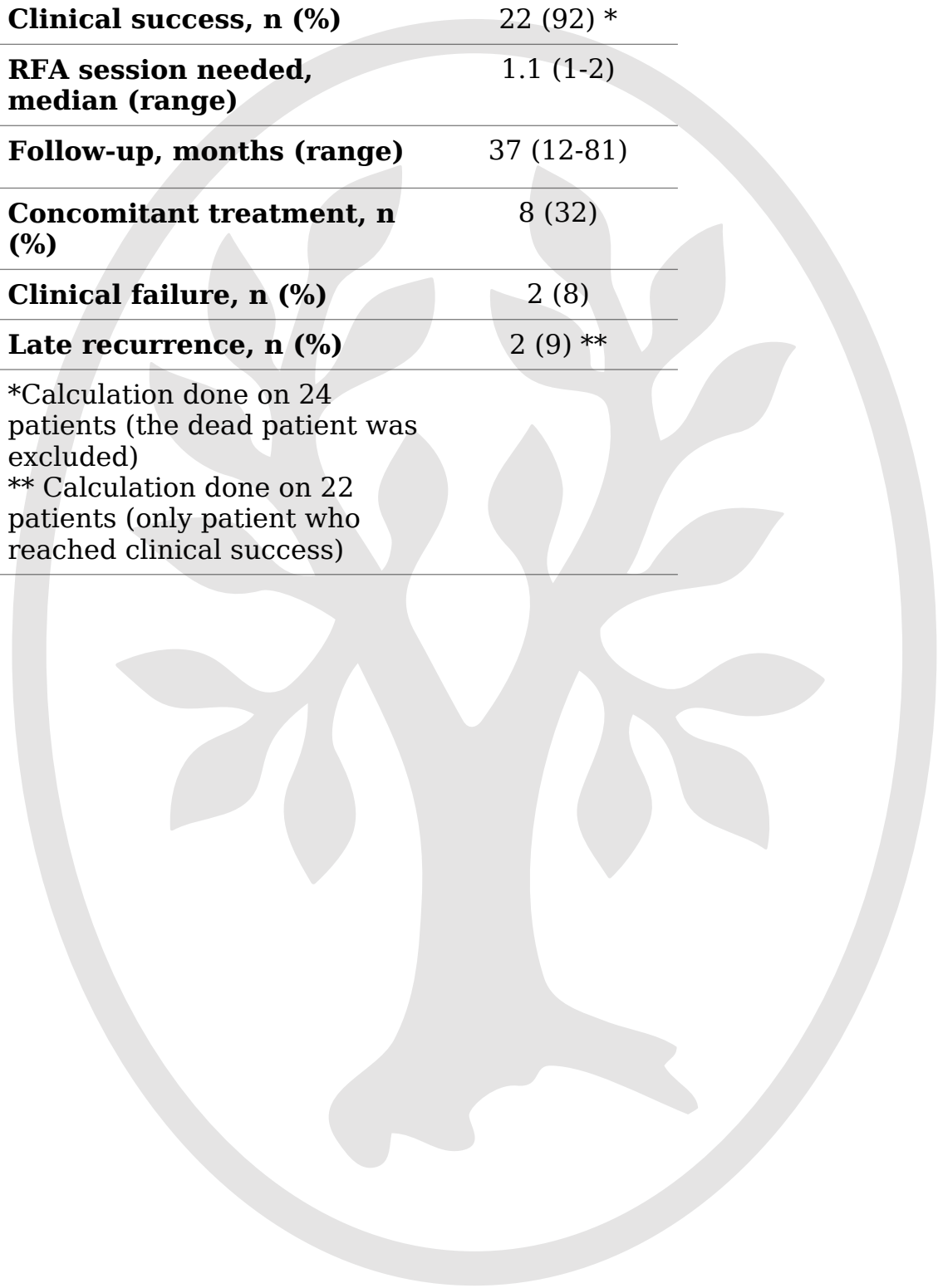
Patient, n (%)	25
Positive margin	(100)
LGD	20 (80)
HGD	7 (28)
In situ Carcinoma	6 (24)
Adenocarcinoma	1 (4)
pT1aR1	1 (4)
G2 NET	1 (4)
R0 with EUS intraductal involvement	4 (16)
Relapse	5 (20)
LGD	5 (20)

LGD: Low grade dysplasia. HGD: high grade dysplasia. NET: Neuroendocrine tumor.

TABLE 3: Adverse events

Patients, n (%)	25 (100)
Adverse events, n (%)	14 (56%)
Morbidity, n (%)	2 (8)
Acute pancreatitis	1 (4)
Bleeding	1 (4)
Mortality, n (%)	1 (4%)
Agree classification, n (%)	3 (12)
A2	1 (4)
A3a	1 (4)
A5	1 (4)
Late complication, n (%)	12 (50) *
Stricture	12 (50)
Managed endoscopically	12 (50)
* Calculation done on 24 patients (the dead patient was excluded)	

TABLE 4: Outcomes of intrabiliary radiofrequency ablation



Patients, n (%)	25 (100)
Clinical success, n (%)	22 (92) *
RFA session needed, median (range)	1.1 (1-2)
Follow-up, months (range)	37 (12-81)
Concomitant treatment, n (%)	8 (32)
Clinical failure, n (%)	2 (8)
Late recurrence, n (%)	2 (9) **

*Calculation done on 24 patients (the dead patient was excluded)

** Calculation done on 22 patients (only patient who reached clinical success)



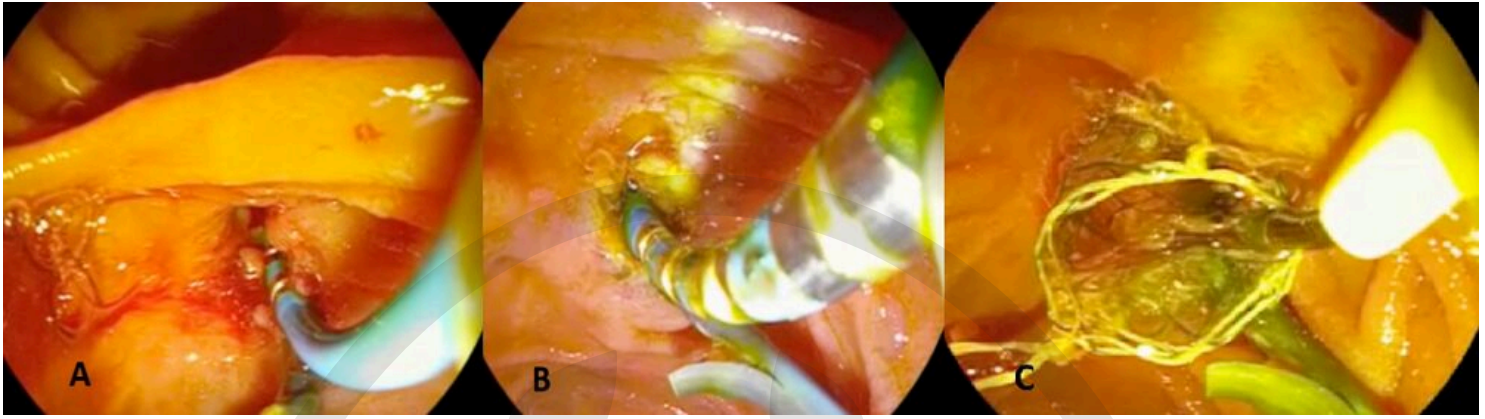

All patient benefited IB-RFA of the lower part of biliary duct in our center reviewed retrospectively from our database

42 patients benefited IB-RFA between October 2015 and October 2022

17 patients excluded:

- 8 follow-up shorter than 12 months
- 4 IB-RFA without EP
- 2 IB-RFA after EP showing adenomyoma
- 2 IB-RFA in patient with non resectable ampullary ADK
- 1 lost to follow-up

25 patients included

20 deep positive margins

- 7 LGD
- 6 HGD
- 1 ISC
- 1 ADK pT1aR1
- 1 G2 NET
- 4 R0 with EUS showing intraductal involvement

5 relapse in LGD

25 patients underwent IB-RFA
and were included

Adverse events rate = 56% (14/25)*

Morbidity rate = 8% : 1 mild pancreatitis, 1 bleeding
Mortality rate = 4% : 1 fatal pancreatitis

Late complications = 50% (n=12/24)
(all strictures type, managed endoscopically)

Clinical success = 92 % (22/24)

Late recurrence = 8.3% (n=2/24)

*One patient experienced bleeding and stricture

