

Metallic stent placement for malignant biliary stenosis through pancreatic duct in pancreaticobiliary maljunction

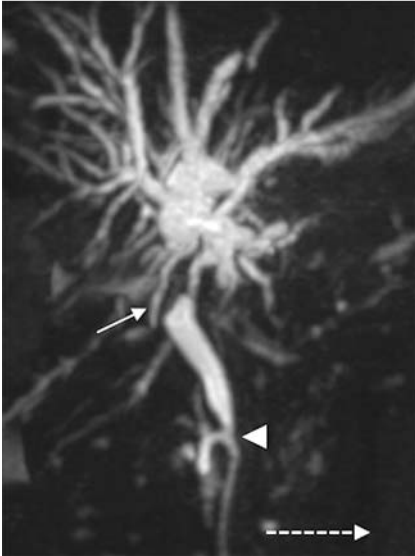

Fig. 1 Pancreaticobiliary maljunction: magnetic resonance cholangiopancreatography (MRCP) showing a short communication duct between the common bile duct and dorsal pancreatic duct (arrowhead) and a hilar biliary stricture (arrow).

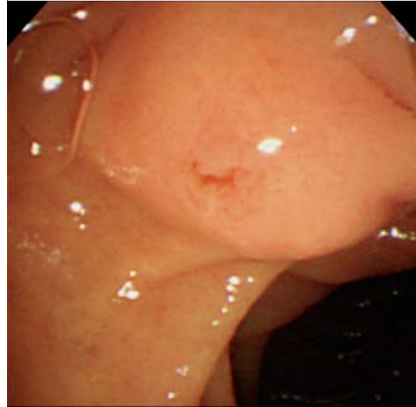

Fig. 2 Endoscopic view of the minor papilla with an opened orifice, relatively large in size.

jaundice. She had a childhood history of pancreatitis, but was otherwise healthy. Enhanced computed tomography (CT) revealed a gallbladder cancer with multiple liver metastases. Magnetic resonance imaging (MRI) showed a hilar biliary obstruction with pancreaticobiliary maljunction (▶ **Fig. 1**). Endoscopic retrograde cholangiopancreatography (ERCP) was performed for biliary drainage prior to chemotherapy. Several attempts at biliary cannulation from the major papilla were unsuccessful, but the dorsal pancreatic duct was easily contrasted using access

through the minor papilla (▶ **Fig. 2**). The X-ray image appeared to show the dorsal pancreatic duct directly connecting with the bile duct, resembling a letter “X.” Bile juice aspirated from the upper bile duct revealed high levels of pancreatic amylase (4750U/L), while cytology of the bile aspirated from the dorsal pancreatic duct demonstrated adenocarcinoma. Despite full contrast injection, the ventral pancreatic duct was not visualized (▶ **Fig. 3**). An uncovered metallic stent was easily placed at the hilar portion of the bile duct via the dorsal pancreatic duct (▶ **Fig. 4**). According to the Komi classification [1], our case was diagnosed as a type IIIc anomaly with an incomplete pancreas divisum, but additionally it was unique regarding the position of the pancreaticobiliary communication, located at the proximal side and extremely close to the dorsal pancreatic duct. The dorsal pancreatic duct was also abnormally situated posteriorly to the common bile duct, suggesting a developmental anomaly such as a rotational anomaly during gestation. These features allowed easy placement of the metallic stent via the dorsal pancreatic duct. Not only is this case a rare variant of pancreaticobiliary maljunction, a PubMed literature survey indicates it is the first in which treatment has been done by placement of a metallic stent via the minor papilla [2–3].

Endoscopy_UCTN_Code_TTT_1AR_2AZ

Competing interests: None



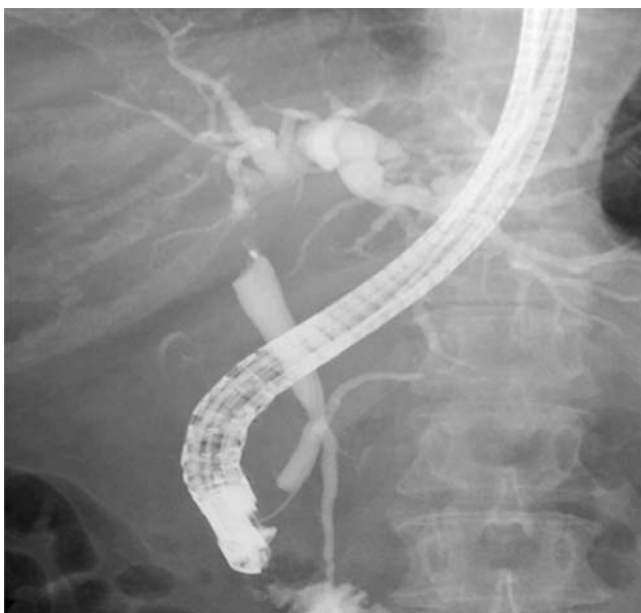

Fig. 3 Cholangiopancreatography showing deep biliary cannulation from the minor papilla and an anomalous junction between the dorsal pancreatic duct and the biliary duct, with contrast being emitted from the major papilla.

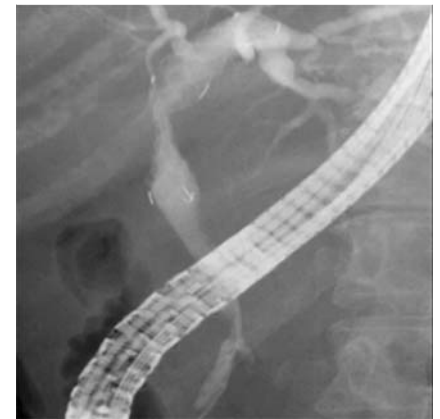

Fig. 4 Successful placement of a metallic stent at the hilar bile duct stricture, via the dorsal pancreatic duct.

Toru Matsui¹, Hiroyuki Matsubayashi¹, Satoshi Hamauchi², Keiko Sasaki³, Masaki Tanaka¹, Hiroyuki Ono¹

¹ Division of Endoscopy, Shizuoka Cancer Center, Suntogun, Shizuoka, Japan

² Division of Gastrointestinal Oncology, Shizuoka Cancer Center, Suntogun, Shizuoka, Japan

³ Division of Pathology, Shizuoka Cancer Center, Suntogun, Shizuoka, Japan

References

- 1 *Komi N, Takehara H, Kunimoto K et al.* Does the type of anomalous arrangement of pancreaticobiliary ducts influence the surgery and prognosis of choledochal cyst? *J Pediatr Surg* 1992; 27: 728–731
- 2 *Oh HC, Do JH, Kim JW et al.* Hepatobiliary and pancreatic: anomalous union of pancreaticobiliary duct accompanying incomplete type of divisum. *J Gastroenterol Hepatol* 2010; 25: 841
- 3 *Zhang Y, Sun W, Zhang F et al.* Pancreaticobiliary maljunction combining with pancreas divisum. Report case. *Exp Ther Med* 2014; 7: 8–10

Bibliography

DOI <http://dx.doi.org/10.1055/s-0034-1391866>
Endoscopy 2015; 47: E143–E144
© Georg Thieme Verlag KG
Stuttgart · New York
ISSN 0013-726X

Corresponding author

Hiroyuki Matsubayashi, MD, PhD
Division of Endoscopy, Shizuoka Cancer Center
1007 Shimonagakubo
Nagaizumi, Suntogun
Shizuoka 411-8777
Japan
Fax: +81-55-989-5222
h.matsubayashi@scchr.jp