



# Immunoexpression of CD34, CD117, and p53 in Hypocellular Bone Marrow Disorders

Pooja Sharma<sup>1</sup> Anshu Palta<sup>1</sup> Anita Tahlan<sup>1</sup> Manveen Kaur<sup>1</sup> Ram Singh<sup>2</sup>

<sup>1</sup>Department of Pathology, Government Medical College and Hospital, Chandigarh, India

<sup>2</sup>Department of Medicine, Government Medical College and Hospital, Chandigarh, India

Address for correspondence Manveen Kaur, MD, Department of Pathology, Government Medical College and hospital, Chandigarh, 160032, India (e-mail: docmanveen@gmail.com).

J Lab Physicians 2022;14:139–143.

## Abstract

**Objectives** Hypocellular bone marrow (BM) disorders comprise heterogeneous entities associated with peripheral cytopenias and decreased production of hematopoietic cells in BM. This study was undertaken to analyze immunohistochemical expression of CD34, CD117, and p53 in morphologically diagnosed patients of hypocellular BM (aplastic anemia [AA], hypocellular myelodysplastic syndrome [h-MDS], and hypocellular acute myeloid leukemia [h-AML]).

**Materials and Methods** BM specimens were obtained from patients presenting with pancytopenia/bicytopenia. On 30 patients diagnosed as hypocellular BM, immunohistochemistry (IHC) for CD34, CD117, and p53 was performed.

**Results** BM cellularity was < 30% in all (100%) patients. Blast count was increased in h-MDS and h-AML. Features of dysplasia were noted in six (20%) patients. Out of these, three patients were diagnosed as h-MDS having bilineage/trilineage dysplasia, and the other three patients were of AA (11.5% patients) displaying only dyserythropoiesis. On IHC, percentage of BM CD34+ cells was increased in h-MDS+ h-AML ( $3.87 \pm 0.86$ ) as compared with AA ( $0.19 \pm 0.15$ ) and controls ( $0.81 \pm 0.21$ ),  $p = 0.01$ . Percentage of BM p53+ cells was also increased in h-MDS+ h-AML ( $2.9 \pm 2.07$ ) as compared with AA and controls, which did not show any p53+ cells,  $p = 0.0$ . No statistically significant difference was observed in the expression of CD117 in h-MDS+ h-AML ( $4.95 \pm 3.40$ ) compared with AA ( $4.49 \pm 1.07$ ),  $p = 0.99$ .

**Conclusion** The study demonstrates the usefulness of CD34 and p53 immunoexpression as an important ancillary method in distinguishing various hypocellular BM disorders, especially h-MDS and AA. However, the role of CD117 remains unclear and needs to be evaluated further by larger studies.

## Keywords

- ▶ aplastic anemia
- ▶ hypocellular marrow
- ▶ myelodysplastic syndrome
- ▶ CD34
- ▶ CD117
- ▶ p53

## Introduction

Hypocellular BM is defined as bone marrow cellularity less than 30% in patients 60 years or younger and less than 20% in patients over 60 years.<sup>1</sup> Common hematopoietic disorders

that result in a hypocellular BM include aplastic anemia (AA), hypocellular myelodysplastic syndrome (h-MDS), hypocellular acute myeloid leukemia (h-AML), and paroxysmal nocturnal hemoglobinuria (PNH).<sup>1,2</sup> These diseases have a distinct underlying pathophysiology but are indistinguishable

published online  
July 9, 2021

DOI <https://doi.org/10.1055/s-0041-1732491>.  
ISSN 0974-2727.

© 2021. The Indian Association of Laboratory Physicians. All rights reserved.

This is an open access article published by Thieme under the terms of the Creative Commons Attribution-NonDerivative-NonCommercial-License, permitting copying and reproduction so long as the original work is given appropriate credit. Contents may not be used for commercial purposes, or adapted, remixed, transformed or built upon. (<https://creativecommons.org/licenses/by-nc-nd/4.0/>)

Thieme Medical and Scientific Publishers Pvt. Ltd., A-12, 2nd Floor, Sector 2, Noida-201301 UP, India

clinically as well as pathologically, especially in the early stages.<sup>3,4</sup> Differentiating between these disorders, particularly between AA and h-MDS, is a challenging task. The prognosis and treatment of these diseases are different.<sup>2</sup> The annual incidence of AA in India and other Asian countries is as high as 6 to 8 per million population.<sup>5</sup> There is a biphasic distribution with the first peak at 10 to 25 years and the second over 60 years. No significant difference has been observed in the incidence between males and females.<sup>6-9</sup> About one-third of the patients with AA may have a small PNH clone at diagnosis.<sup>10</sup> The incidence of h-MDS in India is not known.<sup>11</sup> Hypocellular MDS typically occurs in elderly people, after 60 years of age and children are least affected.<sup>12,13</sup>

Establishment of correct diagnosis in a patient of hypocellular BM is of utmost importance for institution of appropriate therapy. A few studies in the Western literature have determined the usefulness of immunohistochemical markers for differentiation of hypoplastic MDS from AA. Such studies evaluated expression of CD34, p53, TNF, RAB20, GFI1, and CD117.<sup>14-16</sup> However, discordant results were obtained in most of these studies. In Indian literature, the expression of immunohistochemical markers in hypocellular BM disorders has not been documented. Therefore, the present study was aimed to analyze the immunoexpression of CD34, CD117, and p53 in hypocellular BM disorders.

## Materials and Methods

This was a prospective study conducted on 30 consecutive patients presenting with pancytopenia/bicytopenia and having hypocellular BM according to age. Written consent was obtained from all patients included in this study. The study was conducted on ethical guidelines for biomedical research on human subjects as given in the "Declaration of Helsinki" and by Central Ethics Committee on Human Research (CECHR) of the Indian Council of Medical Research (ICMR), New Delhi.

The study included patients having pancytopenia/bicytopenia as per diagnostic criteria: absolute neutrophil count (ANC)  $< 1.8 \times 10^9/L$ , platelet count  $< 100 \times 10^9/L$ , and hemoglobin (Hb)  $< 10$  g/L with hematocrit  $< 38\%$ . Other inclusion criteria were corrected reticulocyte count  $< 1\%$  and hypocellular BM. Known cases of malignancy, including leukemia receiving chemotherapy or radiotherapy and known cases of AA and h-MDS on treatment, were excluded from the study.

### Complete Blood Count

Complete blood count (CBC) was performed on automated hematology cell coulter, 6-part differential Transasia Sysmex XN1000 using 2 mL fresh ethylene diamine tetra acetic acid blood sample and included Hb, total leucocyte count (TLC), differential leucocyte count, platelets, reticulocyte count, and red cell indices.<sup>17</sup> Anemia and thrombocytopenia were graded according to World Health Organization (WHO) criteria.<sup>18,19</sup> ANC was used to classify the patients into different categories of AA.

### Bone Marrow Examination

Bilateral BM aspiration combined with bilateral trephine biopsies was done and imprints of trephine biopsies were taken. Aspiration and trephine biopsy imprint smears in each case were stained with May Grunwald-Giemsa stain. The morphological features assessed included presence of significant bilineage or trilineage dysplasia, increased number or clustering of megakaryocytes, reticulin fibrosis, blast count, and ring sideroblasts.<sup>13,20</sup> The absence of blasts and lack of dysplasia particularly of the megakaryocytic lineage supported the diagnosis of AA.<sup>2</sup>

### Immunohistochemical Analysis

Additional sections of trephine biopsies were obtained on lysinated slides and immunohistochemistry (IHC) was performed by standard staining protocol using CD34, p53, and CD117 antibodies.<sup>21</sup> (CD34- monoclonal mouse antibody, QB End 10; CD117- rabbit monoclonal antibody; p53- mouse monoclonal antibody, DO7). To examine their expression, sections were treated with citrate buffer (pH 6.0) in a pressure cooker to allow antigen retrieval. Then sections were incubated with primary antibodies CD34, CD117, and p53 in a moist chamber. Sections were then covered with secondary antibody for 30 minutes and then washed with tris buffer. Chromogen (3,3-diaminobenzidine) was added onto slides to detect immunoreactivity.

Positive controls were included in each run of the immunostaining. CD34 positive endothelial cells were used as an internal control for CD34. Tissue sections from known case of gastrointestinal stromal tumors and lymphoma were used as positive control for CD117 and p53, respectively. Ten controls (known case of lymphoma without BM infiltration) were included in the study. IHC for CD34, CD117, and p53 was performed on their trephine biopsies to establish the normal values, as shown below:

- CD34: 0.6–1.2%
- p53: 0%
- CD117: 0.5–1.4%

CD34 expression was assessed based on the percentage of BM nucleated cells showing membranous and/or cytoplasmic positivity for anti-CD34 antibody. The total number of CD34 positive cells were counted under  $1,000\times$  magnification, the average CD34 cell count per 500 BM nucleated cells was calculated and the results were interpreted as percentage and mean  $\pm$  SD (standard deviation).

p53 positive cells were identified as any cell with clear and unequivocal nuclear staining. Immunohistochemical expression of p53 was quantified as percentage of p53 positive cells per 500 BM nucleated cells as follows: 0%: negative,  $< 5\%$ : weak expression, 5 to 30%: moderate expression, and  $> 30\%$ —strong expression. CD117 positive cells show membranous positivity for anti-CD117. It was quantified in as percentage of CD117 positive cells per 500 BM nucleated cells.

To detect PNH clones in AA, additional tests were performed such as leukocyte alkaline phosphatase (LAP) score, and PNH gel card test.

### Statistical Analysis

The distribution of the measurable data was tested for its normality using Kolmogorov–Smirnov test and data was presented with descriptive statistics, that is, mean  $\pm$  SD. The normally distributed data in patients and controls was compared using analysis of variance test. The association of the categorical/classified data with all the diagnosis was calculated using chi-squared test and data presented as percentage form. A *p*-value of  $< 0.05$  was considered statistically significant.

### Results

Out of the 30 patients of hypocellular BM included in this study, 26 had AA, 3 had hypocellular MDS, and 1 had h-AML. The age of patients ranged from 5 to 72 years with the peak in the second decade of life. In AA, age of patients ranged from 5 to 68 years (mean age:  $23.73 \pm 3.1$ ), while in h-MDS age ranged from 13 to 70 years (mean age:  $51.75 \pm 13.6$ ). There was a single patient diagnosed as h-AML who was 72 years old. Out of 30 patients, 21 were males and 9 were females, with a male to female ratio of 2.3:1. Among the 26 patients with AA, 18 were males and 8 were females, whereas out of 3 patients of h-MDS, 2 were males and 1 was female. One patient diagnosed as h-AML was male.

Hb ranged from 2.6 to 9.5 gm/dL with the mean Hb  $6.2 \pm 1.8$  gm/dL. Majority of the patients (80%) had severe anemia and six (20%) had moderate anemia. TLC ranged from 1.1 to  $7.1 \times 10^9/L$ . Out of 26 AA patients, 5 (19.2%) had ANC less than  $200/\mu L$ . In h-MDS and h-AML, ANC was in the normal range. Platelet count ranged from  $1 \times 10^9$  to  $53 \times 10/L$ . Corrected reticulocyte count was  $< 1\%$  in all (100%) patients (**Table 1**). Most patients (69.2%) of AA belonged to the severe category, followed by very severe AA (19.2%). Out of 26 patients with AA, LAP score was increased in 19 patients (73.1%), 6 (23.1%) patients showed normal range (40–150) of LAP score, while 1 (3.8%) patient showed decreased LAP score in which PNH test was positive on the PNH gel card. All patients of h-MDS and h-AML had LAP score within the normal range.

All the patients had BM cellularity of less than 30% on BM aspiration and trephine biopsy. BM cellularity was in the range of 5 to 30% in AA, 10 to 30% in h-MDS, and 20% in h-AML. One (3.8%) patient was diagnosed with Fanconi anemia (FA) in the present study. PNH gel card test was performed on

20 patients of AA as 6 patients did not turn up for the test. The test was positive only in 1 (5%) patient of AA. Mean blast count in AA and in h-MDS was 0.9 and 7.3%, respectively, while in h-AML, blast count was 36%. Out of 30 patients, features of dysplasia were noted in 6 (20%). All the three patients (100%) of h-MDS exhibited bilineage/trilineage dysplasia, while only three patients (11.5%) of AA showed mild dyserythropoiesis (12–17%). Reticulin was increased only in 2 (6.6%) patients and both were diagnosed as h-MDS.

Immunoexpression of CD34 was decreased in 25 (96.2%) patients of AA; however, one (3.8%) patient of AA showed normal expression. The percentage of CD34 cell count was increased in h-AML and in all three (100%) patients of h-MDS (**Fig. 1**). All patients (100%) of AA showed increased expression of CD117. Out of three patients of h-MDS, two (66.7%) had increased expression, and one (33.3%) had decreased expression of CD117. One patient diagnosed as h-AML showed increased percentage of CD117 positive cells as compared with controls (**Fig. 2**).

p53 positivity was observed in h-AML and in all three patients (100%) of h-MDS. In h-MDS and h-AML, expression of p53 ranged from 1.0 to 6.0% (**Fig. 3**). Out of 26 patients of AA, one (3.8%) diagnosed as FA showed increased expression of p53 (2.9%), a disease that is associated with increased genomic instability.

In the combined group of h-MDS+ h-AML, percentage of BM CD34+ cells was increased ( $3.87 \pm 0.86$ ) as compared with AA ( $0.19 \pm 0.15$ ) and controls ( $0.81 \pm 0.21$ ), the difference being statistically significant ( $p = 0.01$ ). Percentage of BM p53+ cells was also significantly increased in h-MDS+ h-AML ( $2.9 \pm 2.07$ ) as compared with AA and controls, which did not show any p53+ cells,  $p = 0.0$ . No statistically significant difference was observed in the expression of CD117 in h-MDS+ h-AML ( $4.95 \pm 3.40$ ) compared with AA ( $4.49 \pm 1.07$ ),  $p = 0.99$  (**Table 2**).

### Discussion

The appropriate classification of hypocellular BM disorders in patients is a challenging task due to the lack of clear cut diagnostic criteria, a fact that is responsible for serious diagnostic inconsistencies.<sup>15</sup> The exact etiopathogenesis of hypocellular marrow remains elusive; however, it is multifactorial encompassing various factors like genetic predisposition, immune mechanisms, radiation, infections, and

**Table 1** Comparison of hematologic findings between AA, h-MDS, and h-AML patients

Parameters	h-MDS+ h-AML (n = 4)	AA (n = 26)	p-Value
Hb (gm/dL)	$5.650 \pm 3.024$	$6.338 \pm 1.624$	0.68
RBC ( $\times 10^{12}$ )	$2.010 \pm 1.1097$	$2.078 \pm 0.5823$	0.91
TLC ( $\times 10^9$ )	$2.950 \pm 0.30$	$2.74 \pm 1.22$	0.73
Platelet count ( $\times 10^9$ )	$26.50 \pm 18.41$	$12.57 \pm 12.81$	0.06
Retic (%)	$0.263 \pm 0.1887$	$0.263 \pm 0.2969$	0.99

Abbreviations: AA, aplastic anemia; h-AML, hypocellular acute myeloid leukemia; h-MDS, hypocellular myelodysplastic syndrome; RBC, red blood cell; TLC, total leucocyte count.



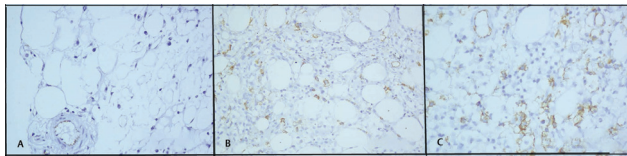

**Fig. 1** CD34 immunoexpression in hypocellular bone marrow disorders. (A) Decreased CD34 expression in a patient of aplastic anemia. Internal control—endothelial cells ( $\times 400$ ). (B) Increased CD34 expression in a patient of hypocellular myelodysplastic syndrome. ( $\times 400$ ). (C) Increased expression of CD34 in hypocellular acute myeloid leukemia ( $\times 400$ ).



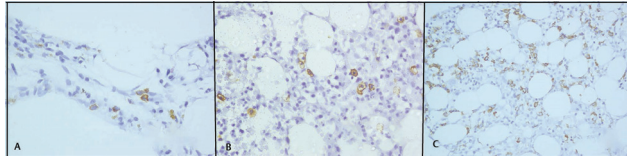

**Fig. 2** CD117 immunoexpression in hypocellular bone marrow disorders. (A) Increased CD117 expression in a patient of aplastic anemia. ( $\times 400$ ). (B) Increased CD117 expression in a patient of hypocellular myelodysplastic syndrome ( $\times 400$ ). (C) Increased expression of CD117 in hypocellular acute myeloid leukemia ( $\times 400$ ).



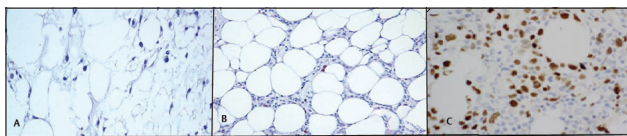

**Fig. 3** Immunoexpression of p53 in various hypocellular bone marrow disorders. (A) Decreased p53 expression in a patient of aplastic anemia. ( $\times 400$ ). (B) Increased p53 expression in a patient of hypocellular myelodysplastic syndrome ( $\times 400$ ). (C) Increased expression of p53 in hypocellular acute myeloid leukemia ( $\times 400$ ).

idiopathic.<sup>22–24</sup> The distinction between AA and h-MDS is clinically relevant because the treatment of both these diseases is different and the risk of progression to acute leukemia is much greater in h-MDS in contrast to AA. The distinction from AA is even more important in patients of h-AML because the latter require appropriate treatment for acute leukemia. Early diagnosis is the best intervention for improving survival and quality of life.<sup>15,25</sup> Such a distinction is ensured by morphological assessment complemented by immunohistochemical and cytogenetic studies.<sup>1,14–16</sup>

The morphological differences may be subtle and identification of blasts in tissue sections may be compromised due to technical errors such as excessive thickness of paraffin sections or suboptimal morphology, resulting from improper fixation. Also, other immature cells like proerythroblasts or subset of lymphoid cells may be mistaken for blasts by

morphology. Therefore, in this study, we have tried to demonstrate the role of CD34, CD117, and p53 immunoexpression as an additional assistance in the identification of blasts and abnormal localization of immature precursors to facilitate the distinction between AA, h-MDS, and h-AML.

CD34<sup>+</sup> hematopoietic progenitors are central to the pathogenesis of both MDS and AA. CD34 expression is significantly decreased in AA BM because CD34<sup>+</sup> cells are the targets of autoimmune destruction. In contrast, CD34<sup>+</sup> cells appear to be the cells from which MDS originate, and thus may be increased as a result of neoplastic clonal expansion.<sup>15</sup> We found that the percentage of CD34 cell count was increased in all patients of h-MDS and h-AML; however, expression of CD34 was decreased in patients of AA. Our observations are in agreement with the published literature.<sup>1,15,16</sup> CD34 immunostaining also enables the detection of angiogenesis by highlighting the endothelial cells. In AA, angiogenesis is defective that may lead to BM aplasia; however, angiogenesis is significantly increased in MDS.<sup>14</sup>

p53 is a tumor suppressor gene located on the short arm of chromosome 17. The products of this gene play two roles in DNA damaged cells, that is, proliferation arrest and apoptosis induction. The mutant p53 has a prolonged half-life that plays a permissive role in the proliferation of cells with damaged DNA and is detectable by IHC on tissue sections. In contrast, wild-type p53 cannot be detected because it has a short half-life. In the present study, the percentage of p53 positive cells was significantly higher in h-MDS and h-AML as compared with controls and AA. One patient diagnosed as FA showed increased expression of p53. The findings were in congruence with the existing literature.<sup>14,26</sup>

In the current study, there were no statistically significant differences in the percentage of CD117 positive cells between AA and h-MDS+ h-AML. There are controversial studies in literature regarding the expression of CD117 in hypocellular BM disorders. Bennett and Orazi reported that CD117 was useful for the assessment of presence of ALIP in h-MDS and h-AML in conjunction with CD34.<sup>1</sup> A study conducted by Huss et al and Shao et al demonstrated an increased expression of CD117 in AA compared with h-MDS and controls.<sup>27</sup> The pathogenesis of expression of CD117 in AA and h-MDS is not clear. However, its expression in MDS is associated with poor survival as well as higher risk of progression to AML.<sup>28</sup>

## Conclusion

In conclusion, CD34 and p53 immunoexpression might be used as an ancillary method in distinguishing various hypocellular BM disorders especially h-MDS and AA. However,

**Table 2** Comparison of immunohistochemical expression of CD34, p53, and CD117 between h-MDS+ h-AML and AA

Immunohistochemical marker	h-MDS+ h-AML (n = 4)	AA (n = 26)	p-Value
CD34	3.87 $\pm$ 0.86	0.19 $\pm$ 0.15	0.01
p53	2.9 $\pm$ 2.07	0 $\pm$ 0	0.00
CD117	4.95 $\pm$ 3.40	4.49 $\pm$ 1.07	0.99

Abbreviations: AA, aplastic anemia; h-AML, hypocellular acute myeloid leukemia; h-MDS, hypocellular myelodysplastic syndrome.



role of CD117 remains unclear and needs to be further evaluated by larger studies.

#### Conflict of Interest

None.

#### References

- Bennett JM, Orazi A. Diagnostic criteria to distinguish hypocellular acute myeloid leukemia from hypocellular myelodysplastic syndromes and aplastic anemia: recommendations for a standardized approach. *Haematologica* 2009;94(02):264–268
- Rovó A, Tichelli A, Dufour CSAA-WP EBMT. Diagnosis of acquired aplastic anemia. *Bone Marrow Transplant* 2013;48(02):162–167
- DeZern AE, Sekeres MA. The challenging world of cytopenias: distinguishing myelodysplastic syndromes from other disorders of marrow failure. *Oncologist* 2014;19(07):735–745
- Marsh JW, Young NS. Acquired aplastic anaemia. In: Hoffbrand AV, Catovsky A, Tuddenham EGD, Green AR, eds. *Hoffbrand. 6th edition West Sussex, UK: Wiley Blackwell; 2011:206–224*
- Melinkeri SR. Epidemiology, pathogenesis and diagnosis of aplastic anaemia. *J Assoc Physicians India* 2015;63(3, Suppl)8–12
- Issaragrisil S, Kaufman DW, Anderson T et al. The epidemiology of aplastic anemia in Thailand. *Blood* 2006;107(04):1299–1307
- Young NS, Kaufman DW. The epidemiology of acquired aplastic anemia. *Haematologica* 2008;93(04):489–492
- Marsh JC, Ball SE, Cavenagh J et al. British Committee for Standards in Haematology. Guidelines for the diagnosis and management of aplastic anaemia. *Br J Haematol* 2009;147(01):43–70
- Montané E, Ibáñez L, Vidal X, et al. Catalan Group for Study of Agranulocytosis and Aplastic Anemia. Epidemiology of aplastic anemia: a prospective multicenter study. *Haematologica* 2008;93(04):518–523
- Raghupathy R, Derman O. Response of paroxysmal nocturnal hemoglobinuria clone with aplastic anemia to rituximab. *Case Rep Hematol* 2012;2012:106182
- Sekeres MA. Myelodysplastic syndromes: it is all in the genes. *J Clin Oncol* 2012;30(08):774–776
- Ma X, Does M, Raza A, Mayne ST. Myelodysplastic syndromes: incidence and survival in the United States. *Cancer* 2007;109(08):1536–1542
- Manero GG. The myelodysplastic syndromes. In: Greer JP, Forester J, Rodgers GM, Paraskevas F, Glader B, Arber DA, eds. *Wintrobe's Clinical Haematology. 13th edition Philadelphia: Lippincott Williams and Wilkins; 2014:1673–1687*
- Cha CH, Park CJ, Chi H et al. CD34 and p53 immunohistochemical stains differentiate hypocellular myelodysplastic syndrome from aplastic anaemia and a CD34 immunochemical stain provides useful survival information for hypoplastic myelodysplastic syndrome. *Ann Lab Med* 2014;34:42632
- Matsui WH, Brodsky RA, Smith BD, Borowitz MJ, Jones RJ. Quantitative analysis of bone marrow CD34 cells in aplastic anemia and hypoplastic myelodysplastic syndromes. *Leukemia* 2006;20(03):458–462
- Huh HJ, Chae SL, Lee M et al. CD34, RAB20, PU.1 and GF11 mRNA expression in MDS. *Int J Lab Hematol* 2009;31:344–351
- Briggs C, Bain BJ. Basic haematological techniques. In: Bain BJ, Bates I, Laffar MA, Lewis SM, eds. *Dacie and Lewis Practical Haematology. 11th edition London: Elsevier; 2012:23–56*
- Hemoglobin concentration for diagnosis of anemia and assessment of severity. Geneva, World Health Organization, 2011. Available at: <http://www.who.int/vmnis/indicators/hemoglobin.pdf>. Accessed June 15, 2021
- Sekhon SS, Roy V. Thrombocytopenia in adults: a practical approach to evaluation and management. *South Med J* 2006;99(05):491–498, quiz 499–500, 533
- Hasserjian RP, Orazi A, Brunning RD, et al. Myelodysplastic syndromes overview. In: Swerdlow SH, Campo E, Harris NL, Jaffe ES, Pileri SA, Stein H, eds. *WHO Classification of Tumors of Hematopoietic and Lymphoid Tissues. 4th edition Lyon: France; 2017:98–117*
- Jackson P, Blythe D. Immunohistochemical techniques. In: Bancroft J, Layton C, Suvarna SK, eds. *Theory and Practice of Histological Techniques. 7th edition Philadelphia: Elsevier; 2012:381–426*
- Brodsky RA. Acquired aplastic anaemia. In: Greer JP, Forester J, Rodgers GM, Paraskevas F, Glader B, Arber DA, eds. *Wintrobe's Clinical Haematology. 12th edition Philadelphia: Lippincott Williams and Wilkins; 2009:1185–1195*
- Young NS, Colado RT, Scheinberg P. Current concepts in the pathophysiology and treatment of aplastic anemia. *Blood* 2006;108(08):2509–2519
- Calado RT. Immunologic aspects of hypoplastic myelodysplastic syndrome. *Semin Oncol* 2011;38(05):667–672
- Niemeyer CM, Baumann I. Classification of childhood aplastic anemia and myelodysplastic syndrome. *Hematology (Am Soc Hematol Educ Program)* 2011;2011:84–89
- Mahapatra M, Singh PK, Agarwal M, et al. Epidemiology, clinico-haematological profile and management of aplastic anaemia: AIIMS experience. *J Assoc Physicians India* 2015;63(3, Suppl) 30–35
- Shao Z, Chen G, Zhang H. [Expression of c-kit receptor on the hemopoietic stem/precursor cells of aplastic anemia patients]. *Zhonghua Xue Ye Xue Za Zhi* 1999;20(10):532–534
- Tavil B, Cetin M, Tuncer M. CD34/CD117 positivity in assessment of prognosis in children with myelodysplastic syndrome. *Leuk Res* 2006;30(02):222–224