

Endoscopic ultrasound-guided tissue sampling of small subepithelial tumors of the upper gastrointestinal tract with a 22-gauge core biopsy needle



Authors

Christoph Schlag¹, Christoph Menzel¹, Manuela Götzberger², Simon Nennstiel¹, Peter Klare¹, Stefan Wagenpfeil³, Roland M. Schmid¹, Gregor Weirich^{4,*}, Stefan von Delius^{1,*}

Institutions

- 1 II. Medizinische Klinik, Klinikum rechts der Isar, Technische Universität München, Munich, Germany
- 2 Gastroenterologie, Klinikum Freising, Akademisches Lehrkrankenhaus der Technischen Universität München, Freising, Germany
- 3 Institut für Medizinische Biometrie, Epidemiologie und Medizinische Informatik, Universität des Saarlandes, Campus Homburg, Homburg, Germany
- 4 Institut für Allgemeine Pathologie und Pathologische Anatomie, Technische Universität München, Munich, Germany

submitted 18.5.2016

accepted after revision 13.9.2016

Bibliography

DOI <http://dx.doi.org/10.1055/s-0042-119948> |
 Endoscopy International Open 2017; 05: E165–E171
 © Georg Thieme Verlag KG Stuttgart · New York
 ISSN 2364-3722

Corresponding author

PD Dr. med. Christoph Schlag, II. Medizinische Klinik und Poliklinik, Klinikum rechts der Isar der Technischen Universität München, Ismaninger Straße 22, 81675 München, Germany
 Fax: 089-4140-4871
Christoph.Schlag@mri.tum.de

ABSTRACT

Background and study aims The optimal approach to small subepithelial tumors (SETs) of the upper gastrointestinal tract remains inconclusive. The aim of this study was to evaluate endoscopic ultrasound-guided fine needle biopsy (EUS-FNB) for less invasive tissue sampling of small SETs of the upper gastrointestinal tract.

Patients and methods In this prospective observational study patients with small (≤ 3 cm) SETs of the upper gastrointestinal tract were eligible and underwent EUS-FNB with a 22-gauge core biopsy needle. The main outcome measure was the diagnostic yield. The number of obtained core biopsies was also assessed.

Results Twenty patients were included. The mean SET size was 16 mm (range 10–27 mm). EUS-FNB was technically feasible in all cases and no complications were observed. The diagnostic yield was 75%. Core biopsy specimens were obtained in only 25% of cases.

Conclusion EUS-FNB with a 22-gauge core biopsy needle of small SETs can achieve a definite diagnosis in the majority of cases. However, because core samples cannot regularly be obtained, EUS-FNB seems not to be convincingly superior to standard EUS-FNA in this setting

Introduction

Subepithelial tumors (SETs) of the upper gastrointestinal tract are mostly detected incidentally during upper gastrointestinal endoscopy with an estimated prevalence of 0.4% [1]. They include broad differential diagnoses of benign as well as potentially and overtly malignant lesions. Endoscopic ultrasound (EUS) is the best imaging modality for further evaluation of SETs. However, it does not allow definite discrimination of benign from malignant lesions [2, 3]. As larger SETs (>3 cm) should rather primarily be resected due to their higher malignant potential, the optimal approach to smaller lesions (≤ 3 cm) remains inconclusive [4]. On one hand, due to their lower malignant potential, surveillance of small SETs by periodic EUS examinations seems reasonable but might be a strain for many patients and still carries the risk of delayed diagnosis of poten-

tial malignancy. On the other hand, endoscopic or surgical resection of small lesions might be an overtreatment in case of truly benign findings. Thus, obtaining histopathologic diagnosis of small lesions by less invasive tissue sampling such as EUS-guided fine-needle aspiration (EUS-FNA) seems a reasonable approach. However, EUS-FNA of SETs might often be limited by insufficient amount and quality of specimen obtained [5]. Recently, a core biopsy needle with a reverse bevel has been developed to overcome such limitations [6], but so far this needle has been rarely assessed for tissue sampling of SETs. Moreover, only limited data are available, which focused on EUS-guided tissue sampling on particular small SETs. Thus, we evaluated EUS-guided fine-needle biopsy (EUS-FNB) with a 22-gauge core biopsy needle of small SETs of the upper gastrointestinal tract.

* equally contributed

Patients and methods

Study population

In this prospective study consecutive patients who presented with suspected small SETs of the upper gastrointestinal tract were enrolled. To be included in the study patients had to be age ≥ 18 years and had to give written informed consent. SETs, which were defined as a circumscribed mass in continuity with the gastrointestinal wall located under the epithelial layer, were supposed to have maximum size of 3 cm and not to be classified truly benign (such as homogenous hyperechoic lipoma or homogenous anechoic cyst) as determined by EUS. Exclusion criteria were refusal to provide informed consent, pregnancy, and general contraindications for EUS-FNB such as platelet count under 50 000, prothrombin time under 50% or double anti-platelet medication. The study protocol was approved by the local ethics committee and registered at ClinicalTrials.gov (Identifier: NCT01726010).

Study procedure

All procedures were performed with the patients under procedural sedation placed in the left lateral decubitus position. EUS were performed by one highly experienced endosonographer (S.D.) using a radial scanning echoendoscope (Pentax EG-3670URK, Hamburg, Germany). All lesions were characterized by size, suspected origin layer, and echotexture. Based on these findings a suspected prior EUS-FNB diagnosis was made. An additional linear array echoendoscope (Pentax EG-3870UTK, Hamburg, Germany) was used in case of EUS-FNB. EUS-FNB was carried out with a disposable 22-gauge core biopsy needle (EchoTip ProCore, Wilson-Cook Medical, Winston-Salem, NA, USA): After endosonographically visualisation of the targeted lesion the needle was inserted into the tumor under endosonographic guidance. Once the needle was within the lesion the stylet was removed and suction was applied using a 10-mL syringe while moving the needle back and forth within the lesion for at least 5 times. Finally suction was released and the needle was withdrawn from the lesion. After the procedure the patients were hospitalized for 1 night and monitored for possible post-procedural complications such as abdominal pain, infection, bleeding or other symptoms.

Cytohystological assessment

To produce a smear for cytologic evaluation a single drop of the aspirated material was transferred to glass slides by using the stylet and the rest of the material was placed in 50% ethanol for further cell block processing by flushing the needle with Ringer's solution. For most of the procedures rapid on-site cytologic examination (ROSE) was carried out. In these cases the slides were stained with a quick panoptic stain (Hemacolor, Merck Millipore, Darmstadt, Germany) and assessed immediately under the microscope (Olympus CX31, Hamburg, Germany) by one experienced cytopathologist (G.W.) The procedure was terminated when the cytopathologist verified that an adequate sample could have been obtained. Otherwise the procedure was repeated with a maximum number of five needle passes.

If the cytopathologist was not present on site, 3 passes were routinely performed and the air-dried slides and cell block material were sent to the cytopathology department for further analyses. The obtained material was assessed for further morphologic (HE stained) and if feasible and indicated for immunohistochemical analysis. Primary antibodies used were CD117, CD-34, DOC-1, Desmin and S-100, Synaptophysin, Pancytokeratin and MIB-1. A peroxidase conjugate secondary antibody visualized primary antibody reactions.

Outcome measures

The primary outcome measure was the diagnostic yield of EUS-FNB defined as the proportion of patients in whom a definite tissue diagnosis could be obtained. In addition, technical feasibility and possible complications of the procedure, examiner's satisfaction with handling, and visualization of the needle (rated on a numeric rating scale from 1–10) and number of core biopsies were assessed.

Statistical analysis

For quantitative data mean, standard deviation and ranges are presented. Qualitative data are expressed in absolute and relative frequencies. Microsoft Excel (Microsoft Cooperation, Redmond, WA, USA) was used for data handling.

Sample size estimation

In our study we estimated that EUS-FNB of small SETs would reach a diagnostic yield of 80%. Thus we ended up with a sample size of $n=20$ considering the following calculation: When the sample size is 20, a 2-sided 95% confidence interval for a single proportion will extend 17.5% from the observed proportion for an expected proportion of 80%. In addition, a 1-group χ^2 test with a 0.05 2-sided significance level will have 80% power to detect the difference between the Null hypothesis proportion of 50% and the alternative proportion of 80% when the sample size is 20. Sample size calculation was done by nQuery, version 7.0 (Statistical Solutions, Cork, Ireland).

Follow up

Follow up after EUS-FNB was carried out as follows: In case of suspected or potential malignancy (except metastasis), in case of non-diagnostic material and in case of symptoms endoscopic or surgical resection of the SET was recommended. In case of a benign tissue diagnosis or in case of metastasis no resection was recommended and EUS follow up after 6 months was carried out.

Results

During the study period between September 2012 and December 2014 50 patients with suspected $SET \leq 3$ cm were screened for study eligibility. Twelve of these patients were excluded because EUS revealed impression on the outer gastric wall instead of a truly SET. Of the remaining 38 patients with EUS-proven SETs, 8 patients were excluded because EUS detected truly benign lesions (lipoma, $n=7$; cyst, $n=1$) and in 2 patients SETs were measured >3 cm. Eight patients refused to participate in

the study. Finally, 20 patients fulfilled all of the inclusion and none of the exclusion criteria (► Fig. 1).

The mean age of the 20 participants (female, n = 11; male, n = 9) was 58.4 ± 15.0 years (range 29 – 78 years). The mean tumor size was 16.0 ± 5.0 mm (range: 10 – 27 mm). SETs were located in the esophagus (n = 3), stomach (n = 14) and duodenum (n = 3), respectively. Nine tumors were supposed to have originated in the submucosa (third layer) and 11 in the muscularis propria (fourth layer). The characteristics of the 20 SETs are summarized in ► Table 1.

The mean number of EUS-FNB passes were 2.6 ± 1.2 (range 1 – 5). Neither technical failure nor complications were observed in any case. Examiner's satisfaction with handling and visualization of the needle was 6.5 ± 3.3 points (range 1 – 10 points) and 6.5 ± 3.7 points (range 1 – 10 points), respectively.

EUS-FNB provided a definite diagnosis in 15/20 cases (n = 4: leiomyoma; n = 3: lipoma; n = 2: cyst; n = 2: metastasis of squamous cell carcinoma [SCC]; n = 1: gastrointestinal stromal tumor [GIST]; n = 1: neuroendocrine tumor [NET]; n = 1: ectopic pancreas; n = 1: inflammatory fibroid polyp [IFP]), resulting in a diagnostic yield of 75%. Core biopsies were obtained in only 5/20 cases (25%) (► Fig. 2, ► Fig. 3 and ► Table 2).

Immunohistochemical staining was needed for a definite diagnosis in 7/15 (47%) cases whereas in 8/15 (53%) cases a definite diagnosis could be made without immunohistochemistry.

There was no difference in diagnostic yield whether ROSE was available or not. However, a lower number of needle passages were needed with ROSE (2.3 ± 1.4) versus without ROSE ($3,0 \pm 0$).

Follow up

Of the 15 patients with a definite tissue diagnosis 3 were followed up by resection due to suspected malignancy in 2 patients (GIST, n = 1; NET, n = 1) and due to symptoms in 1 patient with an esophageal leiomyoma. Ten patients with benign tissue diagnoses were followed up by EUS after 6 months, which showed constant size of the SETs in all 10 patients (n = 3: leiomyoma; n = 3: lipoma; n = 2: cyst; n = 1: ectopic pancreas; n = 1: IFP). Two patients with metastasis of squamous cell carcinoma were also followed up by EUS, which showed decreased size after radiotherapy in both cases.

Of the 5 non-diagnostic cases 2 patients underwent surgical resection, which showed a final diagnosis of GIST in both patients. The remaining 3 patients refused the recommended resection and EUS follow up after 6 months was performed instead, which showed constant size of the SETs in all cases (► Table 2).

Discussion

We conducted a prospective study, which evaluated EUS-guided tissue sampling of small SETs (<3 cm) of the upper gastrointestinal tract using a 22-gauge core biopsy needle. A definite diagnosis could be performed in 75% of patients.

Previous EUS-FNA-studies on SETs of the upper gastrointestinal tract of all sizes have found various diagnostic yields ranging from 38% to 89% [5, 7 – 11]. It has been assumed that EUS-



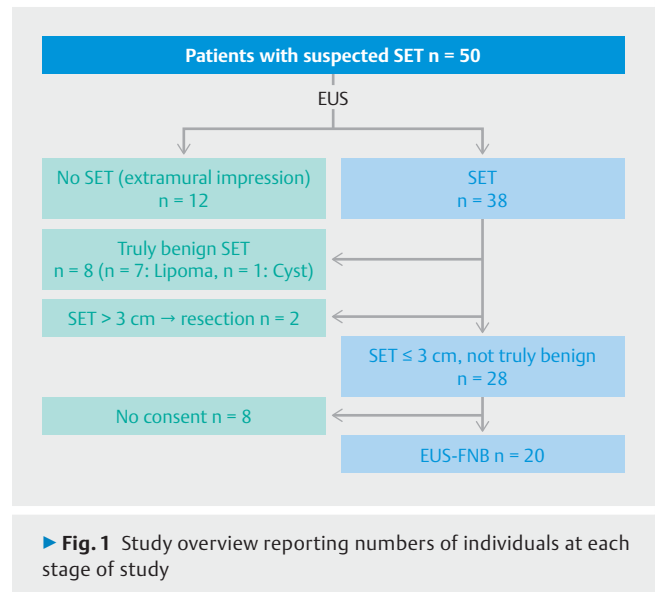

FNA with standard needles might often be limited by insufficient amount and quality of specimens obtained [5]. Thus, EUS-guided Trucut biopsy (EUS-TCB) has been developed to obtain better tissue specimens, but again, various diagnostic yields ranging from 55% to 78% have been reported [12 – 15]. In 1 randomized crossover study EUS-TCB was not superior to EUS-FNA due to its high rate of technical failure in this setting [13], whereas another study reported a superior diagnostic yield of a 19-gauge Trucut needle compared to a 22-gauge standard needle in gastric SETs >2cm [14]. However, particularly in small SETs EUS-TCB does not seem a good option due to the limitation of the rigidity of its 19-gauge caliber and difficult maneuverability. In our study a 22-gauge core biopsy needle was used, which might overcome limitations of EUS-FNA regarding tissue acquisition and of EUS-TCB regarding maneuverability [6]. In a recent comparative study Kim et al. found a significantly higher yield rate of obtained core biopsies of 75% for the 22-gauge core biopsy needle compared to only 20% for the standard 22-gauge FNA needle in 22 patients with gastric SETs ≥ 2 cm [16]. These findings were confirmed by Lee et al. who reported in a retrospective study on 77 patients with SETs >2 cm a diagnostic yield of 82% and core biopsy tissue in 97% of these patients [17]. In our study evaluating small SETs we observed a comparable diagnostic yield of 75%, but core biopsies could be obtained in substantially fewer patients (33%). Most likely this can be explained by the average tumor size of only 16 mm in our study (compared to 32 mm and 28 mm in the former studies) as obtaining core biopsies is expected to be more difficult in smaller lesions. In addition, our study cohort comprised many patients with lesions other than mesenchymal GISTs or leiomyoma such as lipoma, ectopic pancreas or IFP, from which obtaining a core biopsy might be more difficult and 2 patients with cysts, in which core biopsies per se were not possible.

In our study only patients with small SETs (≤ 3 cm) were included. In our opinion EUS-guided tissue sampling seems not to be beneficial in most lesions >3 cm due to their high potential for malignancy and the consequent need to recommend

► **Table 1** Characteristics of 20 SETs

#	Location	Size (mm)	Layer	Appearance	Suspected diagnosis prior EUS-FNB	Diagnosis after EUS-FNB
1	Esophagus	24	4th	hypoechoic homogenous	Leiomyoma	Leiomyoma
2	Corpus	27	4th	hypoechoic heterogenous	GIST	Cyst
3	Cardia	19	4th	hypoechoic homogenous	Leiomyoma	Leiomyoma
4	Esophagus	17	4th	hypoechoic homogenous	Leiomyoma	Metastasis (SCC)
5	Cardia	20	3rd	hyperechoic heterogenous	Lipoma	Lipoma
6	Corpus	12	4th	hypoechoic heterogenous	GIST	GIST
7	Bulbus duodeni	10	3rd	hyperechoic heterogenous	Lipoma	Not known
8	Antrum	18	4th	hypoechoic heterogenous	GIST	Not known
9	Bulbus duodeni	15	3rd	hypoechoic homogenous	NET	NET
10	Antrum	12	3rd	hypoechoic homogenous	Ectopic pancreas	Cyst
11	Corpus	11	4th	hyperechoic heterogenous	GIST	Lipoma
12	Antrum	12	3rd	hypoechoic homogenous	Ectopic pancreas	Ectopic pancreas
13	Bulbus duodeni	10	3rd	hyperechoic heterogenous	Lipoma	IFP
14	Corpus	12	4th	hypoechoic homogenous	Leiomyoma	Not known
15	Antrum	18	4th	hyperechoic heterogenous	GIST	Lipoma
16	Antrum	25	3rd	hyperechoic heterogenous	Ectopic pancreas	Not known
17	Antrum	11	3rd	hypoechoic heterogenous	Ectopic pancreas	Not known
18	Esophagus	14	3rd	hyperechoic heterogenous	Metastasis	Metastasis (SCC)
19	Cardia	16	4th	hypoechoic homogenous	Leiomyoma	Leiomyoma
20	Cardia	16	4th	hypoechoic homogenous	Leiomyoma	Leiomyoma

SET, subepithelial tumor; GIST, gastrointestinal stromal tumor; EUS-FNB, endoscopic ultrasound-guided fine-needle biopsy; SCC, squamous cell carcinoma; IFP, inflammatory fibroid polyp

surgery. Otherwise, the optimal approach to SETs ≤ 3 cm still remains inconclusive [4]. On the one hand their malignant potential is considered to be low, so that regularly performed endosonographic surveillance might be an option, particularly when < 2 cm in size [18]. Supporting this recommendation, Song et al. recently found no risk of progression for most incidental small

SETs in the upper gastrointestinal tract in a large retrospective study [19]. On the other hand, surveillance strategies often require life-long follow-up adherence by patients, which has been reported to be very poor [20] and always carries the risk of delayed diagnosis of malignancy. Notably, even for small SETs, rapid growth and early metastasis to the liver have been de-



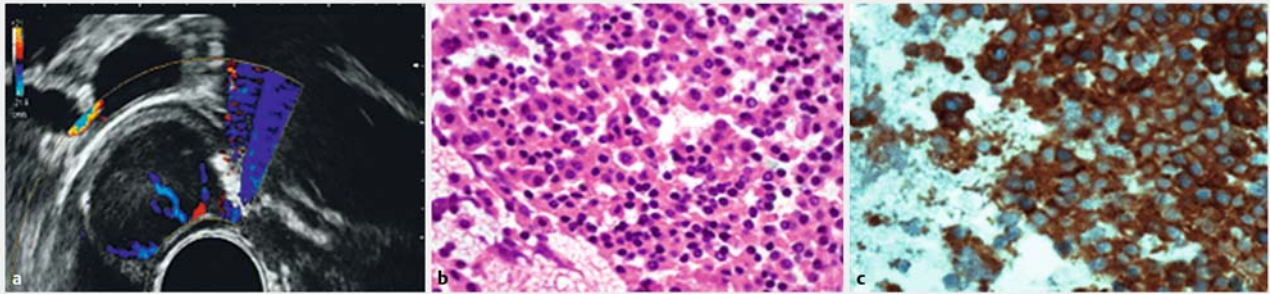

► **Fig. 2** Patient with neuroendocrine tumor. **a** EUS showing homogenous hypoechoic SET in the duodenal bulb with clear perfusion in the color Doppler mode. **b** EUS-FNB-acquired tissue showing cell clusters with eosinophilic cytoplasm and round nuclei with salt & pepper chromatin (HE stained, $\times 200$). **c** Immunohistochemical positivity for synaptophysin ($\times 200$)



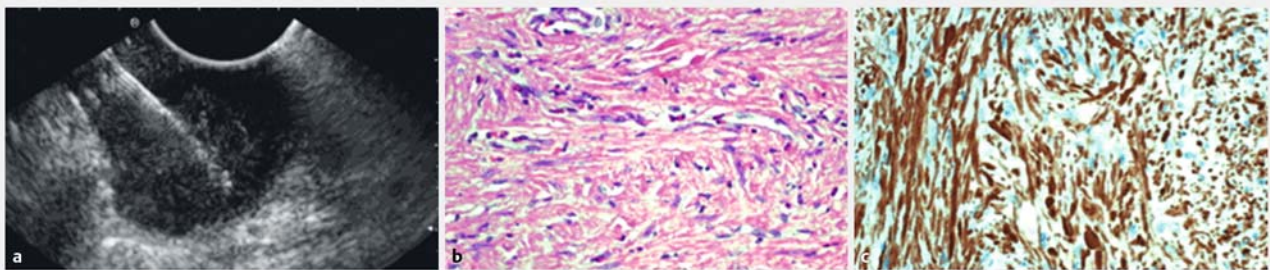

► **Fig. 3** Patient with leiomyoma. **a** EUS-FNB of a homogenous hypoechoic SET of the stomach. **b** EUS-FNB-acquired tissue showing a spindle cell population (HE stained, $\times 200$). **c** Immunohistochemical positivity for desmin ($\times 200$). Negativity for DOG1, CD117 and CD34 (not shown).

scribed [21]. Moreover, EUS alone is mostly not able to reliably discriminate benign from malignant lesions regardless if they are located in the third or fourth layer, perhaps except from homogenous hyperechoic lipomas and homogenous anechoic cysts [2, 3, 22]. This was confirmed by the findings of our current study, in which the overall agreement of EUS-suspected and final tissue diagnosis (by FNB or resection) was only 53% (in 9/17 cases) even including 2 cysts (which had been diagnosed by EUS as GIST and ectopic pancreas, respectively) and 2 lipomas (which had been diagnosed by EUS as GISTs). It is possible that advanced EUS imaging techniques such as contrast-enhanced EUS or real-time elastography may be helpful for more accurate prediction in the future, but there has been not enough evidence yet to on which to definitely rely [23, 24].

As shown in the current study, EUS-guided tissue sampling seems to be a good less-invasive option to obtain a definite diagnosis of small SETs, which was possible in the majority (75%) of patients with a mean SET-diameter of 16 mm. Akahoshi et al., who also focused on small SETs (mean diameter 15 mm), found a comparable diagnostic rate of 73%. But in contrast to our study, a 22-gauge standard FNA needle was used [25]. Larghi et al. also reported a sufficient diagnostic yield of 82% in a subgroup of patients with small subepithelial lesions (mean diameter 14 mm) using a 19-gauge standard FNA needle and a special forward-viewing linear echoendoscope [26]. These findings and the low number of core biopsies obtained in our study raise the question of whether the core needle as used in our

study is substantially superior to standard FNA needles in small SETs. In particular, the distance between the tip of the core needle and the end of the side port, which measures 6 mm in the 22-gauge version, might be a limitation for tissue sampling of very small lesions. Irrespective of the needle type small SETs are generally difficult to puncture due to bending of the wall and drifting of the SET during the puncture. To overcome such limitations a new technique of EUS-FNA using a forward-viewing echoendoscope with an attached cap device has been described recently, which may be even more successful in lesions < 10 mm [27].

Alternatively, various minimal invasive surgical as well as endoscopic resection techniques have been described for obtaining a definitive tissue diagnosis of small SETs [28–33]. These techniques may be particularly good options for malignant or potentially malignant lesions such as NETs or GISTs but are rather an overtreatment for truly benign lesions such as lipoma, ectopic pancreas, IFP or leiomyoma. Thus, prior less-invasive EUS-guided tissue sampling could help to better differentiate patients with suspected malignancy, who should then rather undertake complete resection of the tumor, from patients with truly benign lesions, who do not require further follow-up examinations. For example, in our study 11/20 patients (55%) with truly benign lesions would not have needed further surveillance.

Our study was subject to some limitations. First, we used an observational study design without a control group. Thus, it

► **Table 2** Diagnostic procedures and outcomes in SETs

#	ROSE	Smear Cytology	Cell block	Core available	IHC	Tissue diagnosis	Follow-Up
1	yes	yes	yes	no	yes	Leiomyoma	resection: Leiomyoma
2	yes	yes	not performed	no	not performed	Cyst	EUS: constant size
3	yes	yes	yes	yes	yes	Leiomyoma	EUS: constant size
4	yes	yes	yes	yes	yes	Metastasis (SCC)	EUS: decreasing size (after RTx)
5	yes	yes	yes	no	not performed	Lipoma	EUS: constant size
6	no	yes	yes	yes	yes	GIST	resection: GIST
7	yes	NSM	NSM	no	NSM	not possible	EUS: constant size
8	yes	NSM	NSM	no	NSM	not possible	EUS: constant size
9	yes	yes	yes	yes	yes	NET	resection: NET
10	yes	yes	not performed	no	not performed	Cyst	EUS: constant size
11	yes	yes	yes	no	not performed	Lipoma	EUS: constant size
12	yes	yes	yes	no	not performed	Ectopic pancreas	EUS: constant size
13	no	yes	yes	no	not performed	IFP	EUS: constant size
14	yes	NSM	NSM	no	NSM	not possible	EUS: constant size
15	no	yes	NSM	no	not performed	Lipoma	EUS: constant size
16	no	NSM	NSM	no	NSM	not possible	resection: GIST
17	no	yes	NSM	no	NSM	not possible	resection: GIST
18	no	yes	yes	no	yes	Metastasis (SCC)	EUS: decreasing size (after RTx)
19	no	yes	yes	yes	yes	Leiomyoma	EUS: constant size
20	no	yes	yes	no	yes	Leiomyoma	EUS: constant size

NSM, no sufficient material; EUS, endoscopic ultrasound; NET, neuroendocrine tumor; GIST, gastrointestinal stromal tumor; IFP, inflammatory fibroid polyp; SCC, squamous cell carcinoma; RTx, radiotherapy

cannot be concluded that the core needle as used in our study provides better results than a standard needle for obtaining a tissue diagnosis of small SETs. Second, although we used a needle that had been developed for a primary histologic work up [6] we relied on a combination of smear cytology and cell block analysis. Similar approaches have already been successfully used in previous studies [34, 35]. However, such an approach always requires a very experienced cytologist which has a significant impact on diagnostic accuracy. Thus, it has to be mentioned that in our study, the majority of tissue diagnoses were based on cytopathology and adequate histologic material (core biopsy specimens) was obtained in substantially fewer patients. Moreover, ROSE was used in the majority of cases, which also has been shown to have a positive impact on diagnostic yields [36], but might not be generally available. Third, tissue diagnoses were confirmed by resection (which can be regarded as the gold standard) in the minority of cases, whereas the majority of patients only received EUS follow up after 6 months. Because we regarded resection as an overtreatment for truly benign lesions we did not encourage patients to undergo lesion removal in cases that were suspected to be benign after EUS-guided tissue sampling. Moreover, in 3 cases in which no adequate mate-

rial by EUS-FNB was obtained, the final diagnosis remained obscure, because these patients refused resection and EUS follow up was carried out instead. Because of these limitations only diagnostic yields can be reported in our study and no exact information about accuracy, sensitivity or specificity can be given.

Conclusion

In conclusion, EUS-FNB of small SETs of the upper gastrointestinal tract using a 22-gauge core biopsy needle provides a definite tissue diagnosis in the majority of cases. However, EUS-FNB seems not to be substantially superior to standard EUS-FNA in this setting as most diagnoses are based on cytopathology whereas core biopsies cannot regularly be obtained.

Competing interests

None

References

- [1] Hedenbro JL, Ekelund M, Wetterberg P. Endoscopic diagnosis of submucosal gastric lesions. The results after routine endoscopy. *Surg Endosc* 1991; 5: 20–23
- [2] Hwang JH, Saunders MD, Rulyak SJ et al. A prospective study comparing endoscopy and EUS in the evaluation of GI subepithelial masses. *Gastrointest Endosc* 2005; 62: 202–208
- [3] Karaca C, Turner BG, Cizginer S et al. Accuracy of EUS in the evaluation of small gastric subepithelial lesions. *Gastrointest Endosc* 2010; 71: 722–727
- [4] Hwang JH, Rulyak SD, Kimmey MB et al. American Gastroenterological Association Institute technical review on the management of gastric subepithelial masses. *Gastroenterology* 2006; 130: 2217–2228
- [5] Phillipper M, Hollerbach S, Gabbert HE et al. Prospective comparison of endoscopic ultrasound-guided fine-needle aspiration and surgical histology in upper gastrointestinal submucosal tumors. *Endoscopy* 2010; 42: 300–305
- [6] Iglesias-Garcia J, Poley JW, Larghi A et al. Feasibility and yield of a new EUS histology needle: results from a multicenter, pooled, cohort study. *Gastrointest Endosc* 2011; 73: 1189–1196
- [7] Vander Noot MR 3rd, Eloubeidi MA, Chen VK et al. Diagnosis of gastrointestinal tract lesions by endoscopic ultrasound-guided fine-needle aspiration biopsy. *Cancer* 2004; 102: 157–163
- [8] Hoda KM, Rodriguez SA, Faigel DO. EUS-guided sampling of suspected GI stromal tumors. *Gastrointest Endosc* 2009; 69: 1218–1223
- [9] Mekky MA, Yamao K, Sawaki A et al. Diagnostic utility of EUS-guided FNA in patients with gastric submucosal tumors. *Gastrointest Endosc* 2010; 71: 913–919
- [10] Williams DB, Sahai AV, Aabakken L et al. Endoscopic ultrasound guided fine needle aspiration biopsy: a large single centre experience. *Gut* 1999; 44: 720–726
- [11] Akahoshi K, Sumida Y, Matsui N et al. Preoperative diagnosis of gastrointestinal stromal tumor by endoscopic ultrasound-guided fine needle aspiration. *World J Gastroenterol : WJG* 2007; 13: 2077–2082
- [12] Polkowski M, Gerke W, Jarosz D et al. Diagnostic yield and safety of endoscopic ultrasound-guided trucut [corrected] biopsy in patients with gastric submucosal tumors: a prospective study. *Endoscopy* 2009; 41: 329–334
- [13] Fernandez-Esparrach G, Sendino O, Sole M et al. Endoscopic ultrasound-guided fine-needle aspiration and trucut biopsy in the diagnosis of gastric stromal tumors: a randomized crossover study. *Endoscopy* 2010; 42: 292–299
- [14] Na HK, Lee JH, Park YS et al. Yields and Utility of Endoscopic Ultrasonography-Guided 19-Gauge Trucut Biopsy versus 22-Gauge Fine Needle Aspiration for Diagnosing Gastric Subepithelial Tumors. *Clin Endosc* 2015; 48: 152–157
- [15] Lee JH, Choi KD, Kim MY et al. Clinical impact of EUS-guided Trucut biopsy results on decision making for patients with gastric subepithelial tumors ≥ 2 cm in diameter. *Gastrointest Endosc* 2011; 74: 1010–1018
- [16] Kim GH, Cho YK, Kim EY et al. Comparison of 22-gauge aspiration needle with 22-gauge biopsy needle in endoscopic ultrasonography-guided subepithelial tumor sampling. *Scand J Gastroenterol* 2014; 49: 347–354
- [17] Lee JH, Cho CJ, Park YS et al. EUS-guided 22-gauge fine needle biopsy for the diagnosis of gastric subepithelial tumors larger than 2 cm. *Scand J Gastroenterol* 2015; DOI: 10.3109/00365521.2015.1052095
- [18] Dumonceau JM, Polkowski M, Larghi A et al. Indications, results, and clinical impact of endoscopic ultrasound (EUS)-guided sampling in gastroenterology: European Society of Gastrointestinal Endoscopy (ESGE) Clinical Guideline. *Endoscopy* 2011; 43: 897–912
- [19] Song JH, Kim SG, Chung SJ et al. Risk of progression for incidental small subepithelial tumors in the upper gastrointestinal tract. *Endoscopy* 2015; 47: 675–679
- [20] Kushnir VM, Keswani RN, Hollander TG et al. Compliance with surveillance recommendations for foregut subepithelial tumors is poor: results of a prospective multicenter study. *Gastrointest Endosc* 2015; 81: 1378–1384
- [21] Tanaka J, Oshima T, Hori K et al. Small gastrointestinal stromal tumor of the stomach showing rapid growth and early metastasis to the liver. *Dig Endosc: official journal of the Japan Gastroenterological Endoscopy Society* 2010; 22: 354–356
- [22] Rosch T, Kapfer B, Will U et al. Accuracy of endoscopic ultrasonography in upper gastrointestinal submucosal lesions: a prospective multicenter study. *Scand J Gastroenterol* 2002; 37: 856–862
- [23] Dietrich CF, Jenssen C, Hocke M et al. Imaging of gastrointestinal stromal tumours with modern ultrasound techniques – a pictorial essay. *Z Gastroenterol* 2012; 50: 457–467
- [24] Kannengiesser K, Mahlke R, Petersen F et al. Contrast-enhanced harmonic endoscopic ultrasound is able to discriminate benign submucosal lesions from gastrointestinal stromal tumors. *Scand J Gastroenterol* 2012; 47: 1515–1520
- [25] Akahoshi K, Oya M, Koga T et al. Clinical usefulness of endoscopic ultrasound-guided fine needle aspiration for gastric subepithelial lesions smaller than 2 cm. *JJ Gastrointest Liver Dis: JGLD* 2014; 23: 405–412
- [26] Larghi A, Fuccio L, Chiarello G et al. Fine-needle tissue acquisition from subepithelial lesions using a forward-viewing linear echoendoscope. *Endoscopy* 2014; 46: 39–45
- [27] Yamabe A, Irisawa A, Bhutani MS et al. Usefulness of endoscopic ultrasound-guided fine-needle aspiration with a forward-viewing and curved linear-array echoendoscope for small gastrointestinal subepithelial lesions. *Endosc Int Open* 2015; 3: E161–164
- [28] Hiki N, Yamamoto Y, Fukunaga T et al. Laparoscopic and endoscopic cooperative surgery for gastrointestinal stromal tumor dissection. *Surg Endosc* 2008; 22: 1729–1735
- [29] Lee IL, Lin PY, Tung SY et al. Endoscopic submucosal dissection for the treatment of intraluminal gastric subepithelial tumors originating from the muscularis propria layer. *Endoscopy* 2006; 38: 1024–1028
- [30] Hwang JC, Kim JH, Kim JH et al. Endoscopic resection for the treatment of gastric subepithelial tumors originated from the muscularis propria layer. *Hepatogastroenterology* 2009; 56: 1281–1286
- [31] Inoue H, Ikeda H, Hosoya T et al. Submucosal endoscopic tumor resection for subepithelial tumors in the esophagus and cardia. *Endoscopy* 2012; 44: 225–230
- [32] Xu MD, Cai MY, Zhou PH et al. Submucosal tunneling endoscopic resection: a new technique for treating upper GI submucosal tumors originating from the muscularis propria layer (with videos). *Gastrointest Endosc* 2012; 75: 195–199
- [33] Schlag C, Wilhelm D, von Delius S et al. EndoResect study: endoscopic full-thickness resection of gastric subepithelial tumors. *Endoscopy* 2013; 45: 4–11
- [34] Bang JY, Hebert-Magee S, Trevino J et al. Randomized trial comparing the 22-gauge aspiration and 22-gauge biopsy needles for EUS-guided sampling of solid pancreatic mass lesions. *Gastrointest Endosc* 2012; 76: 321–327
- [35] Krishnan K, Dalal S, Nayar R et al. Rapid on-site evaluation of endoscopic ultrasound core biopsy specimens has excellent specificity and positive predictive value for gastrointestinal lesions. *Dig Dis Sci* 2013; 58: 2007–2012
- [36] Polkowski M, Larghi A, Weynand B et al. Learning, techniques, and complications of endoscopic ultrasound (EUS)-guided sampling in gastroenterology: European Society of Gastrointestinal Endoscopy (ESGE) Technical Guideline. *Endoscopy* 2012; 44: 190–206