



Functional Evaluation of Endoscopic Treatment of Ischiofemoral Impingement: Case Reports

Avaliação funcional do tratamento endoscópico do impacto isquiofemoral: Relatos de caso

Bruno Silva Tavares¹ Ricardo Mendonça de Paula¹ Lucas Ricci Delevedove¹
Pedro Ivo Ferreira Favaro² Leonardo Santa Cruz Nogueira³ Leandro Alves de Oliveira⁴

¹ Orthopedics and Traumatology, Hospital Estadual de Urgências da Região Noroeste de Goiânia Governador Otávio Lage de Siqueira (HUGOL), Goiânia, GO, Brazil

² Hip Group, Hospital Estadual de Urgências da Região Noroeste de Goiânia Governador Otávio Lage de Siqueira (HUGOL), Goiânia, GO, Brazil

³ Hospital Regional de Araguaína, TO, Brazil

⁴ Hip Group, Department of Orthopedics and Traumatology, Hospital Estadual de Urgências da Região Noroeste de Goiânia Governador Otávio Lage de Siqueira (HUGOL), Goiânia, GO, Brazil

Address for correspondence Bruno Silva Tavares, MD, Rua Doutor João de Abreu, Qd. 02, Lt. 05, Bairro Capuava Residencial Prive, Goiânia, GO, 74.445-302, Brazil
(e-mail: dr.brunotavares@hotmail.com).

Rev Bras Ortop 2024;59(Suppl S1):e43–e48.

Abstract

Ischiofemoral impingement (IFI), although infrequent, should be thought of as one of the causes of deep gluteal pain syndrome. Difficulty in establishing a diagnosis and inaccurate clinical examination can be associated with the small number of case reports in the literature. The initial IFI treatment uses conservative measures, and surgical treatment is infrequent. The following is a case report of four adult patients, all female, diagnosed with IFI, with unsuccessful conservative treatments, in whom endoscopic resection of the smaller trochanter was performed with good results.

Keywords

- ▶ femur
- ▶ hip
- ▶ ischium

Resumo

O impacto isquiofemoral (IIF), apesar de infrequente, deve ser pensado como uma das causas da síndrome da dor glútea profunda. A dificuldade em se estabelecer o diagnóstico de IIF e os exames clínicos imprecisos podem ser associados à pequena quantidade de relatos de caso na literatura. O tratamento inicial de IIF utiliza medidas conservadoras, sendo o tratamento cirúrgico pouco frequente. A seguir, está o relato de caso de quatro pacientes adultas com diagnóstico de IIF sem sucesso com tratamento conservador, nas quais realizou-se a ressecção endoscópica do trocanter menor com bons resultados.

Palavras-chave

- ▶ fêmur
- ▶ ísquio
- ▶ quadril

Work developed at the State Emergency Hospital of the Northwest Region of Goiânia Governador Otávio Lage de Siqueira (HUGOL), State Department of Health, Goiânia, GO, Brazil.

received
July 20, 2021
accepted
October 14, 2021

DOI <https://doi.org/10.1055/s-0042-1742343>.
ISSN 0102-3616.

© 2022. The Author(s).

This is an open access article published by Thieme under the terms of the Creative Commons Attribution 4.0 International License, permitting copying and reproduction so long as the original work is given appropriate credit (<https://creativecommons.org/licenses/by/4.0/>).
Thieme Revinter Publicações Ltda., Rua do Matoso 170, Rio de Janeiro, RJ, CEP 20270-135, Brazil

Introduction

Ischiofemoral impingement (IFI), although infrequent, should be thought of as one of the causes of deep gluteal pain syndrome. The first description of IFI occurred in 1977 when, after total hip arthroplasty, three patients reported

residual pain.¹ Recently, this type of impingement has been identified as a cause of pain even in patients without a history of trauma or hip surgeries.²

The difficulty in establishing the clinical diagnosis of IFI stems from vague complaints from patients, usually related to deep gluteal pain, and inaccurate clinical examination,

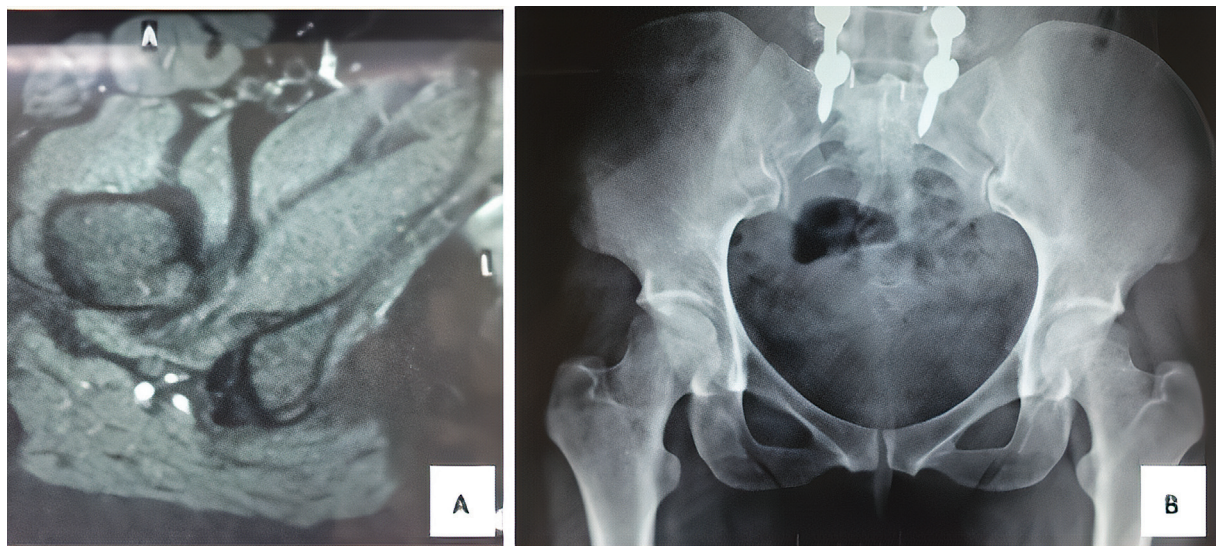

Fig. 1 Preoperative nuclear magnetic resonance imaging (A) and radiography (B) of patient 1.

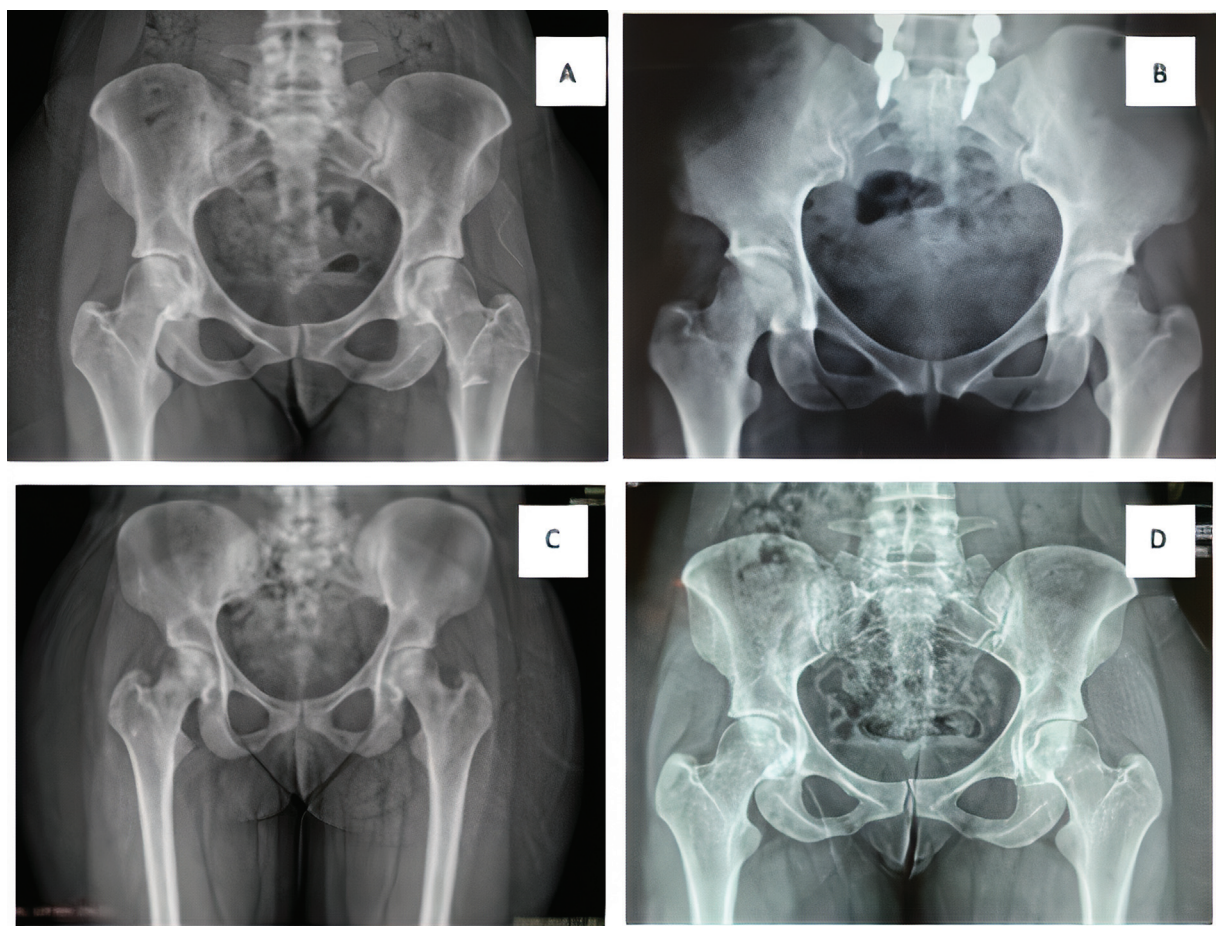

Fig. 2 Preoperative radiographs of patients 1 (A), 2 (B), 3 (C) and 4 (D).

although the latter is necessary for impingement detection.³ Surgical treatment is infrequent, with only 5% of patients requiring this type of intervention.⁴

In cases refractory to conservative treatment, alternatives have been suggested. Therefore, this paper presents the case report of four adult patients diagnosed with IFI, in which there was no success with conservative treatment, and endoscopic resection of the smaller trochanter was performed.

Case Report

The present study was submitted to the ethics committee with registration at Plataforma Brasil.

We included four female patients diagnosed with IFI: patient 1 was 35 years old and underwent endoscopic resection of the minor trochanter after 1 year of lumbar arthrodesis surgery; patient 2 was 53 years old and underwent endoscopic resection of the minor trochanter after 5 months lumbar arthrodesis postoperative; patient 3, 28 years old, and patient 4, 25 years old, had no previous surgeries.

The patients arrived at the orthopedic service complaining of chronic hip pain, and reported having been through several orthopedists without resolution of the condition. For

functional evaluation of the hip, the *Harris Hip Score*⁵ was applied before and after surgery. The preoperative score ranged from 49 to 68, with an average of 59 points. All patients scored less than 70 points in the preoperative period, which is considered a poor result, demonstrating limitations and exuberant pain, associated with a lower physical performance and quality of life. After 6 months postoperatively, the *Harris Hip Score* was applied again, ranging from 91 to 98 points, with an average improvement of 58.2%, which is considered an excellent result.

During the physical examination, the Long Steps test was performed, in which the patient is asked to make strides from 30 centimeters to 50 centimeters, in which the patient reported gluteal pain when performing such displacement. The provocative extension maneuver was also performed, and was associated with adduction and external rotation in lateral decubitus.⁶ All patients presented with pain when performing the tests. After the endoscopic procedure, the pain was resolved.

The imaging tests (–**Figs. 1 and 2**) included radiography and magnetic resonance imaging (MRI). Preoperative examinations showed no joint alterations or other deformities, only a decrease in the ischiotrochanteric space. Furthermore, there was no evidence of cysts in the ischium, which are characteristic of chronic lesions. The MRI examinations

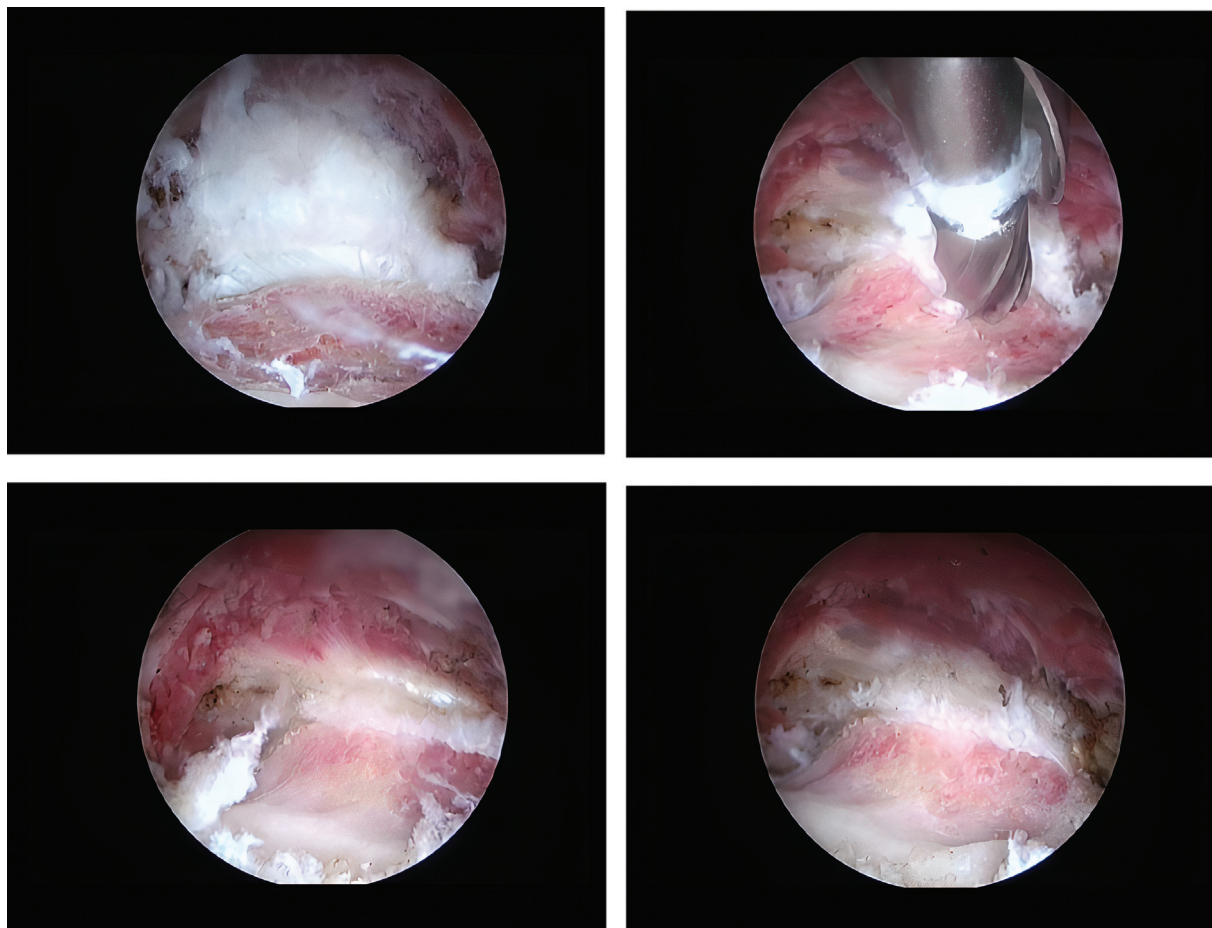

Fig. 3 Endoscopic images of the lesion and resection of the patient 3's minor trochanter.

focused on characterizing the cause of deep gluteal pain with accuracy by scanning the quadratus femoris muscle, acetabular labrum, hip joint cartilage and other muscles with their respective tendons. This exam can also be done with an axial cut measuring the ischiofemoral interval, which has 18 to 24 mm as normal value.⁷ The MRI scans did not show labral and/or chondral lesions or musculotendinous alterations in any of the patients. However, the presence of edema in the quadratus femoris muscle was evident, mainly visualized in the axial section, which characterizes IFI. After the diagnosis of IFI, all of the patients underwent conservative treatment with non-steroidal anti-inflammatory drugs, physiotherapy, and opioid analgesia for 6 months, without success.

After this period, surgical treatment was performed. The technique described by Jo and O'Donnell⁸ had the patient in supine position in a traction table with the affected limb positioned in maximum flexion, external rotation and adduction to anteriorize the small trochanter. Two previous surgical portals were made, the first one in the topography of the small trochanter, and the second one in a closer position using as reference the top of the large trochanter and a line perpendicular to the anterosuperior iliac spine. After endoscopic dissection of the small trochanter, a complete resec-

tion was performed, without reinserting the iliopsoas tendon (►Figs. 3 and 4).

After surgical treatment, an NMRI scan was repeated, in which the improvement of the edema in the quadratus femoris was observed (►Fig. 5). After 6 months of follow-up, all patients reported improvement of pain and functional capacity, returning to their usual activities without complaints.

Discussion

Most IFI cases are in women, given their predisposition due to factors such as femoral anteversion and increased cervicodiaphyseal angle, wider pelvis, which are all typical of the female morphology. The diagnosis is commonly made by MRI scan, which is fundamental to identify changes in the ventral portion of the quadratus femoris muscle.⁴ An acceptable size for the ischiofemoral space of 18 to 24 mm is considered, within which the disease is not characterized.⁷

Pain relief was obtained after the minor trochanter resection in 3 patients with complaints of residual pain after total hip arthroplasty, as described by Johnson in 1977.¹ In 2008, Patti et al.⁹ established the relationship between ischiofemoral

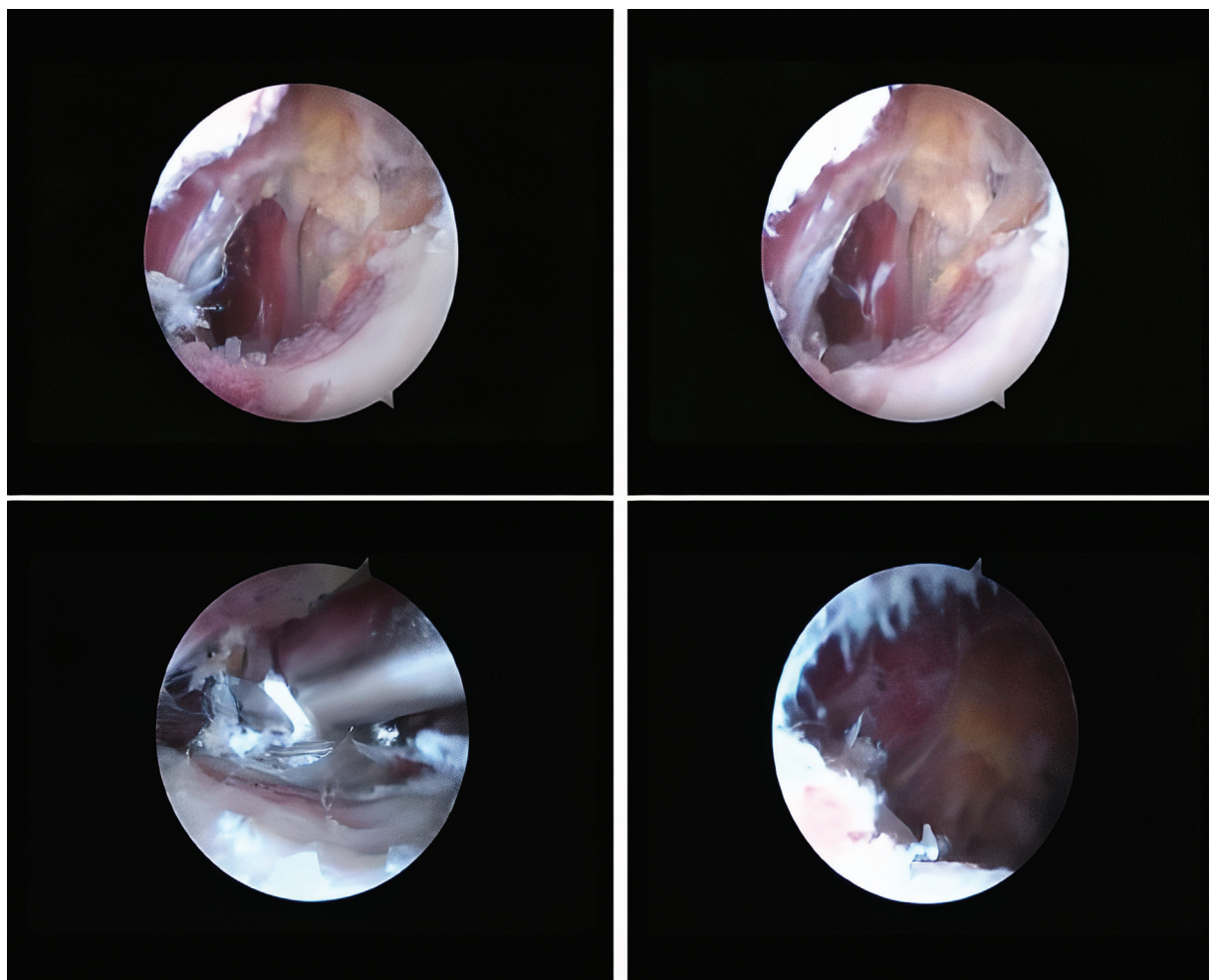

Fig. 4 Endoscopic images of the lesion and resection of the patient 4's minor trochanter.

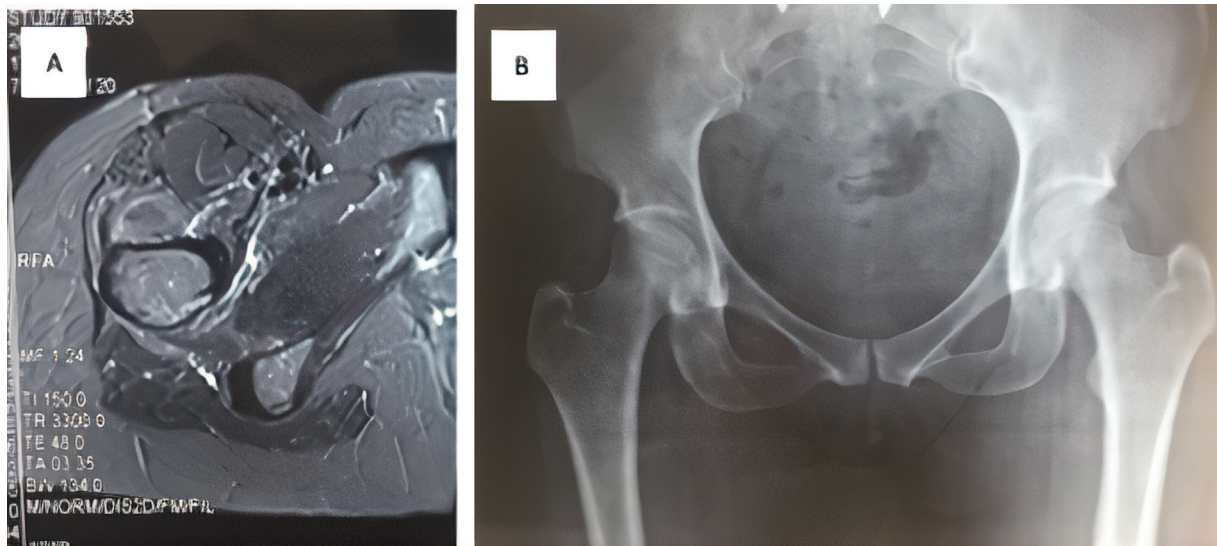

Fig. 5 Nuclear magnetic resonance imaging (A) and radiography (B) with evident improvement of edema in the quadratus femoris muscle of patient 4.

narrowing as a potential source of hip pain in patients without previous history of trauma or surgery. By means of radiography and MRI, the authors observed a severe narrowing of the ischiofemoral space, an edema of the quadratus femoris muscle, and cystic alterations of the ischium.

Tosun et al.¹⁰ evaluated 50 patients with hip pain and quadratus femoris muscle edema, and concluded that IFI was more common in women, aged between 51 and 53 years. Torriani et al.³ found evidence that isolated changes in the quadratus femoris muscle could serve as a warning for a possible narrowing of the ischiofemoral space, and should be considered in the radiological evaluation. Ali et al.¹¹ reported the case of a 17-year-old patient who presented posttraumatic hip pain, with posterior ischiofemoral narrowing, and a quadratus femoris muscle edema in the NMRI evaluation. Surgical resection of the minor trochanter was performed, resulting in hip pain relief.

Yanagishita et al.¹² reported the case of a 31-year-old woman complaining of hip pain, with no history of trauma, evidence of ischiofemoral space narrowing, and an edema in the quadratus femoris muscle. After clinical evaluation, and radiological and NMRI examinations, the patient underwent conservative treatment, with noted functional improvement after 3 months of treatment, without undergoing surgical intervention.

Hatem et al.⁶ evaluated the results of the endoscopic treatment, with partial resection of the lower trochanter, in five patients with IFI, and observed that the mean *Harris Hip Score* increased from 51.3 points preoperatively to 94.2 points in the postoperative period, an improvement of 83%.

In the cases reported here, an endoscopic resection of the minor trochanter was performed, with the ischiofemoral space being reestablished, thus ceasing the aggression to the quadratus femoris muscle. Endoscopic treatment is noted as one of the most important therapeutic options for the treatment of IFI. Furthermore, the fact that two of the patients in this case study had previous lumbar arthrodesis,

without pain improvement even after being through several professionals, with inconclusive diagnoses, suggests that IFI should also be placed on the list of differential diagnoses of lumbosciatalgia.

Financial Support

No financial support. All the cost for the compilation, analysis, interpretation of the results, and writing of the article were provided exclusively by the authors.

Conflict of Interests

The authors have no conflict of interests to declare.

References

- Johnson KA. Impingement of the lesser trochanter on the ischial ramus after total hip arthroplasty. Report of three cases. *J Bone Joint Surg Am* 1977;59(02):268–269
- Barros AAG, Dos Santos FBG, Vassalo CC, Costa LP, Couto SGP, Soares ARDG. Evaluation of the ischiofemoral space: a case-control study. *Radiol Bras* 2019;52(04):237–241
- Torriani M, Souto SC, Thomas BJ, Ouellette H, Bredella MA. Ischiofemoral impingement syndrome: an entity with hip pain and abnormalities of the quadratus femoris muscle. *AJR Am J Roentgenol* 2009;193(01):186–190
- Falótico GG, Torquato DF, Roim TC, Takata ET, Pochini AC, Eijnisman B. Dor glútea em atletas - como investigar e tratar? *Rev Bras Ortop* 2015;50(04):462–468
- Guimarães RP, Alves DPL, Silva GB, et al. Tradução e adaptação Transcultural do instrumento de avaliação do quadril "Harris Hip Score". *Acta Ortop Bras* 2010;18(03):142–147
- Hatem MA, Palmer IJ, Martin HD. Diagnosis and 2-year outcomes of endoscopic treatment for ischiofemoral impingement. *Arthroscopy* 2015;31(02):239–246
- Taneja AK, Bredella MA, Torriani M. Ischiofemoral impingement. *Magn Reson Imaging Clin N Am* 2013;21(01):65–73
- Jo S, O'Donnell JM. Endoscopic lesser trochanter resection for treatment of ischiofemoral impingement. *J Hip Preserv Surg* 2015;2(02):184–189

- 9 Patti JW, Ouellette H, Bredella MA, Torriani M. Impingement of lesser trochanter on ischium as a potential cause for hip pain. *Skeletal Radiol* 2008;37(10):939-941
- 10 Tosun O, Algin O, Yalcin N, Cay N, Ocakoglu G, Karaoglanoglu M. Ischiofemoral impingement: evaluation with new MRI parameters and assessment of their reliability. *Skeletal Radiol* 2012;41(05):575-587
- 11 Ali AM, Whitwell D, Ostlere SJ. Case report: imaging and surgical treatment of a snapping hip due to ischiofemoral impingement. *Skeletal Radiol* 2011;40(05):653-656
- 12 Yanagishita CM, Falótico GG, Rosário DA, Pugina GG, Wever AA, Takata ET. Ischiofemoral impingement - an etiology of hip pain: case report. *Rev Bras Ortop* 2015;47(06):780-783