





Imaging Recommendations for Diagnosis, Staging, and Management of Renal Tumors

Chandan J Das¹ Ankita Aggarwal² Prabhjot Singh³ B Nayak³ Taruna Yadav⁴ Anupam Lal⁵
Ujjwal Gors⁵ Atul Batra⁶ Shamim Ahmed Shamim⁷ Bijit Kumar Duara⁸ Kevin Arulraj³
Seema Kaushal⁹ Amllesh Seth³

¹ Department of Radiodiagnosis and Interventional Radiology, AIIMS, New Delhi, India

² Department of Radiodiagnosis, VMMC and SJH, New Delhi, India

³ Department of Urology, AIIMS, New Delhi, India

⁴ Department of Radiodiagnosis, Jodhpur, Rajasthan, India

⁵ Department of Radiodiagnosis, PGI, Chandigarh, India

⁶ Department of Medical Oncology, AIIMS, IRCH, New Delhi, India

⁷ Nuclear Medicine, AIIMS, New Delhi, India

⁸ Department of Radiodiagnosis, GMCH, Guwahati, Assam, India

⁹ Department of Pathology, AIIMS, New Delhi, India

Address for correspondence Chandan J Das, MD, DNB, FRCP Edin, Department of Radiodiagnosis and Interventional Radiology AIIMS, Aurobindo Marg, New Delhi, 110029, India

Ind J Med Paediatr Oncol 2023;44:84–92.

Abstract

Keywords

- ▶ CT scan
- ▶ MRI
- ▶ PET-CT scan
- ▶ renal cell carcinoma
- ▶ ultrasound

Renal cell carcinomas accounts for 2% of all the cancers globally. Most of the renal tumors are detected incidentally. Ultrasound remains the main screening modality to evaluate the renal masses. A multi-phase contrast enhanced computer tomography is must for characterizing the renal lesions. Imaging plays an important role in staging, treatment planning and follow up of renal cancers. In this review, we discuss the imaging guidelines for the management of renal tumors.

Introduction

Continuous advancements in various imaging modalities have revolutionized the imaging algorithm of renal masses. A majority of renal masses are detected incidentally when the patient is scanned for unrelated complaints. Radiologists need to be able to characterize renal mass on imaging. The foremost step is to differentiate between cystic and solid masses as up to 90% of solid tumors are malignant, whereas purely cystic lesions are usually benign or indolent.

Imaging is also important for staging, treatment planning, and follow-up of malignant renal masses. Ultrasound (US) is the screening modality for the evaluation of renal masses but cannot distinctly differentiate between benign and malignant lesions accurately and is also operator dependent. Contrast-enhanced US (CEUS) is a valuable addition and is especially useful in characterizing complex cystic lesions and

the identification of pseudotumors. Multiphasic contrast-enhanced computed tomography (CT) is the current gold standard for the evaluation of renal masses and multiparametric magnetic resonance imaging (MRI) is used mainly as a problem-solving tool.

Risk Factors and Etiopathogenesis

Renal cell carcinoma (RCC) accounts for 2% of all cancers globally and is responsible for 2% of cancer deaths. It is the seventh most common cancer in men and the tenth most common in women¹.

Risk factors and etiopathogenesis include:²

1. Obesity: Obesity is a risk factor for kidney cancer in both men and women. The mechanisms by which obesity influences renal carcinogenesis are unclear, with chronic

DOI <https://doi.org/10.1055/s-0042-1759718>.
ISSN 0971-5851.

© 2023. The Author(s).

This is an open access article published by Thieme under the terms of the Creative Commons Attribution License, permitting unrestricted use, distribution, and reproduction so long as the original work is properly cited. (<https://creativecommons.org/licenses/by/4.0/>)

Thieme Medical and Scientific Publishers Pvt. Ltd., A-12, 2nd Floor, Sector 2, Noida-201301 UP, India

- inflammation in adipose tissue and immune dysregulation potentially promoting carcinogenesis.
2. Smoking: Ever-smokers have a higher risk of renal cancer than never-smokers with a dose-dependent increase in risk related to the number of cigarettes smoked per day.
 3. Hypertension: Hypertension is an independent risk factor for RCC.
 4. Acquired cystic disease: Patients on long-term hemodialysis due to end-stage renal disease develop renal cysts and have an increased risk of renal cancer
 5. Occupational exposure: Exposure to metal dyes increases the risk of developing RCCs.
 6. Genetic susceptibility: Many genetic syndromes are associated with the development of RCC.

Epidemiology and Clinical Presentation

Abdominal mass, pain abdomen, and hematuria are the three cardinal clinical signs to suspect RCC. However, this constellation of symptoms is rarely seen at presentation these days and rather suggests advanced disease. About half of the RCCs are detected incidentally; such masses are small in size and pretend to have a good prognosis. Other common manifestations can be fever, leukocytosis, and weight loss. A variety of paraneoplastic syndromes may occur like polycythemia due to secretion of erythropoietin, hypercalcemia due to oversecretion of parathormone-related hormone peptide, hypertension due to renin, or Cushing syndrome due to adrenocorticotropic hormone.³

Clinical/ Diagnostic Workup

The initial workup of patients with suspected RCC includes history, physical examination, and blood investigations including a complete blood count with differential white blood count, serum calcium, liver functions, and renal functions. The workup allows the patient with metastatic RCC to be classified into favorable, intermediate, and poor risk categories, as per the International Metastatic RCC Database Consortium (IMDC) classification⁴. The factors include

1. Less than 1 year from the time of diagnosis to systemic therapy
2. Karnofsky performance status less than 70
3. Hemoglobin less than lower limit of normal
4. Corrected calcium more than upper limit of normal
5. Neutrophils more than upper limit of normal
6. Platelets more than upper limit of normal

The presence of none, 1 to 2, and 3 or more of the above factors categorizes the patient into favorable, intermediate, and poor risk categories, respectively. The choice of appropriate systemic therapy is based on the IMDC risk categories. For example, intermediate and poor-risk patients are treated with immune checkpoint inhibitor combinations (nivolumab and ipilimumab) or a combination of an immune checkpoint inhibitor with vascular endothelial growth factor tyrosine kinase inhibitor (VEGF TKI) pembrolizumab and lenvatinib/axitinib, nivolumab and cabozantinib, and avelumab and axitinib), while good risk patients are treated with VEGF TKIs (sunitinib or pazopanib) or a combination of immune checkpoint inhibitor and VEGF TKIs.⁵

mab and axitinib), while good risk patients are treated with VEGF TKIs (sunitinib or pazopanib) or a combination of immune checkpoint inhibitor and VEGF TKIs.⁵

Imaging Guidelines

RCC may be detected by an abdominal US either incidentally or in symptomatic patients. US serves as the most convenient and reliable screening tool for the detection of renal mass. It can accurately detect simple and minimally complicated cysts (Bosniak categories 1 and II). No further imaging is required in such cases. The accuracy of US falls in complex renal cysts from Bosniak 2F onwards. Differentiation of benign versus malignant masses cannot be confidently made by B mode US.

The last decade has seen an upsurge in renal applications of CEUS and it has shown fair potential in the characterization of renal tumors, especially in patients with chronic kidney disease or allergy to CT or MRI contrast. CEUS has shown great potential specifically in the differentiation of pseudotumors from renal tumors. The same enhancement characteristics along with the normal vascular pattern of the mass as the background normal kidney favor pseudotumors.^{6,7} In addition, characterization of indeterminate masses, classification of the cystic renal mass into one of the Bosniak categories,^{8,9} postablative treatment assessment,^{10,11} differentiating bland versus malignant thrombus,^{12,13} and renal transplant evaluation are other potential applications of CEUS.¹⁴ Subtyping of the RCC by CEUS requires more studies for validation. Further characterization of the renal mass requires a dedicated tailored imaging protocol.

As per the guidelines issued by the American Association of Urology, high-quality, multiphasic, cross-sectional imaging is mandatory in any patient detected to have renal mass. This is essential for the optimum characterization and staging of the mass. Multiphasic CT forms the mainstay for the diagnosis of renal tumors. Morphology of the lesion, presence, and dynamic nature of enhancement are the important criteria in these modalities for differentiating benign from malignant masses.^{14,15} In all suspected cases, a renal protocol is followed. Patient is given neutral oral contrast. A noncontrast scan is done followed by a postcontrast nephrographic phase at 40 to 70 seconds, a corticomedullary phase at 100 to 120 seconds, and an excretory phase at 7 to 10 minutes. Renal carcinoma is best identified in the nephrographic phase. The various subtypes of RCC can be better appreciated in the corticomedullary phase. The involvement of the pelvicalyceal system can be seen in the excretory phase. The split bolus technique is a newer modification that is currently followed in our institute as well. Conventional CT includes four phases in total that amounts to a high radiation dose. The split bolus technique has allowed a reduction in the number of phases with reduced total radiation dose and comparable imaging quality.

A baseline multiphasic CT is required in all diagnosed cases of RCC. The first step is to determine whether the mass is cystic or solid. If the mass is cystic, depending upon the

complexity of the lesion, it should be classified in one of the Bosniak categories. Bosniak classification, version 2019, is used on a renal mass protocol CT or MRI for predicting the risk of malignancy in cystic renal masses and guides treatment in each category. Any cystic lesion can be classified into one of the five categories namely I, II, IIF, III, and IV. Risk of malignancy increases from category IIF onwards. Bosniak III cysts can be managed with either active surveillance or primary surgery.^{14,16,17} When the attenuation of the renal lesion is between -10 and $+20$ Hounsfield unit (HU), it is likely to be a simple cyst. If the attenuation is greater than 70 HU, it is likely to be a proteinaceous or hemorrhagic cyst. No further investigation is required for Bosniak category 1, II cysts. Bosniak category II F cysts require active surveillance and Bosniak category III and IV cysts should be considered for surgery.¹⁸ If it is solid, it should be characterized as malignant (RCC, metastasis, lymphoma) or benign (angiomyolipoma [AML] or oncocytoma). About 90% of the solid masses are malignant. When the attenuation is between 20 and 70 HU on plain CT, contrast enhancement of greater than 15 to 20HU with less than 5% fat is highly suspicious for RCC.¹⁶

Such lesions mandate urological consultation for possible surgical management. Once the mass is characterized and

labeled to be malignant, further staging is done to decide on the appropriate management. Essential points to consider for the staging of the mass are the size of the mass, the morphology of the mass including complexity, enhancement, and presence of fat, exophytic or endophytic nature of the mass, crossing the polar lines, involvement of PCS, invasion of perinephric fat, amount of perinephric fat, involvement of renal vein/IVC, invasion of adrenal/ surrounding organs, lymphadenopathy, distant metastasis and status of the contralateral kidney. TNM staging (8th edition) has been elaborated in ► **Table 1**.

In patients with the cT1a stage, a chest radiograph is sufficient.¹⁶ Chest CT is recommended in all renal tumors beyond the cT1a stage for detection of lung metastases or mediastinal lymphadenopathy^{12,14} as the lungs are the most common site of distant metastasis.^{19,20} A bone scan is done when the patient has bony pain or elevated alkaline phosphatase. If the patient has neurological symptoms, then brain CE CT or CE MRI is done to rule out metastasis. MRI is also recommended in asymptomatic patients with metastatic RCC.^{14,21}

Multiparametric MRI serves as a complementary tool in the evaluation of solid renal masses. Increasingly, MRI is being used as the first modality for better characterization of

Table 1 TNM staging (8th edition)

T—Primary tumor
· T1—tumor < 7 cm or less in greatest dimension, limited to the kidney
o T1a: tumor confined to kidney, <4 cm
o T1b: tumor confined to kidney, >4 cm but <7 cm
· T2: limited to kidney >7 cm
o T2a: tumor confined to kidney, >7 cm but not >10 cm
o T2b: tumor confined to kidney, >10 cm
· T3: tumor extension into major veins or perinephric tissues, but not into ipsilateral adrenal gland or beyond Gerota fascia
o T3a: T3a tumor extends into the renal vein or its segmental branches, or tumor invades the pelvicalyceal system or tumor invades perirenal and/or renal sinus fat (peripelvic fat), but not beyond Gerota fascia
o T3b: Tumor extends into the vena cava below diaphragm
o T3c: T3c tumor extends into vena cava above the diaphragm or invades the wall of the vena cava
· T4: Tumor invades beyond Gerota fascia (including contiguous extension into the ipsilateral adrenal gland)
N—Regional lymph nodes
· NX regional lymph nodes cannot be assessed
· N0: no nodal involvement
· N1: metastatic involvement of regional lymph node(s)
M
· M0: no distant metastases
· M1: distant metastases
Stage groupings
Stage I T1 N0 M0
Stage II T2 N0 M0
Stage III T3 N0 M0 T1, T2, T3 N1 M0
Stage IV T4 Any N M0 Any T Any N M1

small renal masses, complex renal cysts, evaluation of tumor thrombus, and as a problem-solving modality in the differentiation of indeterminate renal masses diagnosed on CECT, for example, in cases of hemorrhagic cysts and papillary RCC. It is helpful in the characterization of the renal mass in case it is indeterminate on CT.^{22,23} A minute amount of fat can be better appreciated in MRI than CT. Multiparametric MRI is preferable due to increased detection of small areas of subtle soft tissue enhancement with the added advantage of using subtraction techniques. It is also advocated in patients with allergy to CT contrast agents and in young or pregnant patients (where radiation exposure should be avoided).^{12,24} Due to excellent soft tissue resolution, plain MRI should be done in cases when both CT and MRI contrast agents are contraindicated.²⁵ The standard MRI protocol done for renal mass includes T1-weighted (T1W), T2W, diffusion-weighted imaging, In and opposed phase, precontrast, and postcontrast Volumetric interpolated breath-hold examination (VIBE) images. Multiparametric MRI can be used to calculate clear cell likelihood score in small renal masses that denotes the likelihood of a renal mass is clear cell RCC.¹⁶

Further subtyping of RCC can be done based on their imaging characteristics. Clear cell renal cell carcinoma (cRCC) constitutes 65 to 70% of all cases of RCC.²⁶ The cRCC on imaging appears a large heterogenous encapsulated mass with areas of necrosis and intracytoplasmic fat. It is an intensely enhancing mass that shows steep enhancement in the corticomedullary and nephrographic phase with washout in the delayed phase (→ Fig. 1). Papillary carcinoma, on the other hand, constitutes 10 to 15% of all RCCs.²⁶ These are peripheral-based, encapsulated, homogeneous masses having low signal on the T2W sequence. The enhancement is slow and less as compared with the cRCC in all the phases (→ Fig. 2). Chromophobe RCC is the least common of the

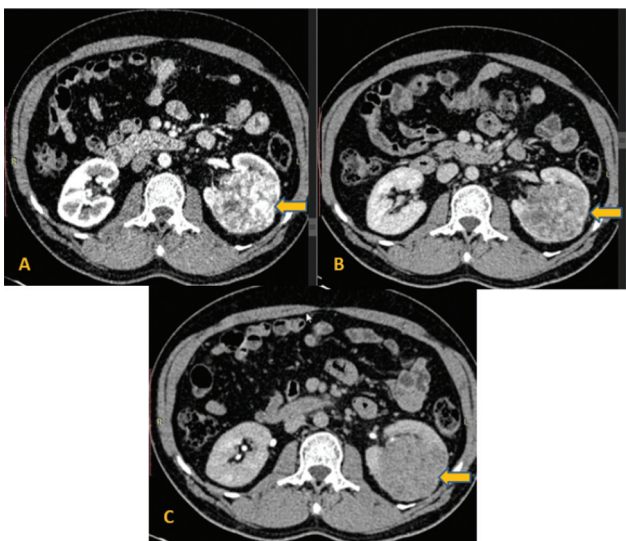

Fig. 1 Multiphase computed tomography axial images of the abdomen show an exo-endophytic mass arrow in the left kidney, showing marked enhancement in the corticomedullary phase (A) with relative washout in the nephrographic (B) and delayed phases (C). Diagnosis of clear cell renal cell carcinoma was made, confirmed on postsurgical histopathology.

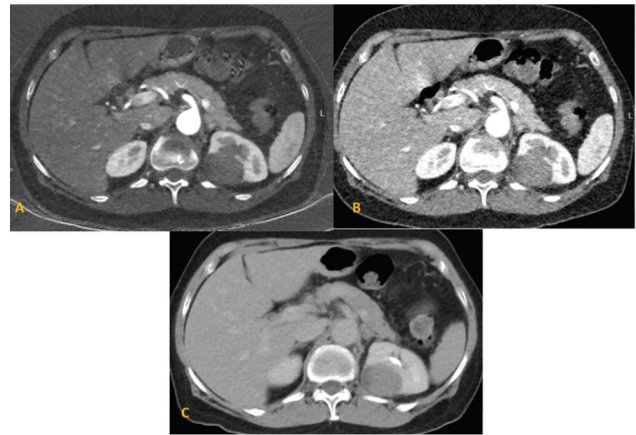

Fig. 2 Multiphase computed tomography axial images of the abdomen show an exo-endophytic mass in the right kidney, showing hypoenhancement in the corticomedullary phase (A) nephrographic (B), and delayed phases (C). Diagnosis of papillary renal cell carcinoma was made, confirmed on histopathology.

three, constituting 6 to 11% among all the RCCs.²⁷ These are also peripheral-based, may show a pseudocapsule, and are fairly large. Postcontrast images show moderate wash-in and washout contrast. A central area of necrosis may be present which can show segmental inversion.²⁸

Key imaging mimics of RCC are oncocytoma and fat-poor AML.¹⁶ Due to their hypervascular nature, they are often confused with RCC due to which the patient unnecessarily undergoes surgical treatment.²⁹ Fat-rich AML is easy to diagnose with fat as the major component. They are hyperechoic on US and the fat component in the mass shows low attenuation (<10 HU). However, it is the lipopenic variety of AML (5%) that poses a diagnostic dilemma. Subtle points of differentiation from RCC include the homogenous nature of the mass, iso to hyperechoic on US, hyperdense on non-contrast CT, no calcification (common in RCC), T2W hypointense (RCC is T2W heterogenous hyperintense) and has rapid washout or persistent delayed enhancement on post-contrast study.^{30,31} Second common benign neoplasm of the kidney is the oncocytoma that closely resembles chromophobe variety of RCC. Oncocytoma usually occurs in elderly patients, and are well-defined, homogenous masses, showing stellate scar with spoke wheel enhancement and segmental enhancement inversion on postcontrast images in different phases.³²

In the pediatric age group, the most common tumor of the kidney (~80% cases) is Wilms tumor having a good prognosis.³³ It presents as a large heterogenous mass with hemorrhage and necrosis and infrequent areas of calcification. One should always look for multifocal/ bilateral disease (in hereditary syndromes), an extension of the mass into vascular structures, invasion of surrounding structures, lymphadenopathy, ascites, and distant metastasis.²¹

Positron Emission Tomography

Positron emission tomography (PET) is not recommended for the staging of RCC. 18F-fluoro-2-deoxy-2-d-glucose, the

substrate utilized for PET imaging, is excreted through the kidneys. The renal mass may fallaciously get obscured. The primary role of PET is in the re-evaluation of RCC post-treatment and also to detect recurrent or metastatic disease.³⁴ Quantitative PET helps evaluate the grade of the tumor, thereby helping in prognostication.³⁵

Synoptic reporting formats for radiograph, US, CT, MRI, PET-CT scan are provided in ► **Table 2**. Also, a concise imaging algorithm for renal mass has been detailed in ► **Fig. 3**.

Renal Biopsy

A renal mass biopsy is not required for preoperative diagnosis in all cases. Only if the solid mass is suspected to be metastatic, inflammatory, infectious, or hematological, then a biopsy should be performed. A biopsy may not be done for elderly patients who are not fit for surgery and will be managed conservatively. Also, in young patients who are reluctant to conservative management if the biopsy does not show malignancy, a biopsy can be avoided.

Hereditary RCC constitutes around 4 to 6% of all cases of RCC. A high degree of suspicion should be kept when the patient presents at a young age with multiple RCCs and has a family history of RCC. The principle of management in such cases is to preserve as much renal parenchyma and hence nephron-sparing surgeries are preferred. Active surveillance and screening of other family members are also suggested.

Principles of Management

RCC is primarily a surgical disease. Despite immune-based and targeted therapy, a cure is rarely seen without complete surgical excision.^{36,37} Management depends on the disease extent that is classified into localized, locally advanced, or metastatic.³⁸ The standard of care for localized RCC is surgical resection with the choice of surgical procedure depending upon the extent of disease, age, and comorbidity. For patients with T1 disease (≤ 7 cm), a partial nephrectomy (PN) is recommended if technically feasible. PN is also recommended for T2 disease (> 7 cm limited to the kidney) with a solitary functioning kidney or chronic kidney disease and in bilateral renal tumors. For T2 and T3a disease (involving the perirenal tissues/renal sinus/collecting system/renal vein) and T1 disease not amenable for PN, radical nephrectomy (RN) is the standard of care.³⁹ The cancer-specific survival in organ-confined disease (T1 and T2) is 70 to 90% that drops to 40 to 70% in T3a disease.^{40,41} Both minimally invasive and open approaches to PN and RN are available with the intent being intact removal of the specimen. Patients with inferior vena cava (IVC) thrombus (T3b/T3c) are managed aggressively with RN and IVC thrombectomy with survival rates of 45 to 60%.⁴² T4 disease (extension beyond Gerota fascia or into the adrenals) portends a poorer prognosis with a survival rate of up to 30% and is managed with en bloc surgical excision to achieve negative margins.^{38,43} Adjuvant therapy with systemic targeted agents does not increase overall survival and is currently not recommended for all cases.³⁹ Metastatic RCC carries a poor prognosis (10%

Table 2 Synoptic reporting formats for radiograph, ultrasound, CT, MRI, PET-CT scan

Ultrasound
· Presence of mass lesion
· Size
· Growth rate (if previous imaging done)
· Solid or cystic
· Simple or complex cyst
· Echogenicity of the lesion
· Necrosis
· Axial location
· Craniocaudal location
· Margins of lesion
· Capsule present or absent
· Vascularity on color and spectral doppler—present or absent, if present wave form and velocity
· Extent of the lesion
· Distance to collecting system
· Perinephric extension
· Involvement of surrounding organs
· Renal arterial and venous anatomy
· Renal vein/IVC thrombus
· Whether bland or tumor thrombus
· Tumor thrombus if present extent
· Lymphadenopathy
· Obvious metastases (liver, other abdominal organs)
· Status of opposite kidney
MPCT
· Presence of mass lesion
· Size
· Growth rate (if previous imaging done)
· Solid or cystic
· Bosniak classification if cystic
· Macroscopic fat
· Necrosis
· Presence and degree of enhancement
· Axial location
· Craniocaudal location
· Margins of lesion
· Capsule present or absent
· Extent of the lesion
· Distance to collecting system
· Perinephric extension
· Involvement of surrounding organs
· Renal arterial and venous anatomy
· Renal vein/IVC thrombus

Table 2 (Continued)

Ultrasound
· Whether bland or tumor thrombus
· Tumor thrombus if present extent
· Lymphadenopathy
· Distant metastases (lung, liver, bone)
MRI
· Presence of mass lesion
· Size
· Growth rate (if previous imaging done)
· Solid or cystic
· Bosniak classification if cystic
· Signal on T1W,T2W sequences, diffusion restriction
· Macroscopic fat
· Necrosis
· Microscopic fat
· Presence and degree of enhancement
· Possible histology
· Axial location
· Craniocaudal location
· Margins of lesion
· Capsule present or absent
· Extent of the lesion
· Distance to collecting system
· Perinephric extension
· Involvement of surrounding organs
· Renal arterial and venous anatomy
· Renal vein /IVC thrombus
· Whether bland or tumor thrombus
· Tumor thrombus if present extent
· Caval wall invasion
· Lymphadenopathy
· Distant metastases (lung, liver, bone)
PET-CT with IV contrast:
Presence of mass lesion
Size
FDG avid
SUVmax
Solid or cystic
Necrosis
Presence and degree of enhancement
Axial location
Craniocaudal location
Margins of lesion
Capsule present or absent
Extent of the lesion

(Continued)

Table 2 (Continued)

Ultrasound
Distance to collecting system
Perinephric extension
Involvement of surrounding organs
Renal vein/IVC thrombus
Tumor thrombus
Tumor thrombus if present extent
Lymphadenopathy
Distant metastases (lung, liver, bone)

Abbreviations: FDG, 18F-fluoro-2-deoxy-2-d-glucose; IVC, inferior vena cava; MPCT, multiphase computed tomography; MRI, magnetic resonance imaging; PET-CT, positron emission tomography-computed tomography; SUVmax, maximum standardized uptake value; T1W, T1-weighted.

survival at 5 years) and is primarily managed with targeted systemic therapy.⁴⁴ RN with metastasectomy can be considered in patients with resectable primary and oligometastases, whereas cytoreductive nephrectomy is considered in select patients based on risk stratification.³⁹ Algorithm for RCC management is provided in ►Fig. 4.

Follow-Up Imaging and Management of Recurrent Disease

Surgery is the standard of care for localized RCC with a cancer-specific survival of 70 to 90%.⁴⁰ Although rare, the recurrence rates following radical (RN) and PN are 3 and 2%, respectively.^{45,46} Early diagnosis and management of local recurrences improve survival.⁴⁷ Hence, a risk-stratified approach is recommended for surveillance following surgery considering the stage, surgical procedure, cost, and radiation exposure. Patients are divided into low-risk (T1N0) and moderate-to-high-risk categories (T2-T4N0 or N1). For low-risk disease, a baseline abdominal scan (CT or MRI) at 3 to 12 months is recommended. If the baseline scan is negative, yearly repeat imaging for 3 years is done for cases who underwent a PN. Further imaging after a negative baseline scan for patients who underwent an RN is performed at the discretion of the surgeon. A yearly chest X-ray for 3 years is recommended in addition. For moderate- and high-risk diseases, a more intensive protocol is recommended. A baseline abdominal scan (CT/MRI) at 3 to 6 months followed by repeat imaging 6 monthly for 3 years and annually thereafter up to year 5 is optimal. Chest imaging with CT is also done at the same interval for up to 5 years. Further imaging of the abdomen and chest can be done beyond 5 years at the discretion of the clinician.⁴⁸ Local recurrences following PN can be due to incomplete resection, tumor emboli, nodal, or tumor multifocality.⁴⁹ Options include a repeat PN, salvage nephrectomy, thermal ablation, or cryotherapy. Residual renal parenchyma, comorbidities, life expectancy, and tumor prognostic factors are to be considered

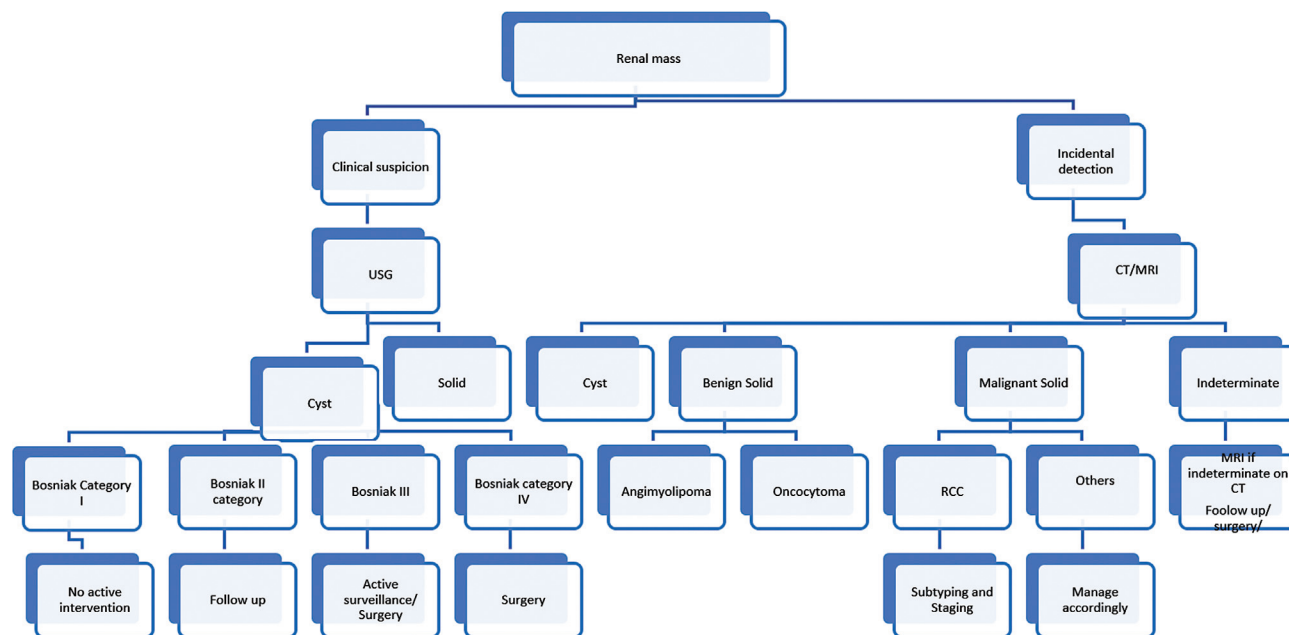

Fig. 3 Imaging algorithm. CT, computed tomography; MRI, magnetic resonance imaging; RCC, renal cell carcinoma; USG, ultrasonography.

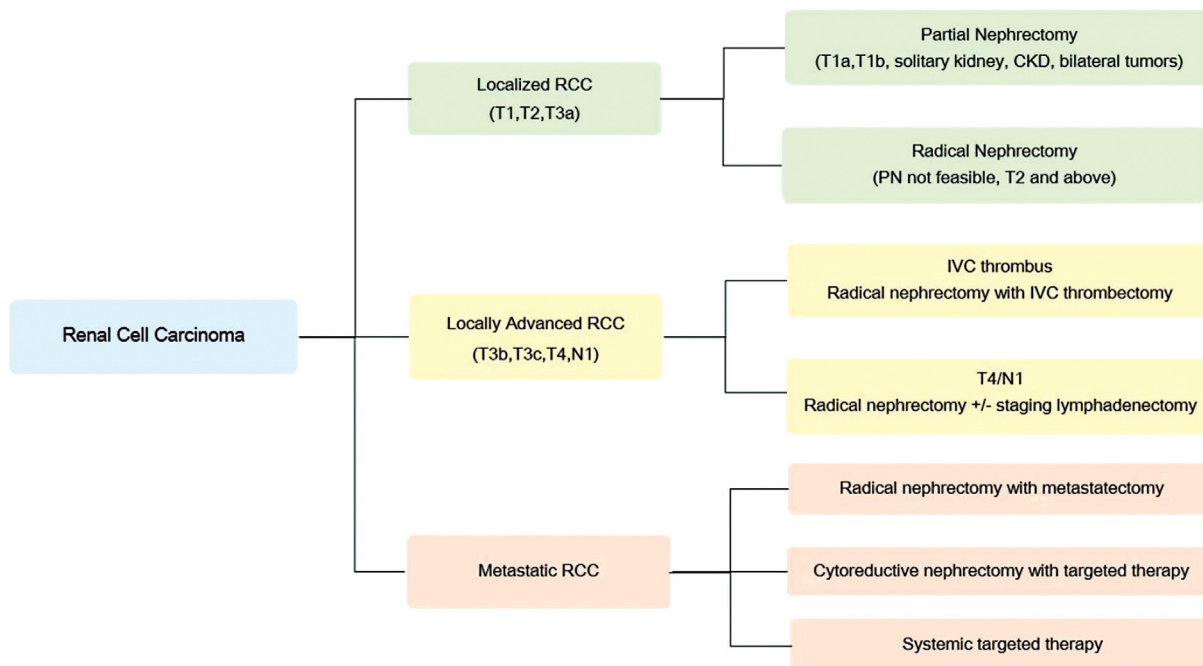

Fig. 4 Algorithm for renal cell carcinoma (RCC) management. CKD, chronic kidney disease; IVC, inferior vena cava.

before offering patients a repeat PN as it is complex and has significant postoperative morbidity (20%). The 5-year survival in these patients was found to be more than 95%.⁵⁰ Following RN, the median time to local recurrence was 20 to 36 months.⁴⁷ Surgical excision with negative margins is the only option associated with improved cancer-specific survival of 63% at 3 years.^{51,52} For patients unfit for surgery, ablative therapies like cryoablation, radiofrequency, or microwave ablation can be tried pending further validation.⁵³ Following metastasec-

omy for local recurrences, adjuvant systemic therapy is recommended and in patients where the recurrence is unresectable, management is focused on palliation in the form of systemic therapy and radiation.³⁹

Summary of Recommendations

- A contrast-enhanced, triple-phase helical CT scan is the preferred imaging study for evaluating renal masses.

- Chest CT should be done for the staging of renal cancers except in cT1a renal tumors.
- A multiparametric MRI can be performed as a problem-solving tool in characterizing indeterminate renal masses.
- The contrast-enhanced US can be helpful in specific cases.
- Characterization of small renal mass and response assessment following targeted therapy for advanced RCC are key challenges for current imaging modalities.

References

- Bray F, Ferlay J, Soerjomataram I, Siegel RL, Torre LA, Jemal A. Global cancer statistics 2018: GLOBOCAN estimates of incidence and mortality worldwide for 36 cancers in 185 countries. *CA Cancer J Clin* 2018;68(06):394–424
- Kabel AM, Zamzami F, Al-Talhi M, Al-Dwila K, Habib R. Renal cell carcinoma: insights into risk factors, diagnosis and management. *J Cancer Research Treatment* 2017;5:15–19
- Padala SA, Barsouk A, Thandra KC, et al. Epidemiology of renal cell carcinoma. *World J Oncol* 2020;11(03):79–87
- Heng DYC, Xie W, Regan MM, et al. Prognostic factors for overall survival in patients with metastatic renal cell carcinoma treated with vascular endothelial growth factor-targeted agents: results from a large, multicenter study. *J Clin Oncol* 2009;27(34):5794–5799
- Ko JJ, Xie W, Kroeger N, et al. The International Metastatic Renal Cell Carcinoma Database Consortium model as a prognostic tool in patients with metastatic renal cell carcinoma previously treated with first-line targeted therapy: a population-based study. *Lancet Oncol* 2015;16(03):293–300
- Bertolotto M, Bucci S, Valentino M, Currò F, Sachs C, Cova MA. Contrast-enhanced ultrasound for characterizing renal masses. *Eur J Radiol* 2018;105:41–48
- Sidhu PS, Cantisani V, Dietrich CF, et al. The EFSUMB guidelines and recommendations for the clinical practice of contrast-enhanced ultrasound (CEUS) in non-hepatic applications: update 2017 (Long Version). *Ultraschall Med* 2018;39(02):e2–e44
- Clevert D-A, Minaifar N, Weckbach S, et al. Multislice computed tomography versus contrast-enhanced ultrasound in evaluation of complex cystic renal masses using the Bosniak classification system. *Clin Hemorheol Microcirc* 2008;39(1-4):171–178
- Cantisani V, Bertolotto M, Clevert D-A, et al. EFSUMB 2020 proposal for a contrast-enhanced ultrasound-adapted Bosniak cyst categorization - position statement. *Ultraschall Med* 2021;42(02):154–166
- Wang ZJ, Nikolaidis P, Khatri G, et al; Expert Panel on Urologic Imaging. ACR Appropriateness Criteria® Indeterminate Renal Mass. *J Am Coll Radiol* 2020;17(11S):S415–S428
- Meloni MF, Bertolotto M, Alberzoni C, et al. Follow-up after percutaneous radiofrequency ablation of renal cell carcinoma: contrast-enhanced sonography versus contrast-enhanced CT or MRI. *AJR Am J Roentgenol* 2008;191(04):1233–1238
- Vikram R, Beland MD, Blafox MD, et al. ACR appropriateness criteria renal cell carcinoma staging. *J Am Coll Radiol* 2016;13(05):518–525
- Li Q, Wang Z, Ma X, Tang J, Luo Y. Diagnostic accuracy of contrast-enhanced ultrasound for detecting bland thrombus from inferior vena cava tumor thrombus in patients with renal cell carcinoma. *Int Braz J Urol* 2020;46(01):92–100
- Ljungberg B, Albiges L, Abu-Ghanem Y, et al. European Association of Urology Guidelines on Renal Cell Carcinoma: the 2022 update. *Eur Urol* 2022;82(04):399–410
- Ward RD, Tanaka H, Campbell SC, Remer EM. 2017 AUA renal mass and localized renal cancer guidelines: imaging implications. *Radiographics* 2018;38(07):2021–2033
- Pedrosa I, Cadreddu JA. How we do it: managing the indeterminate renal mass with the MRI clear cell likelihood score. *Radiology* 2022;302(02):256–269
- Silverman SG, Pedrosa I, Ellis JH, et al. Bosniak classification of cystic renal masses, Version 2019: an update proposal and needs assessment. *Radiology* 2019;292(02):475–488
- Birnbaum BA, Hindman N, Lee J, Babb JS. Renal cyst pseudoenhancement: influence of multidetector CT reconstruction algorithm and scanner type in phantom model. *Radiology* 2007;244(03):767–775
- Lim DJ, Carter MF. Computerized tomography in the preoperative staging for pulmonary metastases in patients with renal cell carcinoma. *J Urol* 1993;150(04):1112–1114
- Mano R, Vertosick E, Sankin AI, et al. Subcentimeter pulmonary nodules are not associated with disease progression in patients with renal cell carcinoma. *J Urol* 2015;193(03):776–782
- Kotecha RR, Flippot R, Nortman T, et al. Prognosis of incidental brain metastases in patients with advanced renal cell carcinoma. *J Natl Compr Canc Netw* 2021;19(04):432–438
- Dilaura M, Quon M, McInnes MDF, et al. Comparison of contrast-enhanced multiphase renal protocol CT versus MRI for diagnosis of papillary renal cell carcinoma. *AJR Am J Roentgenol* 2016;206(02):319–325
- Schieda N, Lim RS, McInnes MDF, et al. Characterization of small (<4cm) solid renal masses by computed tomography and magnetic resonance imaging: current evidence and further development. *Diagn Interv Imaging* 2018;99(7-8):443–455
- Herts BR, Silverman SG, Hindman NM, et al. Management of the incidental renal mass on CT: a white paper of the ACR incidental findings committee. *J Am Coll Radiol* 2018;15(02):264–273
- Krishna S, Schieda N, Pedrosa I, et al. Update on MRI of cystic renal masses including Bosniak Version 2019. *J Magn Reson Imaging* 2021;54(02):341–356
- Cheville JC, Lohse CM, Zincke H, Weaver AL, Blute ML. Comparisons of outcome and prognostic features among histologic subtypes of renal cell carcinoma. *Am J Surg Pathol* 2003;27(05):612–624
- Roy C, Sauer B, Lindner V, Lang H, Saussine C, Jacqmin D. MR imaging of papillary renal neoplasms: potential application for characterization of small renal masses. *Eur Radiol* 2007;17(01):193–200
- Cornelis F, Grenier N. Multiparametric magnetic resonance imaging of solid renal tumors: a practical algorithm. *Semin Ultrasound CT MR* 2017;38(01):47–58
- Tsili AC, Andriotis E, Gkeli MG, et al; Oncologic Imaging Subcommittee Working Group of the Hellenic Radiological Society. The role of imaging in the management of renal masses. *Eur J Radiol* 2021;141:109777. [https://www.ejradiology.com/article/S0720-048X\(21\)00258-8/fulltext](https://www.ejradiology.com/article/S0720-048X(21)00258-8/fulltext) [Internet]
- Yang C-W, Shen S-H, Chang Y-H, et al. Are there useful CT features to differentiate renal cell carcinoma from lipid-poor renal angiomyolipoma? *AJR Am J Roentgenol* 2013;201(05):1017–1028
- Galia M, Albano D, Bruno A, et al. Imaging features of solid renal masses. *Br J Radiol* 2017;90(1077):20170077
- Low G, Huang G, Fu W, Moloo Z, Girgis S. Review of renal cell carcinoma and its common subtypes in radiology. *World J Radiol* 2016;8(05):484–500
- Servaes SE, Hoffer FA, Smith EA, Khanna G. Imaging of Wilms tumor: an update. *Pediatr Radiol* 2019;49(11):1441–1452
- Wang H-Y, Ding H-J, Chen J-H, et al. Meta-analysis of the diagnostic performance of [18F]FDG-PET and PET/CT in renal cell carcinoma. *Cancer Imaging* 2012;12:464–474
- Liu Y. The place of FDG PET/CT in renal cell carcinoma: value and limitations. *Front Oncol* 2016;6:201
- Petrelli F, Coinu A, Vavassori I, et al. Cytoreductive nephrectomy in metastatic renal cell carcinoma treated with targeted therapies: a systematic review with a meta-analysis. *Clin Genitourin Cancer* 2016;14(06):465–472
- Pindoria N, Raison N, Blecher G, Catterwell R, Dasgupta P. Cytoreductive nephrectomy in the era of targeted therapies: a review. *BJU Int* 2017;120(03):320–328

- 38 Amin MB, Greene FL, Edge SB, et al. The Eighth Edition AJCC Cancer Staging Manual: continuing to build a bridge from a population-based to a more "personalized" approach to cancer staging. *CA Cancer J Clin* 2017;67:93–9
- 39 Ljungberg B, Albiges L, Abu-Ghanem Y, et al. European Association of Urology Guidelines on Renal Cell Carcinoma: the 2019 update. *Eur Urol* 2019;75(05):799–810
- 40 Lane BR, Kattan MW. Prognostic models and algorithms in renal cell carcinoma. *Urol Clin North Am* 2008;35(04):613–625, vii.
- 41 Sun M, Vetterlein M, Harshman LC, Chang SL, Choueiri TK, Trinh Q-D. Risk assessment in small renal masses: a review article. *Urol Clin North Am* 2017;44(02):189–202
- 42 Martínez-Salamanca JI, Huang WC, Millán I, et al; International Renal Cell Carcinoma-Venous Thrombus Consortium. Prognostic impact of the 2009 UICC/AJCC TNM staging system for renal cell carcinoma with venous extension. *Eur Urol* 2011;59(01):120–127
- 43 Margulis V, Sánchez-Ortiz RF, Tamboli P, Cohen DD, Swanson DA, Wood CG. Renal cell carcinoma clinically involving adjacent organs: experience with aggressive surgical management. *Cancer* 2007;109(10):2025–2030
- 44 Tran J, Ornstein MC. Clinical review on the management of metastatic renal cell carcinoma. *JCO Oncol Pract* 2022;18(03):187–196
- 45 Campbell SC, Novick AC, Belldegrun A, et al; Practice Guidelines Committee of the American Urological Association. Guideline for management of the clinical T1 renal mass. *J Urol* 2009;182(04):1271–1279
- 46 Lee Z, Jegede OA, Haas NB, et al. Local recurrence following resection of intermediate-high risk nonmetastatic renal cell carcinoma: an anatomical classification and analysis of the ASSURE (ECOG-ACRIN E2805) adjuvant trial. *J Urol* 2020;203(04):684–689
- 47 Thomas AZ, Adibi M, Borregales LD, et al. Surgical management of local retroperitoneal recurrence of renal cell carcinoma after radical nephrectomy. *J Urol* 2015;194(02):316–322
- 48 Donat SM, Diaz M, Bishoff JT, et al. Follow-up for clinically localized renal neoplasms: AUA guideline. *J Urol* 2013;190(02):407–416
- 49 Antonelli A, Furlan M, Tardanico R, et al. Features of ipsilateral renal recurrences after partial nephrectomy: a proposal of a pathogenetic classification. *Clin Genitourin Cancer* 2017;15(05):540–547
- 50 Johnson A, Sudarshan S, Liu J, Linehan WM, Pinto PA, Bratslavsky G. Feasibility and outcomes of repeat partial nephrectomy. *J Urol* 2008;180(01):89–93, discussion 93
- 51 Marchioni M, Sountoulides P, Furlan M, et al. Management of local recurrence after radical nephrectomy: surgical removal with or without systemic treatment is still the gold standard. Results from a multicenter international cohort. *Int Urol Nephrol* 2021;53(11):2273–2280
- 52 Itano NB, Blute ML, Spotts B, Zincke H. Outcome of isolated renal cell carcinoma fossa recurrence after nephrectomy. *J Urol* 2000;164(02):322–325
- 53 Ierardi AM, Carnevale A, Rossi UG, et al. Percutaneous microwave ablation therapy of renal cancer local relapse after radical nephrectomy: a feasibility and efficacy study. *Med Oncol* 2020;37(04):27