



A Rare Case of Fallopian Tube Metastasis Presenting as a Solitary Breast Mass

Swati Sharma¹  Rebekah Padilla¹ Noor Marji² Smita Sharma¹

¹Department of Radiology, University of Florida, College of Medicine, Jacksonville, Florida, United States

²Department of Pathology, University of Florida, College of Medicine, Jacksonville, Florida, United States

Address for correspondence Swati Sharma, MD, 267 Old Bluff Drive, Ponte Vedra, FL 32081, United States
(e-mail: swati.sharma@jax.ufl.edu).

Indian J Radiol Imaging 2023;33:274–277.

Abstract

Metastases to the breast from a nonmammary primary are rare. Primary fallopian tube carcinoma is one of the rarest malignancies of the female genital tract. Therefore, breast metastases from primary fallopian tube carcinoma are considered extremely rare.

In this article, we shared the case of serous carcinoma of fallopian tube with metastasis to an intramammary lymph node, presenting as a solitary breast mass. On initial staging ¹⁸F-fluorodeoxyglucose (FDG) positron emission tomography/computed tomography for this patient with serous carcinoma of fallopian tube, a solitary FDG avid breast mass was found, along with FDG avid multistation nodes. The breast mass was evaluated with diagnostic mammogram and ultrasound and eventually biopsy of this mass revealed metastatic lymph node from carcinoma of fallopian tube origin.

Keywords

- ▶ breast
- ▶ metastases
- ▶ fallopian tube
- ▶ cancer

Case Presentation

A 64-year-old female presented with 3 months onset of right-sided pelvic pain. Pelvic ultrasound showed a right adnexal mass (▶ **Fig. 1**), with the right ovary not identified separately. Magnetic resonance imaging of pelvis (▶ **Figs. 2 and 3**) revealed that the right adnexal mass was external iliac chain nodal mass. Both ovaries were atrophic. CA 125 tumor marker was elevated, measuring 203 units/mL. Right iliac node biopsy demonstrated metastatic poorly differentiated adenocarcinoma of Mullerian primary.

Subsequently, hysterectomy, bilateral salpingo-oophorectomy, and pelvic node dissection was performed, and surgical pathology demonstrated high-grade serous carcinoma in both fallopian tubes and pelvic nodes. The tumor cells were immunoreactive for CK7, PAX8, P53, WT1, and P16 supporting serous carcinoma (▶ **Fig. 4**). The presence of serous

intraepithelial carcinoma and tubal involvement supported fallopian tube origin.

¹⁸F-fluorodeoxyglucose (FDG) positron emission tomography/computed tomography (PET/CT) for staging demonstrated FDG avid enlarged right external iliac, and peri-aortic nodes. A 1 cm FDG avid posteromedial left breast mass was also noted (▶ **Figs. 5 and 6**).

Diagnostic mammogram did not demonstrate the breast mass due to its far posterior location. Targeted breast ultrasound demonstrated a 1.1 cm hypoechoic left breast mass with indistinct margins at 7 o' clock, 5 cm from the nipple (▶ **Fig. 7**), Breast Imaging Reporting And Data System: 4, suspicious, with recommendation for biopsy. Ultrasound-guided biopsy of the breast mass (▶ **Figs. 8 and 9**) revealed metastatic poorly differentiated carcinoma of primary Mullerian origin involving a lymph node, with tumor profile

article published online
January 31, 2023

DOI <https://doi.org/10.1055/s-0043-1761251>.
ISSN 0971-3026.

© 2023. Indian Radiological Association. All rights reserved.

This is an open access article published by Thieme under the terms of the Creative Commons Attribution-NonDerivative-NonCommercial-License, permitting copying and reproduction so long as the original work is given appropriate credit. Contents may not be used for commercial purposes, or adapted, remixed, transformed or built upon. (<https://creativecommons.org/licenses/by-nc-nd/4.0/>)

Thieme Medical and Scientific Publishers Pvt. Ltd., A-12, 2nd Floor, Sector 2, Noida-201301 UP, India



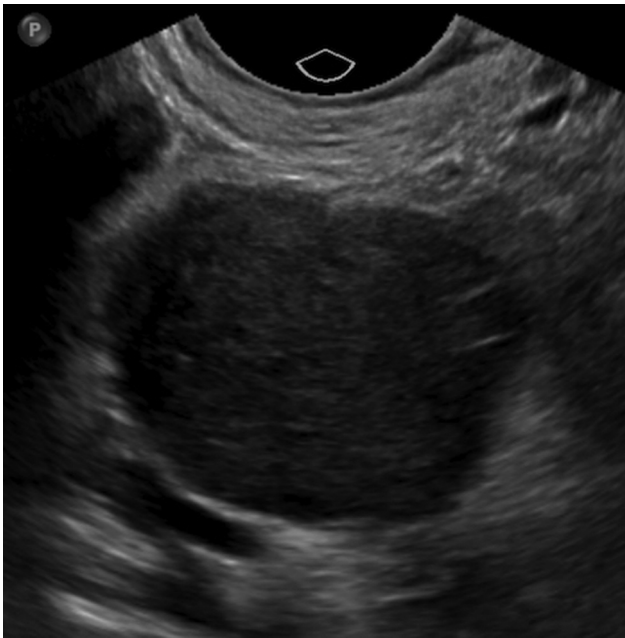

Fig. 1 Transvaginal pelvic ultrasound demonstrated a solid hypoechoic right adnexal mass measuring approximately $2.6 \times 3.9 \times 3.3$ cm. Right ovary was not seen separately from the mass.

positive for WT1, and PAX8 (►Fig. 10). Since initiating chemotherapy, ^{18}F -FDG PET/CT has shown decrease in size and FDG avidity of all nodes, including resolution of FDG avidity in the breast mass (►Fig. 11).

Discussion

Primary fallopian tube carcinoma (PFTC) is rare, representing around 1% of gynecologic malignancies.¹ In 2014, revised International Federation of Gynecology and Obstetrics staging incorporated ovarian, fallopian tube, and peritoneal cancers into a common group, called “Mullerian carcinomas,” due to considerable overlap in origin and histology. Metastases of these Mullerian carcinomas commonly go to the peritoneal cavity, inguinal, and para-aortic

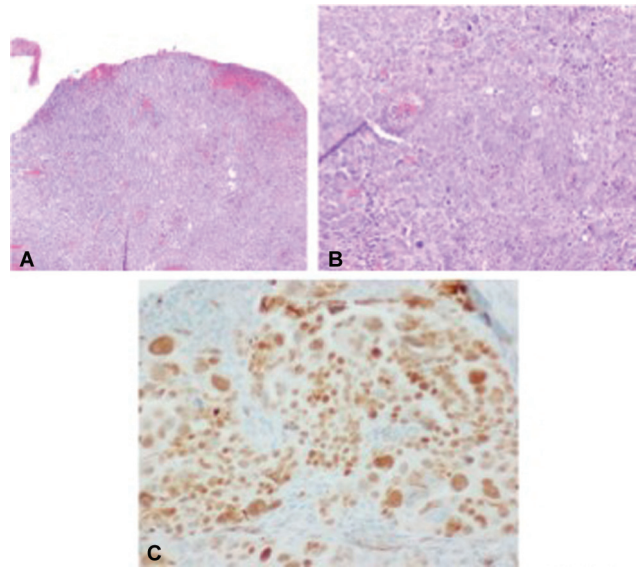

Fig. 4 Medium-power view (A) and high-power view (B) of serous carcinoma of the fallopian tube. WT1 immunostain demonstrates nuclear immunoreactivity in the tumor cells (C).

nodes² with breast metastases being extremely rare.^{3–5} From review of literature, our case is the fourth documented case of breast metastasis from PFTC, with previous cases reported by Fishman et al in 1994, Papakonstatinou et al in 2009, and Buyukkurt et al also in 2009.^{3,6,7} All reported cases of PFTC with breast metastasis vary in their presentation, with the unifying factor being advanced stage at diagnosis.

Nonmammary metastasis to the breast is rare. It is important to differentiate primary breast cancer and breast metastasis presenting as a solitary breast mass, due to significant implications on treatment and prognosis. On imaging, breast metastases present as single or multiple round masses with circumscribed margins.⁸ The final diagnosis depends on immunohistochemical results. Mullerian carcinomas are positive for PAX8 and WT1 for both primary tumor and metastasis.⁸



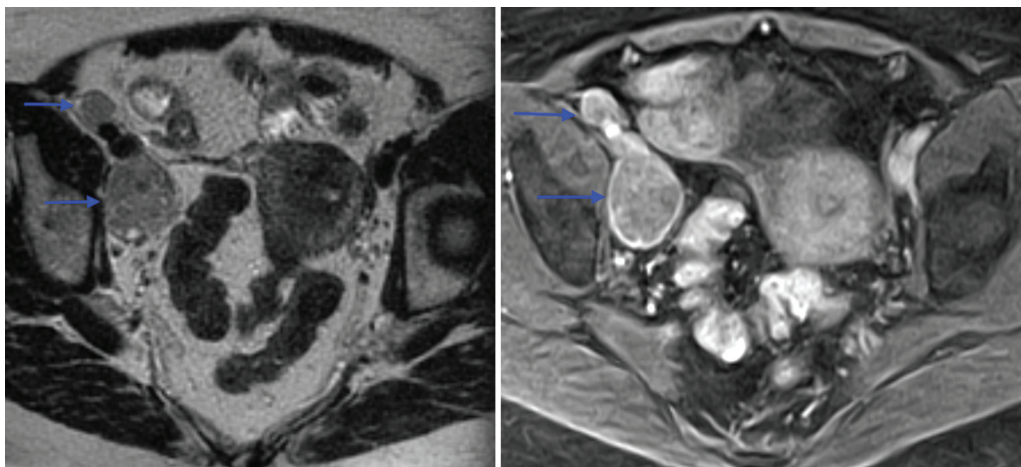

Figs. 2, 3 Magnetic resonance imaging pelvis (►Fig. 2—axial T2-weighted image and ►Fig. 3—axial post-contrast venous phase image) demonstrated right external iliac chain nodal masses (blue arrow), largest measuring $3.3 \times 2.8 \times 5.1$ cm. Both ovaries were atrophic.



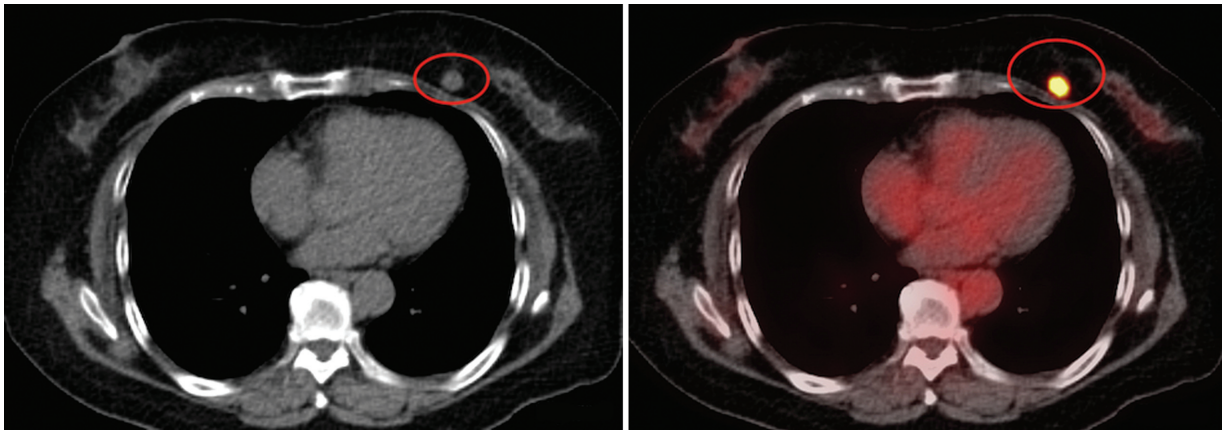

Figs. 5, 6 ^{18}F -fluorodeoxyglucose positron emission tomography-computed tomography study demonstrated fluorodeoxyglucose avid 1 cm posteromedial left breast mass (red circle).

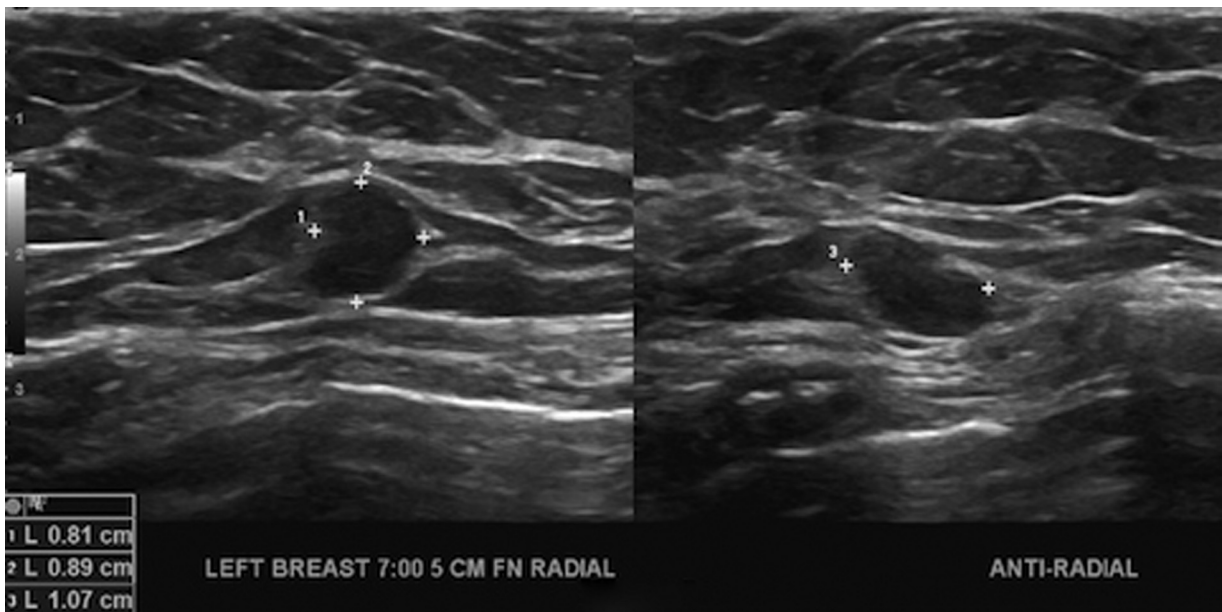

Fig. 7 Targeted left breast ultrasound demonstrated a hypoechoic solid mass with indistinct margins, measuring $0.8 \times 0.9 \times 1.1$ cm, at 7:00, 5 cm from the nipple.



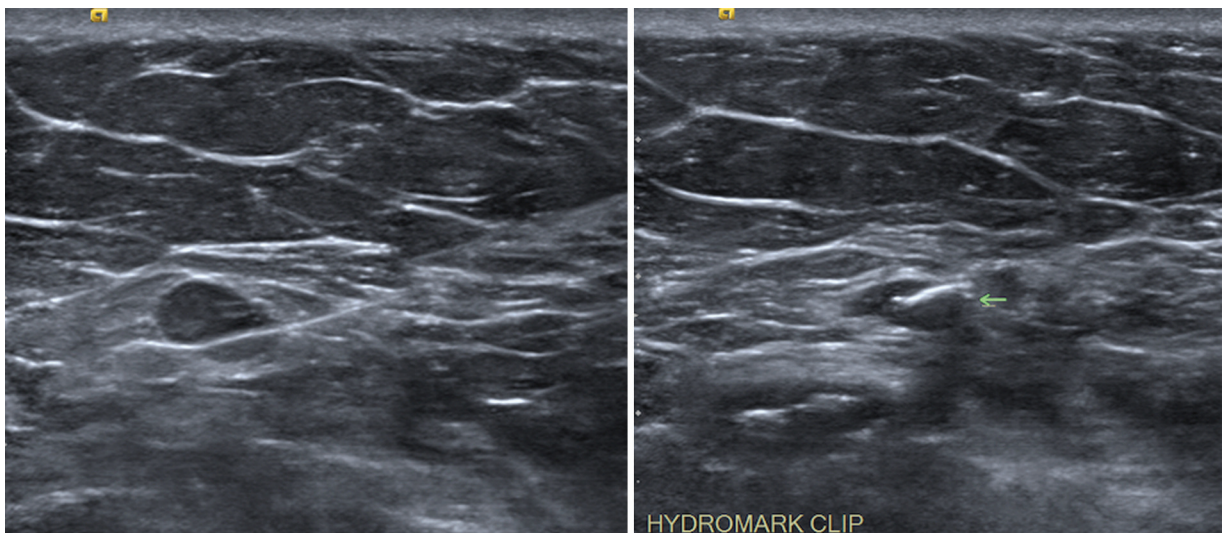

Figs. 8, 9 Ultrasound-guided left breast biopsy of the suspicious mass at 7:00, 5 cm from the nipple performed (\rightarrow Fig. 8) with appropriate placement of HydroMark clip (\rightarrow Fig. 9).

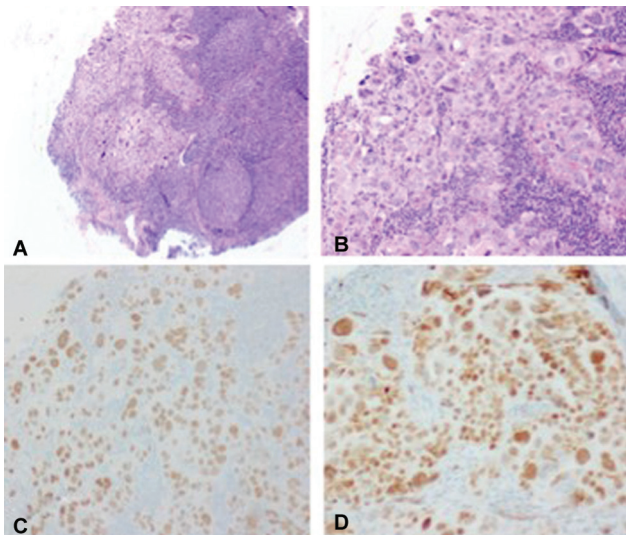

Fig. 10 Low power (A) and high power (B) views of breast biopsy specimen demonstrate high-grade metastatic serous carcinoma involving lymphoid tissue. PAX8 (C) and WT1 (D) immunostains demonstrate nuclear immunoreactivity, supporting tubal origin.

Conclusion

Our case highlights that breast metastasis remains an important differential in a patient with known primary cancer and a breast mass. Atypical cancer metastases, including breast metastasis from Mullerian cancers, may be encountered more frequently, due to prolonged survival and advances in imaging and treatment. It is, therefore, important to document and share unique presentations of these metastatic Mullerian cancers.

Conflict of Interest

None declared.

References

- 1 Shaaban AM, Rezvani M. Imaging of primary fallopian tube carcinoma. *Abdom Imaging* 2013;38(03):608–618



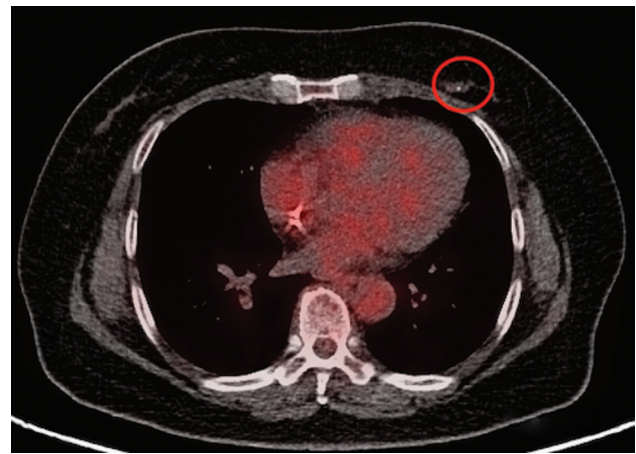

Fig. 11 Post-chemotherapy ^{18}F -fluorodeoxyglucose positron emission tomography-computed tomography study demonstrates the posteromedial left breast mass with a biopsy clip (red circle) and without any fluorodeoxyglucose uptake.

- 2 Berek JS, Renz M, Kehoe S, Kumar L, Friedlander M. Cancer of the ovary, fallopian tube, and peritoneum: 2021 update. *Int J Gynaecol Obstet* 2021;155(Suppl 1):61–85
- 3 Papakonstantinou K, Antoniou A, Palialexis K, Politi E, Karvouni E, Fotiou S. Fallopian tube cancer presenting as inflammatory breast carcinoma: report of a case and review of the literature. *Eur J Gynaecol Oncol* 2009;30(05):568–571
- 4 Recine MA, Deavers MT, Middleton LP, Silva EG, Malpica A. Serous carcinoma of the ovary and peritoneum with metastases to the breast and axillary lymph nodes: a potential pitfall. *Am J Surg Pathol* 2004;28(12):1646–1651
- 5 Eken MK, Kaygusuz EI, Temizkan O, İlhan G, Çöğendez E, Karateke A. Occult serous carcinoma of fallopian tube presenting as supraclavicular lymphadenopathy. *Taiwan J Obstet Gynecol* 2016;55(03):450–452
- 6 Fishman A, Steel BL, Girtanner RE, Kaplan AL. Fallopian tube cancer metastatic to the breast. *Eur J Gynaecol Oncol* 1994;15(02):101–104
- 7 Buyukkurt S, Vardar MA, Zeren H, Guzel B, Tuncer I. Fallopian tube carcinoma metastatic to the pericardium and breast. *Eur J Gynaecol Oncol* 2009;30(03):335–337
- 8 Zhou S, Yu B, Cheng Y, et al. [Metastases to the breast from non-mammary malignancies: a clinicopathologic study of 28 cases]. *Zhonghua Bing Li Xue Za Zhi* 2014;43(04):231–235 [in Chinese]