

The history behind ALS type 8: from the first phenotype description to the discovery of VAPB mutation

A história por detrás da ELA tipo 8: da primeira descrição do fenótipo à descoberta da mutação VAPB

Luiz Eduardo NOVIS¹, Mariana SPITZ², Hélio A. G. TEIVE³

ABSTRACT

Over the past 68 years, the Finkel type late-onset adult autosomal dominant spinal muscular atrophy (SMA) that is allelic with amyotrophic lateral sclerosis-8 (ALS8) gained a genotype-phenotype correlation among the motor neuron diseases through the work of groups led by Zatz and Marques Jr.

Keywords: Spinal muscular atrophy, amyotrophic lateral sclerosis, ALS8, VAPB gene.

RESUMO

Nos últimos 68 anos, a atrofia muscular espinhal (AME), autossômica dominante, de início tardio, em adultos, conhecida como doença de Finkel, que é alélica com esclerose lateral amiotrófica tipo 8 (ELA8), ganhou uma correlação fenotípica e genotípica dentre as doenças do neurônio motor, a partir da colaboração dos grupos de Zatz e Marques Jr.

Palavras-chave: Atrofia muscular espinhal, esclerose lateral amiotrófica, ELA8, gene VAPB.

INTRODUCTION

Motor neuron diseases (MND) encompass several neurological disorders characterized by progressive degeneration of the corticospinal tract, anterior horn cells of the spinal cord, and motor neurons of brainstem¹. The main progressive and neurodegenerative disease in this group with adult onset is amyotrophic lateral sclerosis (ALS), which results in progressive loss of function of the upper and lower motor neurons of the brain, brainstem, and spinal cord, leading to atrophy and fatal motor paralysis^{1,2}. Survival rate in most patients is two to five years^{2,3}. Jean-Martin Charcot first described this disease in 1874, after correlating a series of cases that occurred from 1865 to 1869⁴. After 146 years of description, knowledge on ALS has expanded greatly with the discovery of biomarkers, genes, and new phenotypes^{2,3}. Approximately 10% of ALS cases are hereditary^{2,3}. More than 20 genes associated with ALS have been identified so far, starting with mutation of the

Cu/Zn superoxide dismutase gene (SOD1) in 1993^{2,3,5,6}. The most recent gene discovery - KIF5A/ALS 25 (kinesin family member 5A) - in 2018 also has an autosomal dominant inheritance pattern⁵. Along with the SOD1 mutation, mutations in the C9orf72, FUS, and TARDBP genes are most frequently associated with ALS^{2,3,5,6}. Meanwhile, spinal muscular atrophy (SMA) is the most common group of inherited motor neuronopathies, and also the second most common autosomal recessive disorder in clinical practice⁷. Today, late adult-onset SMA represents an important group of inherited neurodegenerative disorders with different genetic causes, including SMN1-related proximal SMA, Kennedy's disease and Finkel type SMA, an autosomal dominant adult-onset SMA linked to a specific heterozygous pathogenic mutation (p.Pro56Ser) in the VAPB (vesicle-trafficking protein B) gene in chromosome 20q13.32, coding the VAMP-associated membrane protein type B⁷.

¹Universidade Federal do Paraná, Hospital de Clínicas, Programa de Pós Graduação em Medicina Interna, Curitiba PR, Brazil.

²Universidade Estadual do Rio de Janeiro, Hospital Universitário Pedro Ernesto, Serviço de Neurologia, Rio de Janeiro RJ, Brazil.

³Universidade Federal do Paraná, Neurology Service, Internal Medicine Department, Hospital de Clínicas, Curitiba, PR, Brazil.

Luiz Eduardo NOVIS  <https://orcid.org/0000-0003-1479-2953>; Mariana SPITZ  <https://orcid.org/0000-0001-7548-2313>; Hélio A. G. TEIVE  <http://orcid.org/0000-0003-2305-1073>

Correspondence: Luiz Eduardo Novis; Email: luizeduardonovis@hotmail.com.br.

Conflict of interest: There is no conflict of interest to declare.

Author's contributions: LEN: writing - original draft, review and editing; review of literature; MS: writing - review and editing; HAGT: conceptualization; writing - review and editing.

Received on November 26, 2020; Received in its final form on January 19, 2021; Accepted on February 02, 2020.

FINKEL'S CONTRIBUTION TO DESCRIBING A LATE-ONSET NEURODEGENERATIVE LOWER MND

In 1962, Nunjo Finkel (Figure 1), a renowned Brazilian neurologist, described a series of four cases of patients in the same family with an atypical manifestation of MND, which he classified as a "late pseudomyopathic form of heredo-familial progressive muscle atrophy"⁸. The cases originated in the southeastern Brazilian town of Guarani, in the state of Minas Gerais. All patients presented with slowly progressive atrophy and proximal weakness associated with low back lordosis, abdominal bulge, and postural tremor⁸ (Figure 2). Finkel insightfully noticed that the atrophy of these cases was neurogenic in origin rather than myogenic, due to the significant fasciculation that was present, and initially attributed an autosomal recessive inheritance pattern⁸. (Figure 3) Later, in 1982, Richieri-Costa et. al.⁹ described two other families with 80 individuals affected with the same atrophy phenotype described by Finkel. Although this could not be confirmed, an ancestral correlation was suggested considering that the disease was extremely rare outside Brazil, the phenotypes were identical, and the two families came from the same rural area in Brazil⁹. The paper also refuted the possibility that inheritance was autosomal recessive. It stated that, in fact, it was autosomal dominant.⁹ In addition, Richieri-Costa described other less common symptoms, such as cramps and myotonic phenomena⁹. From this work, the disease Finkel described

in 1962 became known as Finkel type late-onset autosomal dominant spinal muscular atrophy (MIM #18980), considered a familial motor neuron disease with an absolutely higher frequency in the southeastern region of Brazil.^{6,8,10}

DISCOVERY OF THE VAPB MUTATION IN BRAZILIAN PATIENTS – THE CONTRIBUTION FROM THE UNIVERSITY OF SÃO PAULO (USP)

Almost 40 years after Finkel's description, Nishimura et al. (of the group led by Dr Mayana Zatz) described the P56S mutation in a highly conservative domain of the VAPB (vesicle-trafficking protein B) gene in 24 individuals from seven families affected by motor neuron disease¹¹ (Figure 4). Of these individuals, three families (eight patients) had the phenotype described by Finkel (late-onset SMA). The other families had distinct phenotypes, such as atypical ALS (with the presence of essential tremor) and typical ALS (clinically severe, with rapid progression)¹¹. This type of genetically determined ALS was later defined as ALS8, a rare autosomal dominant subtype of familial ALS (FALS) originally identified in Brazilian families. Zatz's group found wide phenotypic heterogeneity related to the mutation, including within the families, broadening the clinical spectrum of the disease and expanding knowledge on the pathophysiological aspects of and potential treatments for this disease¹¹. In 2005, Nishimura et al. evaluated eight

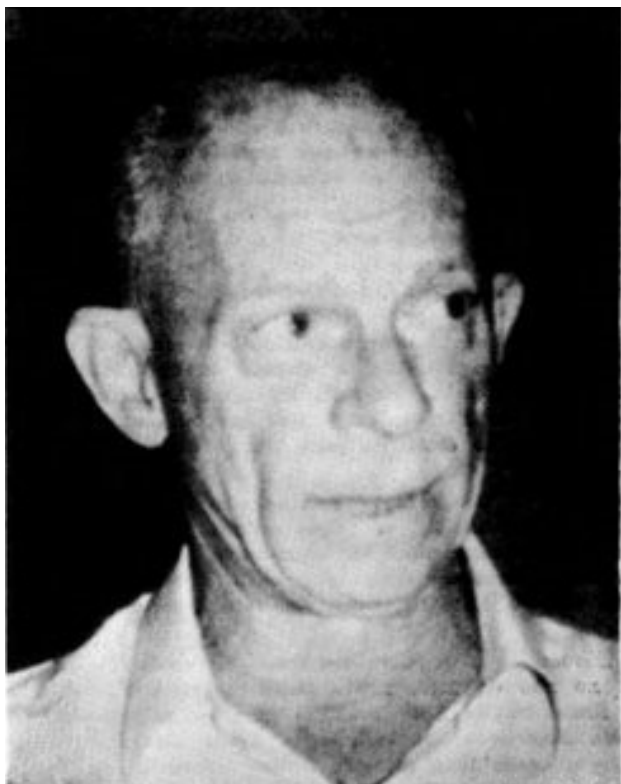

Figure 1. Nunjo Finkel (1926-1992). (Extracted from In Memoriam. Arq. Neuropsiquiatr. 1992 Set;50(3))

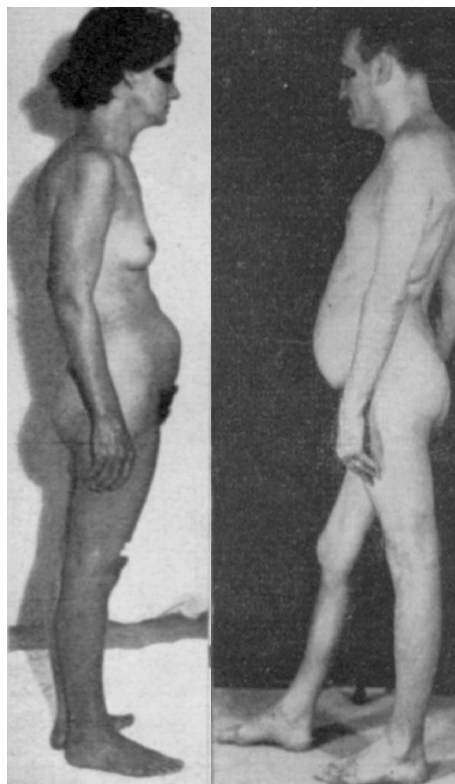

Figure 2. Finkel's patients with SMA, with abdominal protusion and low back lordosis. (Extracted from reference 8)

A Mutation in the Vesicle-Trafficking Protein VAPB Causes Late-Onset Spinal Muscular Atrophy and Amyotrophic Lateral Sclerosis

Agnes L. Nishimura,¹ Miguel Mitne-Neto,¹ Helga C. A. Silva,^{1,2} Antônio Richieri-Costa,³ Susan Middleton,⁴ Duilio Cascio,⁵ Fernando Kok,¹ João R. M. Oliveira,¹ Tom Gillingwater,⁴ Jeanette Webb,⁴ Paul Skehel,⁴ and Mayana Zatz¹

¹Human Genome Research Center, Department of Biology, Biosciences Institute, São Paulo University, and ²Anesthesiology, Pain, and Intensive Care Department, Medical School of the Federal University of São Paulo, São Paulo; ³Genetics Service, Hospital of Rehabilitation of Craniofacial Anomalies, São Paulo University, Bauru, Brazil; ⁴Division of Neuroscience, University of Edinburgh, Edinburgh; and ⁵Institute for Genomics and Proteomics, Molecular Biology Institute, University of California–Los Angeles Department of Energy (UCLA-DOE), Los Angeles

Motor neuron diseases (MNDs) are a group of neurodegenerative disorders with involvement of upper and/or lower motor neurons, such as amyotrophic lateral sclerosis (ALS), spinal muscular atrophy (SMA), progressive bulbar palsy, and primary lateral sclerosis. Recently, we have mapped a new locus for an atypical form of ALS/MND (atypical amyotrophic lateral sclerosis [ALS8]) at 20q13.3 in a large white Brazilian family. Here, we report the finding of a novel missense mutation in the vesicle-associated membrane protein/synaptobrevin-associated membrane protein B (VAPB) gene in patients from this family. Subsequently, the same mutation was identified in patients from six additional kindreds but with different clinical courses, such as ALS8, late-onset SMA, and typical severe ALS with rapid progression. Although it was not possible to link all these families, haplotype analysis suggests a founder effect. Members of the vesicle-associated proteins are intracellular membrane proteins that can associate with microtubules and that have been shown to have a function in membrane transport. These data suggest that clinically variable MNDs may be caused by a dysfunction in intracellular membrane trafficking.

Figure 4: Zatz's group contribution: The discovery of the VAPB gene that causes SMA and ALS8.¹¹

families (over 1,500 individuals) in whom 220 members were affected, and confirmed the presence of the P56S mutation in the VAPB gene¹⁰. Most of the families were of Portuguese-Brazilian ancestry, and one of African-Brazilian descent. The authors used haplotype analysis to confirm a common founder effect 23 generations ago, consistent with the Portuguese colonization of Brazil¹⁰.

CONTRIBUTIONS BY THE DEPARTMENT OF NEUROLOGY AT THE RIBEIRÃO PRETO MEDICAL SCHOOL (USP- RP)

In 2004, Marques Jr. et al. described a large Brazilian family with late-onset, autosomal dominant, proximal and progressive SMA associated with dysautonomic symptoms and severe weakness of the abdominal muscles that resulted in a prominent abdomen¹². The authors identified the localization of this disorder with chromosome 20q13.2-13.3 and called it hereditary motor and autonomic neuropathy 1¹². In the same year, Nishimura et al. defined that a mutation in the vesicle-trafficking protein VAPB causes late-onset spinal muscular atrophy and amyotrophic lateral sclerosis.¹¹ In 2006, Marques et al. (from the Marques Jr. group) assessed 16 members of a Brazilian family affected by a late-onset, autosomal

dominant, progressive, motor and autonomic disorder associated with the presence of a VAPB (Pro56Ser) mutation with a different phenotype of MND¹³. The patients exhibited proximal and axial muscle weakness and atrophy, fasciculations, and cramps associated with abdominal protrusion defined the motor phenotype. These patients also presented with distal tremor as well as autonomic abnormalities, including choking, chronic intestinal constipation, sexual and sudomotor dysfunction¹³. Furthermore, in 2008, the same group described neurophysiological findings for six members of this same family, detailing late-onset, dominant, proximal spinal muscular atrophy with dysautonomia related to the VAPB Pro56Ser mutation¹⁴. The electroneuromyographic findings were consistent with the II motor neuron disorder, and the abdominal muscles were severely affected from a topographical standpoint, which is considered the most frequent clinical tool when the disease initially emerges¹⁴.

CONCLUSION

Contributions from the groups led by Zatz and Marques Jr. on Finkel type late-onset adult autosomal dominant SMA allelic with ALS8 broadened our understanding of motor neuron disease^{8,9,10,11,12,13,14}. More recently, different Brazilian

neurological groups have published studies about ALS8 emphasizing different clinical aspects.¹⁵⁻¹⁹ With each new discovery, ALS and SMA prove to be more complex than previously imagined. Remarkable

advances in neurogenetics are transforming the knowledge generated by these distinguished researchers into hope for disease-modifying treatments in the near future.

REFERENCES

1. Garg N, Park SB, Vucic S, Yiannikas C, Spies J, Howells J, et al. Differentiating lower motor neuron syndromes. *J Neurol Neurosurg Psychiatry*. 2017;88(6): 474-83. <https://doi.org/10.1136/jnnp-2016-313526>
2. Brown RH, Al-Chalabi A. Amyotrophic lateral sclerosis. *N Engl J Med*. 2017;377(2):162-72. <https://doi.org/10.1056/nejmra1603471>
3. Hulisz D. Amyotrophic lateral sclerosis: disease state overview. *Am J Manag Care*. 2018 Aug;24(15 Suppl):S320-6. <https://www.ajmc.com/view/amyotrophic-lateral-sclerosis-disease-state-overview>
4. Goetz CG. Amyotrophic lateral sclerosis: early contributions of Jean-Martin Charcot. *Muscle Nerve*. 2000 Mar;23(3):336-43. [https://doi.org/10.1002/\(sici\)1097-4598\(200003\)23:3<336::aid-mus4>3.0.co;2-l](https://doi.org/10.1002/(sici)1097-4598(200003)23:3<336::aid-mus4>3.0.co;2-l)
5. Chia R, Chiò A, Traynor BJ. Novel genes associated with amyotrophic lateral sclerosis: diagnostic and clinical implications. *Lancet Neurol*. 2018;17(1):94-102. [https://doi.org/10.1016/S1474-4422\(17\)30401-5](https://doi.org/10.1016/S1474-4422(17)30401-5)
6. de Souza PVS, Pinto WBVR, Chieia MAT, Oliveira ASB. Clinical and genetic basis of familial amyotrophic lateral sclerosis. *Arq Neuropsiquiatr*. 2015 Dec;73(12):1026-37. <https://doi.org/10.1590/0004-282x20150161>
7. Arnold WD, Kassam D, Kissel JT. Spinal muscular atrophy: diagnosis and management in a new therapeutic era. *Muscle Nerve*. 2015 Feb;51(2):157-67. <https://doi.org/10.1002/mus.24497>
8. Finkel N: A forma pseudomiopitica tardia da atrofia muscular progressiva heredo-familial. *Arq Neuropsiquiatr*. 1962;20:307-22. <https://doi.org/10.1590/S0004-282X1962000400005>
9. Richieri-Costa A, Rogatko A, Levisky R, Finkel N, Frota-Pessoa O. Autosomal dominant late adult spinal muscular atrophy, type Finkel. *Am J Med Genet*. 1981;9(2):119-28. <https://doi.org/10.1002/ajmg.1320090206>.
10. Nishimura AL, Al-Chalabi A, Zatz M. A common founder for amyotrophic lateral sclerosis type 8 (ALS8) in the Brazilian population. *Hum Genet*. 2005;118(3-4):499-500. <https://doi.org/10.1007/s00439-005-0031-y>
11. Nishimura AL, Mitne-Neto M, Silva HC, Richieri-Costa A, Middleton S, Cascio D, et al. A mutation in the vesicle-trafficking protein VAPB causes late-onset spinal muscular atrophy and amyotrophic lateral sclerosis. *Am J Hum Genet*. 2004;75(5):822-31. <https://doi.org/10.1086/425287>
12. Marques W Jr, Davis MB, Abou-Sleiman PM, Marques VD, Silva WA Jr, Zago MA, et al. Hereditary motor and autonomic neuropathy 1 maps to chromosome 20q13.2-13.3. *Braz J Med Biol Res*. 2004;37(11):1757-62. <https://doi.org/10.1590/s0100-879x2004001100022>
13. Marques VD, Marques Jr. W. Neurophysiological findings of the late-onset, dominant, proximal spinal muscular atrophies with dysautonomia because of the VAPB PRO56SER mutation. *J Clin Neurophysiol*. 2008;25(4):233-5. <https://doi.org/10.1097/wnp.0b013e31817ed219>
14. Marques VD, Barreira AA, Davis MB, Abou-Sleiman PM, Silva WA Jr, Zago MA, et al. Expanding the phenotypes of the PRO56SER VAPB mutation: proximal SMA with dysautonomia. *Muscle Nerve*. 2006;34:731-9. <https://doi.org/10.1002/mus.20657>
15. Dasgupta Y, Golovine K, Nieborowska-Skorska M, Luo L, Matlawska-Wasowska K, Mullighan CG, et al. Characterization of the amyotrophic lateral sclerosis-linked P56Ser mutation of the VAPB gene in southern Brazil. *troph Lateral Scler Frontotemporal Degener*. 2020; 21(3-4): 286-90. <https://doi.org/10.1080/21678421.2020.1738495>
16. Zatz M, Penha-Serrano C, Frota-Pessoa O, Klein D. A malignant form of neurogenic muscular atrophy in adults, with dominant inheritance. *J Genet Hum*. 1971;19:337-54.
17. Oliveira D, Morales-Vicente DA, Amaral MS, et al. Different gene expression profiles in iPSC-derived motor neuron from ALS8 patients with variable clinical courses suggest mitigating pathways for neurodegeneration. *Hum Mol Genet*. 2020; 29(9):1465-75. <https://doi.org/10.1093/hmg/ddaa069>
18. Kosac V, Freitas MRG, Prado FM, Nascimento OJM, Bittar C. Familial adult spinal muscular atrophy associated with the VAPB gene: report of 42 cases in Brazil. *Arq Neuropsiquiatr*. 2013;71(10): 788-90. <https://doi.org/10.1590/0004-282x20130123>
19. Alcantara C, Cruzeiro MM, França Jr MC, Camargos ST, Cruz de Souza L. Amyotrophic lateral sclerosis type 8 is not a pure motor disease: evidence from a neuropsychological and behavioural study. *J Neurol*. 2019; 266(8): 1980-7. <https://doi.org/10.1007/s00415-019-09369-y>