

## Tree-in-bud Appearance in the Brain: Fungal Granuloma on Contrast Magnetic Resonance Imaging

### Abstract

We describe a case of dural-based homogeneously enhancing fungal granuloma in a 29-year-old male who presented with 3 months history of headache. The peculiarity of the case was that there were streaky areas of enhancement around the lesion in the brain parenchyma which resembled tree-in-bud like appearance. The patient underwent surgery and histopathological analysis revealed numerous *Aspergillus* hyphae. To the best of our knowledge, this is the first case report of a fungal granuloma with atypical parenchymal enhancement pattern.

**Keywords:** *Fungal granuloma, magnetic resonance imaging, tree-in-bud*

### Introduction

Intracranial fungal granulomas are almost always a clinical surprise because their presentation is subtle, often without any typical diagnostic characteristics, and thus, they are frequently mistaken for tuberculomas, pyogenic abscess, or brain tumor. Difficulty in preoperative diagnosis is further aggravated in immunocompetent patients because of its relative rarity in patients with normal immunity.<sup>[1]</sup> *Aspergillus fumigatus* is the most common human pathogen in the genus *Aspergillus*, but *Aspergillus flavus*, *Aspergillus Niger*, and *Aspergillus oryzae* are also commonly seen. The primary mode of entry for aspergillosis organisms is the respiratory tract. Infection can reach the brain directly from the nasal sinuses through vascular channels or is blood borne from the lungs and gastrointestinal tract. The pathology depends on the route of spread, host immunity, and type of fungus, hyphae, or yeast.

### Case Report

A 29-year-old male immunocompetent patient presented with a history of headache for 3 months. There was no history of fever, neck pain. On clinical examination, no neuromotor deficits present. He was referred for magnetic resonance imaging (MRI) brain. MRI revealed a dural-based lesion in the left temporal region, which

was isointense on T1-weighted images [Figure 1a], hypointense on T2-weighted images [Figure 1b]. There was also similar signal intensity lesion noted in the nasal cavity involving the posterior septum [Figure 1c]. There was no restricted diffusion [Figure 1g]. Postcontrast study [Figure 1d-f] showed homogenous enhancement of the dural-based lesion and the lesion in the nasal cavity. Surrounding the lesion, tree-in-bud type of parenchymal enhancement (curved arrows) is noted. Due to this type of atypical parenchymal enhancement adjacent to a dural-based lesion and with a similar lesion in the nasal cavity, a radiological diagnosis of fungal granuloma was made. The patient underwent surgery and histopathological examination [Figure 2] confirmed our diagnosis. Patient's and institutional consent were taken for the purpose of research.

### Discussion

Brain is significantly resistant to fungal infections owing to the abundant blood supply and also due to the relatively impermeable blood-brain barrier. However, under special conditions and immune system abnormalities, fungal pathogens breach these barriers.<sup>[2]</sup> Invasive disease is most commonly present in patients who are significantly immunocompromised as in patients with prolonged steroids, hematological malignancies or advanced AIDS, and hematopoietic stem cell

**Sunitha P. Kumaran,  
Zarina Abdul Aziz,  
Sanjaya Viswamitra,  
Sai Kiran  
Narayanam<sup>1</sup>,  
Nandita Ghosal<sup>2</sup>**

Departments of Radiology,  
<sup>1</sup>Neurosurgery and <sup>2</sup>Pathology,  
Sri Sathya Sai Institute of  
Higher Medical Sciences,  
Bengaluru, Karnataka, India

#### Address for correspondence:

Dr. Sunitha P. Kumaran,  
Sri Sathya Sai Institute of  
Higher Medical Sciences,  
EPIP Area, Whitefield,  
Bengaluru - 560 066,  
Karnataka, India.  
E-mail: drsunitha27@gmail.com

#### Access this article online

Website: [www.asianjns.org](http://www.asianjns.org)

DOI: 10.4103/ajns.AJNS\_89\_14

#### Quick Response Code:



**How to cite this article:** Kumaran SP, Abdul Aziz Z, Viswamitra S, Narayanam SK, Ghosal N. Tree-in-bud appearance in the brain: Fungal granuloma on contrast magnetic resonance imaging. *Asian J Neurosurg* 2017;12:741-2.

This is an open access article distributed under the terms of the Creative Commons Attribution-NonCommercial-ShareAlike 3.0 License, which allows others to remix, tweak, and build upon the work non-commercially, as long as the author is credited and the new creations are licensed under the identical terms.

For reprints contact: [reprints@medknow.com](mailto:reprints@medknow.com)



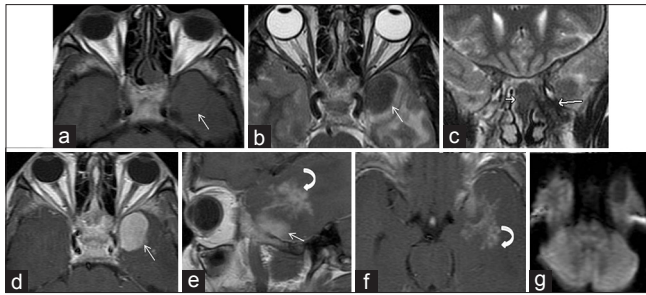

**Figure 1:** (a and b) Magnetic resonance imaging axial T1, T2-weighted images showing dural-based lesion in the left temporal region which is isointense on T1 and hypointense on T2 images. (c) Magnetic resonance imaging coronal T2-weighted image showing involvement of posterior nasal septum (small arrow) with intracranial extension (big arrow). (d-f) Magnetic resonance imaging coronal, sagittal, axial postcontrast images showing homogenous enhancement of the dural lesion (arrow) and tree-in-bud type of parenchymal enhancement (curved arrows) adjacent to the lesion (g) No restricted diffusion noted within the lesion

transplant and solid organ transplant.<sup>[3]</sup> However, *Aspergillus* granulomas are also reported in immunocompetent individuals commonly in countries with temperate climates.

Pathophysiologically, intracranial aspergillosis has a predilection for the corticomedullary

junction due to the vascular anatomy of this interface and to the hematogeneous route of dissemination of pathogen.<sup>[4]</sup> In the brain, infection can be found in the cerebral parenchyma, the meninges, or the vascular system.<sup>[4]</sup> An infectious event in the brain leads to infarction or hemorrhage owing to blood vessel invasion and later leads to cerebritis or abscess formation.<sup>[4]</sup>

The three imaging patterns of cerebral aspergillosis in immunocompromised patients described by Ashdown *et al.*<sup>[5]</sup> are (1) multiple cortical and subcortical areas of decreased computed tomography attenuation or T2 lengthening (with or without hemorrhage), (2) multiple ring-enhancing lesions, and (3) dural enhancement with adjacent enhancing lesions of the paranasal sinuses or calvarial, or dural enhancement of the optic sheath with associated enhancement of the optic nerve and orbital fat. The last pattern represents direct extension of sinonasal disease.

Our case partly fits into the last pattern although no dural enhancement was noted. The atypical tree-in-bud type of



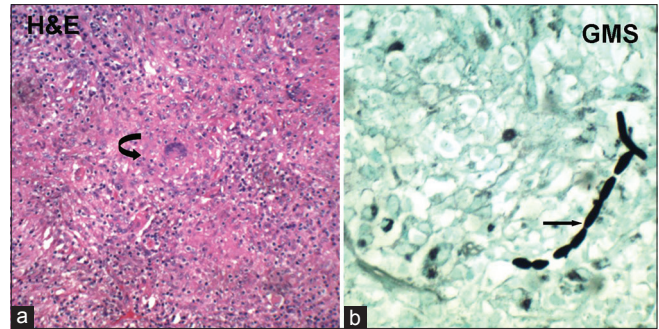

**Figure 2:** Paraffin section showing (a) multiple epithelioid cell granulomas (curved arrow) with many foreign body type giant cells. (b) Gomori's methenamine silver stain showing septate fungal profile with acute angulation (straight arrow) (hematoxylin and eosin [a]  $\times 100$ ; [b] Gomori's methenamine silver stain  $\times 400$ )

enhancement noted in our case around the dural lesion could represent the angioinvasive nature of the lesion into the surrounding parenchyma. The treatment for complete cure is total or near-total surgical excision of the lesion with antifungal therapy. The purpose of this case report is to draw attention to the associated atypical parenchymal enhancement which has not been described till date.

#### Financial support and sponsorship

Nil.

#### Conflicts of interest

There are no conflicts of interest.

#### References

1. Saini J, Gupta AK, Jolapara MB, Chatterjee S, Pendharkar HS, Kesavadas C, *et al.* World Neurosurg 2010;74:661-70.
2. Dotis J, Roilides E. Immunopathogenesis of central nervous system fungal infections. *Neurol India* 2007;55:216-20.
3. Satishchandra P, Mathew T, Gadre G, Nagarathna S, Chandramukhi A, Mahadevan A, *et al.* Cryptococcal meningitis: Clinical, diagnostic and therapeutic overviews. *Neurol India* 2007;55:226-32.
4. Turgut M, Ozsunar Y, Oncü S, Akyüz O, Ertugrul MB, Tekin C, *et al.* Invasive fungal granuloma of the brain caused by *Aspergillus fumigatus*: A case report and review of the literature. *Surg Neurol* 2008;69:169-74.
5. Ashdown BC, Tien RD, Felsberg GJ. Aspergillosis of the brain and paranasal sinuses in immunocompromised patients: CT and MR imaging findings. *AJR Am J Roentgenol* 1994;162:155-9.